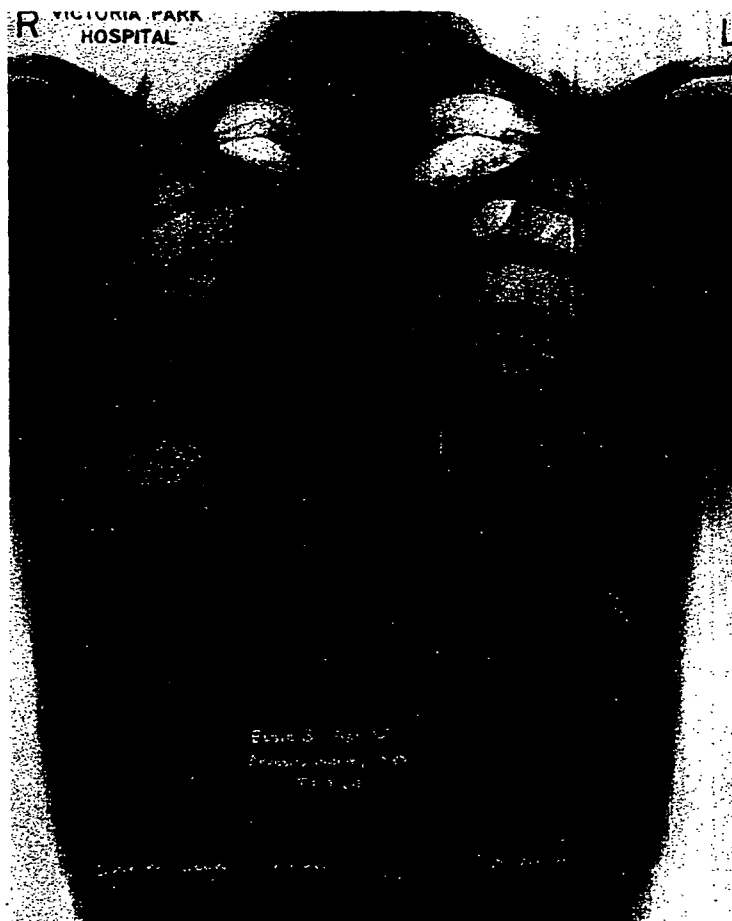




FIGS. 6A and 6B.
Female, aged 35, Spinning Department, 13 years; symptoms for 5 years, showing develop-
ment of a tuberculous lesion. Interval between the radiographs 9 months.