

7/20/73

PATIENT _____ AGE 14 HT. 5'10 1/2" WT. _____
ATTENDING PHYSICIAN Dr. Uljanov CONSULTANT Dr. Ciola
ADMITTING DIAGNOSIS Company physical (Georgia Pacific, Akron, N.Y.)
OPERATIVE PROCEDURE _____
RESPIRATORY HISTORY none
CARDIAC HISTORY none

	<u>PREDICTED NORM</u>	<u>MEASURED</u>	<u>% OF NORM</u>	<u>P IPPB MEASURED</u>	<u>P IPPB % OF NORM</u>
FVC	<u>1575</u>	<u>3900</u>	<u>86%</u>	<u> </u>	<u> </u>
FEV ₁	<u>3675</u>	<u>2700</u>	<u>75%</u>	<u> </u>	<u> </u>
FEV/FVC %	<u> </u>	<u>69%</u>	<u> </u>	<u> </u>	<u> </u>
FEF ₂₀₀₋₁₂₀₀	<u> </u>	<u> </u>	<u> </u>	<u> </u>	<u> </u>
FEF _{25-75%}	<u> </u>	<u> </u>	<u> </u>	<u> </u>	<u> </u>

INTERPRETATION:

Moderately reduced volumes.

Moderately reduced functional volumes and/or flow rates.

Possible early emphysema.



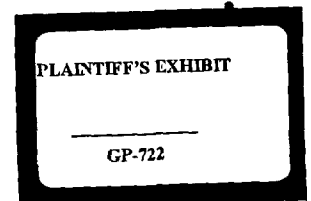

100

SAMPLE <u>A-4</u>	DATE <u>7-23-73</u>	BLANK <u>MSA-G</u>	FLCN RATE <u>2.6 PM</u>	TIME ON <u>9:40 AM</u>	TIME OFF <u>1:40 AM</u>
TOTAL TIME <u>240 Min</u>		TOTAL AIR VOLUME <u>480,000 ML</u>			
EMPLOYEE NAME <u>LOADER</u>					
JCS TITLE <u></u>					
DESCRIPTION OF OPERATION					
DESCRIPTION OF CONTROLS <u>WASPIATOR IN USE</u> <u>3M BRAND #8710</u>					
Certified INITIALS <u>RRg</u>					

COUNT SHEET

DATE <u></u>	SAMPLE <u></u>	FIELD AREA <u></u>	BLANK <u></u>	INITIALS <u></u>	CONCENTRATION <u></u>
TOTAL		FIBERS 5 μ		FIBERS 10 μ	
TOT.		AV.			

Genesee Memorial Hospital Association

DEPARTMENT OF RADIOLOGY

GLIDDEN, HARRINGTON and KLOSTERMYER, M.D. - P.C.

X-Ray No. 166738

Date 7/24/73

Name _____ Age 42 Attending Physician: Dr. Uljanov/Georgia Pa

Address 24 Albert Ct., Depew Room _____ OP _____ Hospital No. _____

Examination Requested Chest

The lung fields are clear. The heart is of normal size and configuration. The leaves of the diaphragm, hilar and mediastinal structures and bony thorax are normal.

CONCLUSION: Normal chest.

SAG/jb
D-7/24/73
T-7/25/73

Amir A. Glidden MD

SGP 0021774

GENESEE MEMORIAL HOSPITAL
PULMONARY FUNCTIONS STUDY REPORT

7/24/73

PATIENT _____ AGE 42 HT. 6' WT. 225
ATTENDING PHYSICIAN Dr. Uljanov CONSULTANT Dr. Ciola
ADMITTING DIAGNOSIS Company physical (Georgia Pacific, Akron, N.Y.)
OPERATIVE PROCEDURE _____
RESPIRATORY HISTORY Father had emphysema
CARDIAC HISTORY none

	<u>PREDICTED</u> <u>NORM</u>	<u>MEASURED</u>	<u>% OF NORM</u>	<u>P IPPB</u> <u>MEASURED</u>	<u>P IPPB</u> <u>% OF NORM</u>
FVC	<u>4840</u>	<u>5400</u>	<u>100%</u>	_____	_____
FEV ₁	<u>3840</u>	<u>4250</u>	<u>100%</u>	_____	_____
FEV/FVC %	_____	<u>82%</u>	_____	_____	_____
FEF ₂₀₀₋₁₂₀₀	_____	_____	_____	_____	_____
FEF _{25-75%}	_____	_____	_____	_____	_____

INTERPRETATION:

Normal volumes

Normal Function Volumes/and flow rates

Normal Pulmonary Functions test.



SGP 0021775

DEPARTMENT OF RADIOLOGY

X-Ray No. 166737

GLIDDEN, HARRINGTON and KLOSTERMYER, M.D. - P.C.

Date 7/24Name _____ Age 20 Attending Physician: Dr. Uljanov/Georgia PacAddress 29 Lewis Rd., Akron Room _____ OP _____ Hospital No. _____Examination Requested Chest

The lung fields are clear. The heart is of normal size and configuration. The leaves of the diaphragm, hilar and mediastinal structures and bony thorax are normal.

CONCLUSION: Normal chest.

SAG/jb
D-7/24/73
T-7/25/73



GENESEE MEMORIAL HOSPITAL
PULMONARY FUNCTIONS STUDY REPORT

7/24/73

PATIENT _____ AGE 20 HT. 5'7" WT. 150

ATTENDING PHYSICIAN Dr. Ulanov CONSULTANT Dr. Ciola

ADMITTING DIAGNOSIS Company physical (Georgia Pacific, Akron N.Y.)

OPERATIVE PROCEDURE _____

RESPIRATORY HISTORY Mother has asthma

CARDIAC HISTORY none

	<u>PREDICTED</u> <u>NORM</u>	<u>MEASURED</u>	<u>% OF NORM</u>	<u>P IPPB</u> <u>MEASURED</u>	<u>P IPPB</u> <u>% OF NORM</u>
FVC	<u>4510</u>	<u>4950</u>	<u>100%</u>	<u> </u>	<u> </u>
FEV ₁	<u>3850</u>	<u>4450</u>	<u>100%</u>	<u> </u>	<u> </u>
FEV/FVC %	<u> </u>	<u>90%</u>	<u> </u>	<u> </u>	<u> </u>
FEF ₂₀₀₋₁₂₀₀	<u> </u>	<u> </u>	<u> </u>	<u> </u>	<u> </u>
FEF _{25-75%}	<u> </u>	<u> </u>	<u> </u>	<u> </u>	<u> </u>

INTERPRETATION:

Normal Pulmonary Functions test (a) Volumes and flow rates.


SGP 0021777

Genesee Memorial Hospital Association

DEPARTMENT OF RADIOLOGY

X-Ray No. 166736

GLIDDEN, HARRINGTON and KLOSTERMYER, M.D. - P.C.

Date 7/24/73

Name _____ Age 35 Attending Physician: Dr. Uljanov/Georgia Pac

Address 4406 S Newstead Rd., Akron Room OP Hospital No. _____

Examination Requested Chest

The lung fields are clear. The heart is of normal size and configuration. The leaves of the diaphragm, hilar and mediastinal structures and bony thorax are normal.

CONCLUSION: Normal chest.

SAG/jb
D-7/24/73
T-7/25/73

Frederic A. Glidden MD

SGP 0021778

GENESEE MEMORIAL HOSPITAL
PULMONARY FUNCTIONS STUDY REPORT

7/24/73

PATIENT _____ AGE 35 HT. 5'11" WT. 170

ATTENDING PHYSICIAN Dr. Ulianov CONSULTANT Dr. Ciola

ADMITTING DIAGNOSIS Company physical (Georgia Pacific, Akron, N.Y.)

OPERATIVE PROCEDURE _____

RESPIRATORY HISTORY None

CARDIAC HISTORY None

	<u>PREDICTED</u> <u>NORM</u>	<u>MEASURED</u>	<u>% OF NORM</u>	<u>P IPPB</u> <u>MEASURED</u>	<u>P IPPB</u> <u>% OF NORM</u>
FVC	<u>1790</u>	<u>3900</u>	<u>82%</u>	<u> </u>	<u> </u>
FEV ₁	<u>3950</u>	<u>2550</u>	<u>65%</u>	<u> </u>	<u> </u>
FEV/FVC %	<u> </u>	<u>66%</u>	<u> </u>	<u> </u>	<u> </u>
FEF ₂₀₀₋₁₂₀₀	<u> </u>	<u> </u>	<u> </u>	<u> </u>	<u> </u>
FEF _{25-75%}	<u> </u>	<u> </u>	<u> </u>	<u> </u>	<u> </u>

INTERPRETATION:

Minimal reduced volume

Moderately reduced functional volumes and/or flow rates

Suspect: Emphsema or poor cooperation for test.

Rec: Repeat test in one month.



SGP 0021779

A-3

SAMPLE

MISA

AST. NO. 10

10 AM

DATE 7-23-73

TIME ON

2 LPM

FLOW RATE

#1

2:00 PM

TIME OFF

240 MIN

TOTAL TIME

480 000 ML

TOTAL AIR VOLUME

READY MIX WORK AREA

EMPLOYEE NAME

JOB TITLE

DESCRIPTION OF OPERATION

DESCRIPTION OF CONTROLS

RESPIRATOR IN USE

3M BRAND #8710

Certified INITIALS RAL

[illegible]

SAMPLE A-7 DATE 7-23-73
 MSA 2 LPM # 2
 ASST. LOAM 5-NA
 TIME ON 10 TIME OFF 2:00 PM
 TOTAL TIME 2:40 MIN
 TOTAL AIR VOLUME 480000 ML
 EMPLOYER PACKER - GREEN
 JOB TITLE _____
 DESCRIPTION OF OPERATION _____
 DESCRIPTION OF CONTROLS _____
RESPIRATOR IN USE #8710
3M BRAND
 Certified INITIALS RR

DATE _____ SAMPLE _____
 FIELD AREA _____ BLANK _____
 INITIALS _____ CONCENTRATION _____
 TOTAL _____ FIBERS >5μ _____ >10μ _____
 TOT. _____ AV. _____

SAMPLE TICKET

COUNT SHEET

A-12
 NAME MURPHY
 UN-00 NMS
 9:45 AM
 DATE 7-23-73
 FLOW RATE 3.1 PM
 1:45 PM
 TIME ON
 TIME OFF

TOTAL TIME 2:10 min
 TOTAL AIR VOLUME 480,000 ML

EMPLOYEE'S NAME
PAUL STACKER
 JOB TITLE

DESCRIPTION OF OPERATION

DESCRIPTION OF CONTROLS
RESPIRATOR IN USE
3M Bend #870

COPIED INITIALS RR

DATE	SAMPLE
FIELD AREA	BLANK
INITIALS	CONCENTRATION
TOTAL	FIBERS
	> 5μ
	> 10μ
TOT.	AV.

A-1 7-23-73
 SAMPLE DATE
NMS 2 LPM
 INST. FLOW RATE
9:30 AM 1:50 PM
 TIME ON TIME OFF
240 Min
 TOTAL TIME
480 000 ml
 TOTAL AIR VOLUME
 EMPLOYEE NAME
PAIL - FILLER
 JOB TITLE
 DESCRIPTION OF OPERATION
 DESCRIPTION OF CONTROLS IN USE:
RESPIRATOR IN USE
3M BRAND #8710
 Certified INITIALS PBL

DATE _____ SAMPLE _____
 FIELD AREA _____ BLANK _____
 INITIALS _____ CONCENTRATION _____
 TOTAL _____ FIBERS _____
 > 5μ _____ > 10μ _____
 TOT. _____ AV. _____

[illegible]

Genesee Memorial Hospital Association

DEPARTMENT OF RADIOLOGY

X-Ray No. 166558

GLIDDEN, HARRINGTON and KLOSTERMYER, M.D. - P.C.

Date 7/17/73

Name _____ Age 11 Attending Physician: Dr. Ulanov/Georgia Pac.

Address 1266 1/2 Hunts Corners Rd. Akron N.Y. Room OP Hospital No. _____

Examination Requested Chest

The lung fields are clear. The heart is of normal size and configuration. The leaves of the diaphragm, hilar and mediastinal structures and bony thorax are normal.

CONCLUSION: Normal chest.

SAG/jb
D-T-7/17/73

SGP 0021785

GENESEE MEMORIAL HOSPITAL
PULMONARY FUNCTIONS STUDY REPORT

7/17/73

PATIENT _____ AGE 41 HT. 5'10" WT. _____

ATTENDING PHYSICIAN Dr. Uljanov CONSULTANT Dr. Ciola

ADMITTING DIAGNOSIS Company physical (Georgia Pacific, Akron, N.Y.)

OPERATIVE PROCEDURE _____

RESPIRATORY HISTORY none

CARDIAC HISTORY none

	<u>PREDICTED</u> <u>NORM</u>	<u>MEASURED</u>	<u>% OF NORM</u>	<u>P IPPB</u> <u>MEASURED</u>	<u>P IPPB</u> <u>% OF NORM</u>
FVC	<u>3410</u>	<u>4000</u>	<u>100%</u>	_____	_____
FEV ₁	<u>2810</u>	<u>3450</u>	<u>100%</u>	_____	_____
FEV/FVC %	_____	<u>86%</u>	_____	_____	_____
FEF ₂₀₀₋₁₂₀₀	_____	_____	_____	_____	_____
FEF _{25-75%}	_____	_____	_____	_____	_____

INTERPRETATION:

Normal function test.

Normal volumes and normal functional volumes and/or flow rates.



SG/ab

SGP 0021786

Genesee Memorial Hospital Association

DEPARTMENT OF RADIOLOGY

X-Ray No. 166443

GLIDDEN, HARRINGTON and KLOSTERMYER, M.D. - P.C.

Date 7/12/73

Name _____ Age 49 Attending Physician: Dr. Uljanov/ Georgia Pac.

Address 13811/ Martin Rd. Akron, N.Y. Room OP Hospital No. _____

Examination Requested Chest

The lung fields are clear. The heart is of normal size and configuration. The leaves of the diaphragm, hilar and mediastinal structures, and bony thorax are normal.

CONCLUSION: Normal chest.

DRH/EB
D-T-7/12/73

SGP 0021787

GENESEE MEMORIAL HOSPITAL
PULMONARY FUNCTIONS STUDY REPORT

7/12/73

PATIENT _____ AGE 49 HT. 5'11" WT. _____

ATTENDING PHYSICIAN Dr. Uljanov CONSULTANT Dr. Ciola

ADMITTING DIAGNOSIS Physical exam (Georgia Pacific, Akron, N.Y.)

OPERATIVE PROCEDURE _____

RESPIRATORY HISTORY 1 pk cig every 2 days

CARDIAC HISTORY _____

	<u>PREDICTED</u> <u>NORM</u>	<u>MEASURED</u>	<u>% OF NORM</u>	<u>P IPPB</u> <u>MEASURED</u>	<u>P IPPB</u> <u>% OF NORM</u>
FVC	<u>3520</u>	<u>3250</u>	<u>84%</u>	_____	_____
FEV ₁	<u>2800</u>	<u>2100</u>	<u>75%</u>	_____	_____
FEV/FVC %	_____	<u>65%</u>	_____	_____	_____
FEF ₂₀₀₋₁₂₀₀	_____	_____	_____	_____	_____
FEF _{25-75%}	_____	_____	_____	_____	_____

INTERPRETATION:

Minimal changes in the function studies.

Most likely due to early Emphysema.

LC/bb



L. CIOLA, M.D.

SGP 0021788

Certified true and correct

125

SECRET

SGP 0021886

<u>DATE</u>	<u>7/20/73</u>	<u>SAMPLE</u>	<u>3</u>
<u>FIELD AREA</u>	<u>.008464</u>	<u>BLANK</u>	<u>0</u>
<u>INITIALS</u>	<u>W.K.</u>	<u>CONCENTRATION</u>	<u>< .1 F/m</u>
			<u>1.092 F/m</u>

TOTAL

FIBERS > 5 μ

> 10 μ

TOT. 3

AV. .03 F/m

Field

Certified ^{various} C.B. Bell

13345 COUNT SHEET

A-3
 SAMPLE
 MSA
 INST. NO. 1005 AM
 DATE 7-23-73
 FLOW RATE 2 LPM #1
 BLANK 500 PPM
 TIME ON 240 MIN
 TOTAL TIME 240 MIN
 TOTAL AIR VOLUME 480 000 ML
 EMPLOYEES NAME R. R. MIX WORK AREA
 JOB TITLE
 DESCRIPTION OF OPERATION
 DESCRIPTION OF CONTROLS
 RESPIRATOR IN USE
 3M BRAND #8710
 Certified INITIALS RBR

8/20/73
 DATE
 008 464 mm²
 FIELD AREA
 W.K.
 INITIALS
 4
 SAMPLE
 0
 BLANK
 <1 F/ml
 CONCENTRATION
 1.016 F/ml
 TOTAL
 FIBERS > 5 μ
 FIBERS > 10 μ
 TOT. 4
 AV. 108 F/ML

1901 2755

COPIES SHEET

1901
1905

LEAFS 11.00

Edited
by Mrs. F. B. L.

1901 375-5

1315 SHEET 1100

SGP 0021891

[illegible]

A-8
 SAMPLE _____
 N5A - #6
 LAST. _____
 9:40 AM
 TIME ON _____

7-23-73
 DATE _____
 2. LPM
 FLOW RATE _____
 BLANK
 120 P.M.
 TIME OFF _____

240 Min
 TOTAL TIME _____
 480 000 ML
 TOTAL AIR VOLUME _____

EMPLOYEES NAME _____
 PACKER - STACKER
 JCS TITLE _____

DECLARATION OF OPPOSITION

DESCRIPTION OF CONTROLS

RESERVED IN USE
3M BOARD #8710

Centred initials PSL

1901 2005

13315 11.00

8/16/73
DATE
008464
FIELD AREA
W.K.
INITIALS

45
FIBERS

20A

TOTAL

0
TOT:

 $\geq$

SGP 0021893

SAMPLE A-11 DATE 7-23-73
 ANALYST AMM FLOW RATE 2 LPM BLANK 0.3 PPM
 TIME ON 10:05 TIME OFF 2
 TOTAL TIME 240 Min
 TOTAL AIR VOLUME 480,000 ML
 EMPLOYEE NAME M. K. MAN
 JOB TITLE _____
 DESCRIPTION OF OPERATION _____
 DESCRIPTION OF CONTROLS
RESPIRATOR IN USE
3M BRAND #8710
 Certified INITIALS RBV

DATE 8/20/73 SAMPLE 1
 FIELD AREA 008464 mm² BLANK 0
 INITIALS WK CONCENTRATION 1004 PPM
 TOTAL _____ FIBERS > 5 μ _____
 > 10 μ _____
 TOT. 1 AV. 02 PPM

TIME OFF

480000 ml /
TOTAL AIR VOLUME

PAIL STACKER
JOB TITLE

NOTES ON OBSERVATION

RESPIRATOR IN USE
34 BAND #870

Accepted and R.B.J.

CCP.CEN.TI.SI.5K

201A

av. 17

133

Genesee Memorial Hospital Association

DEPARTMENT OF RADIOLOGY

X-Ray No. 166622

GLIDDEN, HARRINGTON and KLOSTERMYER, M.D. - P.C.

Date 7/19/73 /

Name _____ Age 37 Attending Physician: Dr. Uljanov/Georgia Pac

Address RFD #2, Middleport Room OP Hospital No. _____

Examination Requested Chest

The lung fields are clear. The heart is of normal size and configuration. The leaves of the diaphragm, hilar and mediastinal structures and bony thorax are normal.

CONCLUSION: Normal chest.

DH/jb
D-7/19/73
T-7/20/73

David R. Harrington, M.D.

SGP 0021761

GENESEE MEMORIAL HOSPITAL
PULMONARY FUNCTIONS STUDY REPORT

7/19/73

PATIENT _____ AGE 37 HT. 5'8" WT. _____

ATTENDING PHYSICIAN Dr. Uljanov CONSULTANT Dr. Ciola

ADMITTING DIAGNOSIS Company physical (Georgia Pacific, Akron, N.Y.)

OPERATIVE PROCEDURE _____

RESPIRATORY HISTORY Emphysema?

CARDIAC HISTORY _____

	<u>PREDICTED</u> <u>NORM</u>	<u>MEASURED</u>	<u>% OF NORM</u>	<u>P IPPB</u> <u>MEASURED</u>	<u>P IPPB</u> <u>% OF NORM</u>
FVC	<u>4320</u>	<u>3800</u>	<u>90%</u>	_____	_____
FEV ₁	<u>3600</u>	<u>3100</u>	<u>86%</u>	_____	_____
FEV/FVC %	_____	<u>82%</u>	_____	_____	_____
FEF ₂₀₀₋₁₂₀₀	_____	_____	_____	_____	_____
FEF _{25-75%}	_____	_____	_____	_____	_____

INTERPRETATION:

Minimal reduced volume.

Minimal reduced functional volumes and/or flow rates.

Suspect early emphysematous type chest condition.

J. H. C.

10

7-23-73
DATE

245

2689

251.

FUGITIVE STATE

5-575

10:05 AM
FIVE CR

TIME OFF 2:23 PM

240 Min

TOXIC TIME

480,000 HZ
TOTAL AIR VOLUME

EXP-DICES NAME

PACKING - STRACKEN
JC3 TITLE

DESCRIPTION OF OPERATION

DESCRIPTION OF CONTROLS

Reservoir in 450
3M Brand 48710

Certified WILLIAMS 282

DATE 10/6/61

DATE

Index

FIELD AREA

Black

INITIALS

CONCLUSION

TOTAL

PIERS
- 54

101

TOT.

ΔV.

COUNT SHEET

Genesee Memorial Hospital Association

DEPARTMENT OF RADIOLOGY

X-Ray No. 166559

GLIDDEN, HARRINGTON and KLOSTERMYER, M.D. - P.C.

Date 7/17/73

Name _____ Age 51 Attending Physician: Dr. Uljanov/Georgia Pac

Address 13418 Steiner Rd., Akron Room OP Hospital No. _____

Examination Requested Chest

The lung fields are clear. The heart is of normal size and configuration. The leaves of the diaphragm, hilar and mediastinal structures and bony thorax are normal.

CONCLUSION: Normal chest.

SAG/jb
D-7/17/73
T-7/18/73

Lawyer A. Glidden MD

SGP 0021764

GENESEE MEMORIAL HOSPITAL
PULMONARY FUNCTIONS STUDY REPORT

7/19/73

PATIENT _____ AGE 51 HT. 5'2" WT. _____
ATTENDING PHYSICIAN Dr. Ulijanov CONSULTANT Dr. Ciola
ADMITTING DIAGNOSIS Company physical (Georgia Pacific, Akron, N.Y.)
OPERATIVE PROCEDURE _____
RESPIRATORY HISTORY Chronic cough, shortness of breath
CARDIAC HISTORY Heart attack 1971

	<u>PREDICTED NORM</u>	<u>MEASURED</u>	<u>% OF NORM</u>	<u>P IPPB MEASURED</u>	<u>P IPPB % OF NORM</u>
FVC	<u>3220</u>	<u>4200</u>	<u>100%</u>	_____	_____
FEV ₁	<u>2565</u>	<u>2800</u>	<u>100%</u>	_____	_____
FEV/FVC %	_____	<u>67%</u>	_____	_____	_____
FEF ₂₀₀₋₁₂₀₀	_____	_____	_____	_____	_____
FEF _{25-75%}	_____	_____	_____	_____	_____

INTERPRETATION:

N ormal volumes with slight evidence of restrictive lung condition.



Genesee Memorial Hospital Association

DEPARTMENT OF RADIOLOGY

X-Ray No. 166643

GLIDDEN, HARRINGTON and KLOSTERMYER, M.D. - P.C.

Date 7/20/73

Name _____ Age 28 Attending Physician: Dr. Uljanov/Georgia

Address 619 20th St., Niagara Falls Room OP Hospital No. _____

Examination Requested Chest

The lung fields are clear. The heart is of normal size and configuration. The leaves of the diaphragm, hilar and mediastinal structures and bony thorax are normal.

CONCLUSION: Normal chest.

DH/jb
D-T-7/20/73

David R. H. Klostermyer

SGP 0021766

GENESEE MEMORIAL HOSPITAL
PULMONARY FUNCTIONS STUDY REPORT

7/20/73

PATIENT _____ AGE 28 HT. 5'8" WT. _____

ATTENDING PHYSICIAN Dr. Uljanov CONSULTANT Dr. Ciola

ADMITTING DIAGNOSIS Company physical (Georgia Pacific, Akron, N.Y.)

OPERATIVE PROCEDURE _____

RESPIRATORY HISTORY 1 pk cig a day

CARDIAC HISTORY none

	PREDICTED NORM	MEASURED	% OF NORM	P IPPB MEASURED	P IPPB % OF NORM
FVC	4760	3600	76%	_____	_____
FEV ₁	4025	3200	80%	_____	_____
FEV/FVC %	_____	88%	_____	_____	_____
FEF ₂₀₀₋₁₂₀₀	_____	_____	_____	_____	_____
FEF _{25-75%}	_____	_____	_____	_____	_____

INTERPRETATION:

Moderate reduction in volumes

Moderate reduction in functional volumes and/or flow rates.

Suggest; Repeat with Bronkosol I.P.P.B.

May be restrictive disease of air passages.



Genesee Memorial Hospital Association

DEPARTMENT OF RADIOLOGY

X-Ray No. 166644

GLIDDEN, HARRINGTON and KLOSTERMYER, M.D. - P.C.

Date 7/20/73

Name _____ Age 45 Attending Physician: Dr. Uljanov/Georgia Pac

Address 7492 Sandhill Rd., Basom Room _____ OP _____ Hospital No. _____

Examination Requested Chest

The lung fields are clear. The heart is of normal size and configuration. The leaves of the diaphragm, hilar and mediastinal structures and bony thorax are normal.

CONCLUSION: Normal chest.

DH/jb
D-T-7/20/73

David R. Harrington, M.D.
David R. Harrington, M.D.

SGP 0021768

GENESEE MEMORIAL HOSPITAL
PULMONARY FUNCTIONS STUDY REPORT

7/20/73

PATIENT 1 AGE 45 HT. 5'7" WT.

ATTENDING PHYSICIAN Dr. Uljanov CONSULTANT Dr. Ciola

ADMITTING DIAGNOSIS Company physical (Georgia Pacific, Akron, N.Y.)

OPERATIVE PROCEDURE

RESPIRATORY HISTORY none

CARDIAC HISTORY none

	<u>PREDICTED</u> <u>NORM</u>	<u>MEASURED</u>	<u>% OF NORM</u>	<u>P IPPB</u> <u>MEASURED</u>	<u>P IPPB</u> <u>% OF NORM</u>
FVC	<u>4575</u>	<u>3700</u>	<u>76%</u>	<u></u>	<u></u>
FEV ₁	<u>3675</u>	<u>3100</u>	<u>82%</u>	<u></u>	<u></u>
FEV/FVC %	<u></u>	<u>86%</u>	<u></u>	<u></u>	<u></u>
FEF ₂₀₀₋₁₂₀₀	<u></u>	<u></u>	<u></u>	<u></u>	<u></u>
FEF _{25-75%}	<u></u>	<u></u>	<u></u>	<u></u>	<u></u>

INTERPRETATION:

Moderate reduction in volumes

Moderate reduction in functional volumes and/or flow rates

Suggest early emphysema.



SGP 0021769

7-23-73
DATE

2.4 PM

F-City 1115

5-5-5

TAX: OFF

240 mm

TO: Mr. J. Edgar Hoover

480 000 mL

...

300-5647 4-22-83

INDEX - 1

33 Title

DESCRIPTION OF OPERATION

DESTRUCTION OF COPIES

Research in Use

34 Beards 5710

Certified INITIALS **EBJ**

10651 37453

DATE

عَنْ مُحَمَّدِ بْنِ عَبْدِ اللَّهِ بْنِ عَمْرٍو

ヤマト

ELKIN

INITIALS

CONCLUSION

TOTAL

13

1012

[illegible][illegible][illegible]

TOT.

2V.

13315 COURT LANE

Genesee Memorial Hospital Association

DEPARTMENT OF RADIOLOGY

X-Ray No. 166645

GLIDDEN, HARRINGTON and KLOSTERMYER, M.D. - P.C.

Date 7/20/73
Attending Physician: Dr. Uljanov/Georgia Pac

Name _____ Age 44

Address RFD Basom Room OP Hospital No. _____

Examination Requested Chest

The lung fields are clear. The heart is of normal size and configuration. The leaves of the diaphragm, hilar and mediastinal structures and bony thorax are normal.

CONCLUSION: Normal chest.

DH/jb
D-T-7/20/73

David R. Harrington

SGP 0021771

[illegible]

13315 11000

1901 2055

[illegible]

A-3		7-23-73	
SAMPLE		DATE	
MSA		#1	
FLOW RATE		2 LPM	
TIME ON		TIME OFF	
1:40 AM		2:00 PM	
TOTAL TIME		240 MIN	
TOTAL AIR VOLUME		480 000 mL	
EMPLOYEE NAME		READY MIX WORK AREA	
JOB TITLE			
DESCRIPTION OF OPERATION			
DESCRIPTION OF CONTROLS		Respirator in Use 3M Brand #8710	
Certified		INITIALS RBL	

8/20/73		4	
DATE		SAMPLE	
008 464 mm ²		0	
FIELD AREA		BLANK	
W.K.		<1 F/ml	
INITIALS		CONCENTRATION	
		1.016 F/ml	
TOTAL		>10μ	
FIBERS >5μ			
TOT. 4			
AV. 108 F/Field			

SAMPLE A-4 DATE 7-23-73
 INST. MSA-G FLOW RATE 2.6 PM BLANK _____
 TIME ON 9:40 AM TIME OFF 1:40 AM
 TOTAL TIME 240 Min
 TOTAL AIR VOLUME 480,000 ML
 EMPLOYEE NAME _____
 JOB TITLE LOADER
 DESCRIPTION OF OPERATION _____
 DESCRIPTION OF CONTROLS
OSCILLATOR IN USE
3M BRAND #8710
 Certified INITIALS R.A.S.

SAMPLE TICKET

DATE 7/20/73 SAMPLE 0
 FIELD AREA 0074601 BLANK _____
 INITIALS W.K. CONCENTRATION <1
 TOTAL _____ FIBERS >5μ _____ >10μ _____
 TOT. 0 AV. _____

COUNT SHEET

SAMPLE A-5 DATE 7-23-73
 ASST. NSA FLOW RATE 2 LPM BLANK
 TIME ON 10:05 AM TIME OFF 2:00 PM
 TOTAL TIME 240 min
 TOTAL 480,000 ml
 EMPLOYEES NAME Mixer - Herper
 JOB TITLE
 DESCRIPTION OF OPERATION
 DESCRIPTION OF CONTROLS
Respirator in Use
3M Brand #871C
 Certified INITIALS REB

SAMPLE TICKET

DATE 7/16/73 SAMPLE A-5
 FIELD AREA 008464 mm² BLANK 0
 INITIALS W.R. CONCENTRATION 1012 F/ml
 TOTAL
 FIBERS > 5μ
 > 10μ
 TOT. 4
 AV. 08

COUNT SHEET

1901 375-9

1335

A-C 1-23-73
 SAMPLE DATE
MSA-C 2 LPM
 INST. FLOW RATE
9:20 AM 1:20 PM
 TIME ON TIME OFF
240 Min
 TOTAL TIME
480,000 ml
 TOTAL AIR VOLUME

EMPLOYEE NAME
MYERZ HAN
 JOB TITLE

DESCRIPTION OF OPERATION

DESCRIPTION OF CONTROLS
 VENTILATION CONTROLS IN USE
 RESPIRATOR IN USE;
 3M BRAND #8710

Edited INITIALS FRV

<u>DATE</u>	<u>SAMPLE</u>
<u>FIELD AREA</u>	<u>BLANK</u>
<u>INITIALS</u>	<u>CONCENTRATION</u>

TOTAL

FIBERS > 5 μ

> 10 μ

TOT.

AV.

Certified correct T.B.S.

Certified Initials ~~P.B.L.~~

1335
1100
1335

[illegible]

