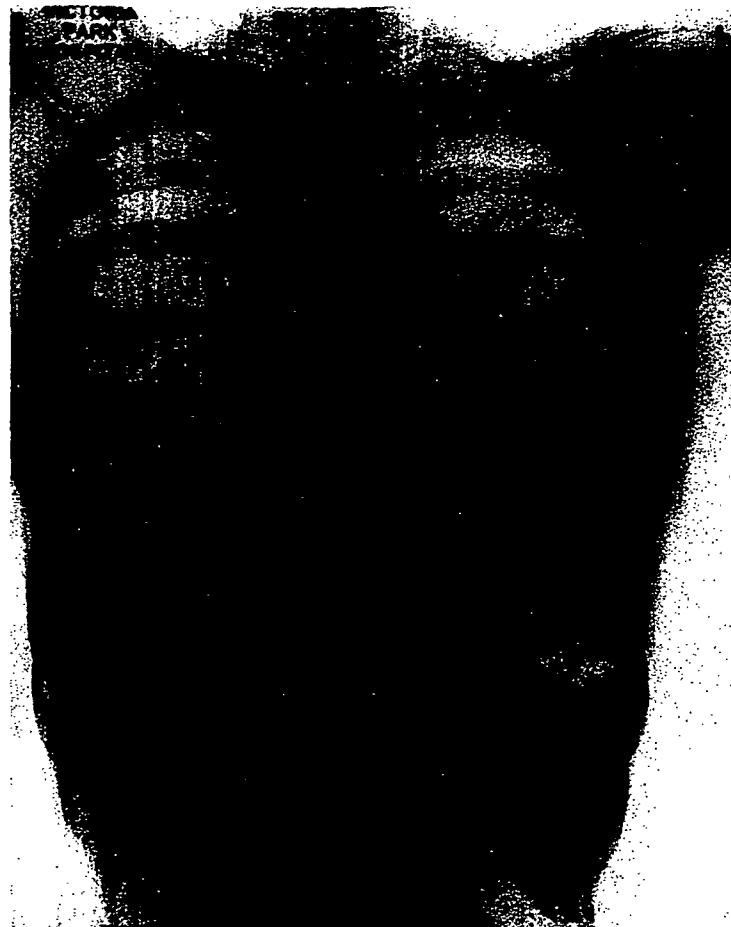
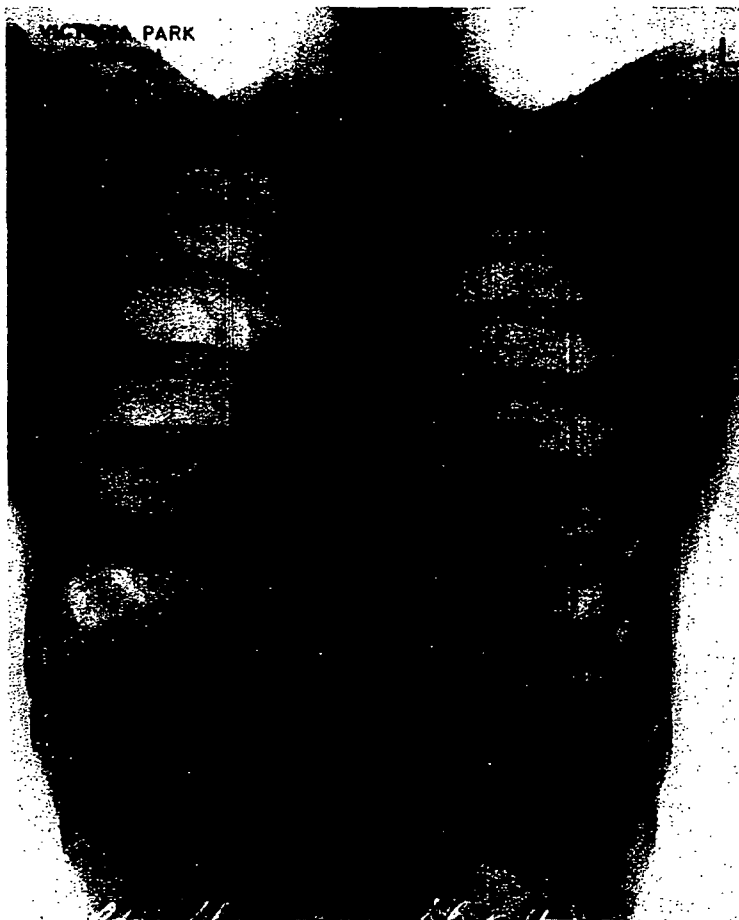




FIGS. 3A and 3B.
Female, aged 35, Carding Department, 13 years, showing progress of Fibrosis at
an interval of 4 years.