

FILE NAME: Oil Industry and American Petroleum Institute (API)

DATE: 1965 July

DOC#: API118

DOCUMENT DESCRIPTION: The Medical Bulletin - Table of Contents & One Page

TABLE OF CONTENTS

Foreword	95
The Physician's Role in an Integrated Occupational Health Program <i>J. J. Thorpe, M.D.</i>	96
The Industrial Hygiene Engineer's Role in an Integrated Occupational Health Program	107 ✓
<i>N. V. Hendricks, Ch.E.</i>	
The Evaluation of the Effectiveness of an Occupational Health Program and of the Health of the Employee Population	112
<i>R. F. Schneider, M.D.</i>	
Summary of Sickness Absenteeism Data from European Affiliates	118
<i>J. J. Thorpe, M.D.</i>	
Special Problems in the Area of Sickness Absenteeism — The Employee with Permanent Partial Disability	131
<i>H. Herrmann, M.D.</i>	
Unusual Clinical Problems:	
I. Vanadium Poisoning at the Kalundborg Refinery	140
<i>I. F. Bache, M.D.</i>	
II. Water and Electrolyte Problems in Obesity	145
<i>M. Iversen, M.D.</i>	
III. Occupational Arthrosis — Case Presentation	147
<i>L. Noro, M.D.</i>	
IV. Parkinsonism — Treated by Cryothalamectomy	149
<i>R. F. Schneider, M.D.</i>	
V. Berylliosis — Case Presentation and Differential Diagnosis	153 ✓
<i>P. G. Swann, M.D.</i>	
Review of Medical Statistics, 1964	162 ✓
Abstracts	190
Newsnotes	195

While looking into the question of pulmonary fibrosis, it occurred to me you might like to see, very briefly, a few x-rays of some other rather interesting types of fibrosis from a differential diagnosis point of view. These were obtained from Dr. Kerley.

The first one is a case of asbestosis showing severe pulmonary fibrosis with calcified pleural plaques. (Figure 5)

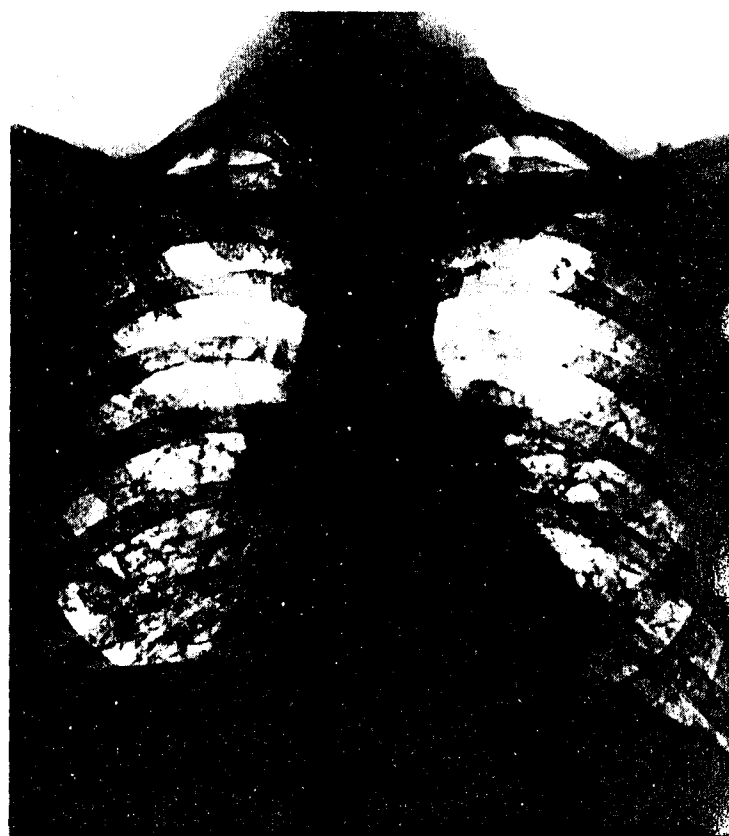

FIGURE 5

