

FILE NAME: Dental Asbestos (DEN)

DATE: 0000

DOC#: DEN105

DOCUMENT DESCRIPTION: PPT - Dental Tape Finger Touch Test - MVA 2008
& 1977 Asbestos-A Subtle Carcinogen in the Dental Lab

Dental Tape Liner

Finger Touch Transfer

Millette, J.R., MVA 2008

Cutright, D.E., Huget, E.F., Brady, J.M. "Asbestos: A Subtle Carcinogen in the Dental Laboratory, SEM and Microprobe Study" NTIS document ADA045027. September, 1977

Comparison of SEM images of chrysotile asbestos removed with a finger from dental tape sample: Army Dr. Cutright Left (1977) – MVA Right (2008)



Comparison of SEM images of chrysotile asbestos
removed with a finger from dental tape sample:
Army Dr. Cutright Left (1977) – MVA Right (2008)



Comparison of SEM images of chrysotile asbestos removed with a finger from dental tape sample:

Army Dr. Cutright Left (1977) – MVA Right (2008)



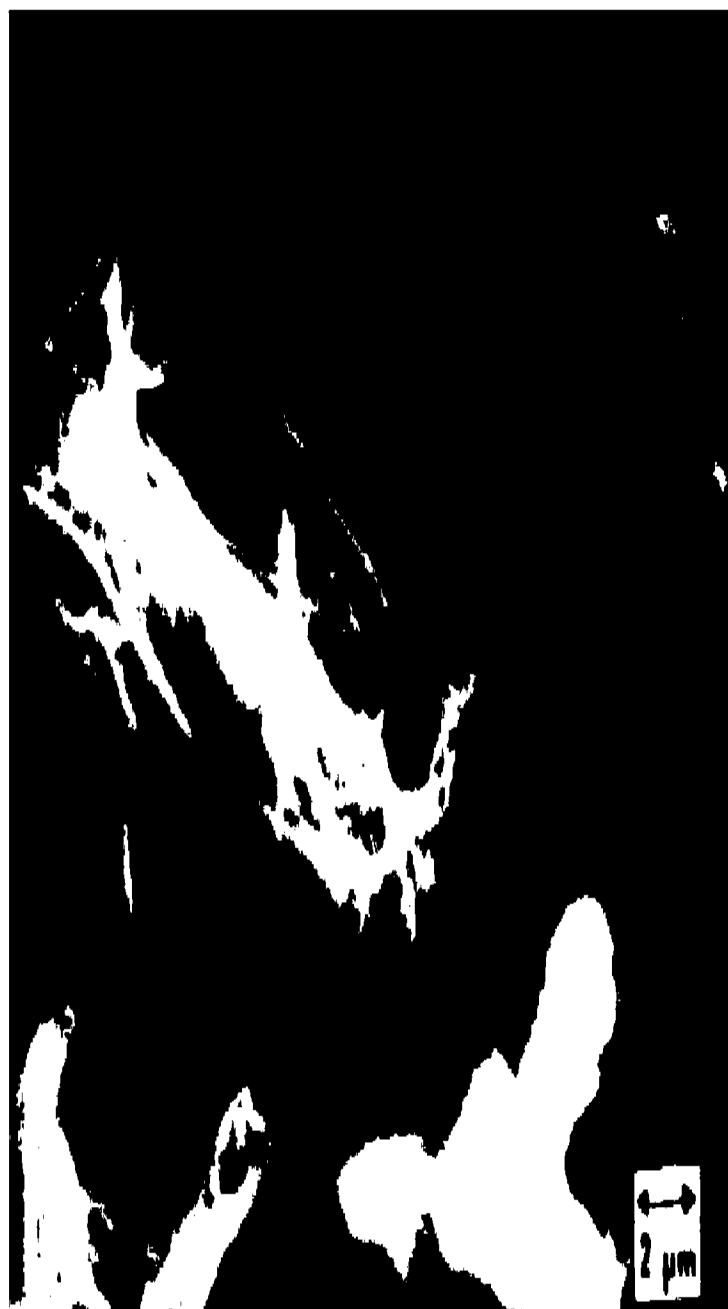

MVA SEM image of chrysotile asbestos removed
with a finger from dental tape sample
(flakes of skin cells also visible)

