Conf'd

Name

Plant: Millington, N.J.

No. 25519

Reading Date 2/29/72

Interpretation of Single roentgenogram of chest

taken on 2/4/72

See previous reports indicating the development of shadows since 1953 which would be consistent with a diagnosis of asbestosis and thickened pleura. The current film shows less evidence of pleura fluid on the right. This reduces the likelihood of a mesothelioma, a point raised with regard to the '70 film.

GEORGE W. WRIGHT, M. D.
Saint Luke's Hospital
11311 Shaker Boulevard
Cleveland, Ohio 44104

Name

Plant: Millington, N.J.

No. 25519

Reading Date 8-20-70

Interpretation of single roentgenogram of chest

taken on 7-31-70

Comparison of a series beginning in 1953 shows that he began with a normal film and by 1968 had developed bilateral pleura involvement with a question of intralung disease as well. In the interval since 1968, he has developed what appears to be a collection of fluid in the right pleura space. Further study of this is required since the possibility of tuberculosis or mesothelioma involving the pleura must be considered.

GEORGE W. WRIGHT, M. D.
Saint Luke's Hospital
11311 Shaker Boulevard
Cleveland, Ohio 44104

kk 12754

Name

Plant: Millington, New Jersey

No. 25519

Reading Date 8-12-68

Interpretation of single roentgenogram of chest

taken on 7-19-68

Nomparison to previous films shows more evidence of bilateral pleura changes with a strong suggestion of a pleura plaque on the right. Some of these changes have progressed since 1966 and would be consistent with the known effects of asbestos inhalation.

GEORGE W. WRIGHT, M. D.
Saint Luke's Hospital
11311 Shaker Boulevard
Cleveland, Ohio 44104

KK-12795

Name

Plant: Millington, N.J.

No. 25519

Reading Date 10-12-66

Interpretation of single roentgenogram of chest

taken on 9-20-66

Compared to 1964, there is no change. Since 1953 the bronchovascular markings have become more prominent and the right costophrenic angle is obliterated. Provided he has had considerable exposure to asbestos fibre, he might be classed as an asbestosis suspect for further observation.

GEORGE W. WRIGHT, M. D.
Saint Luke's Hospital
11311 Shaker Boulevard
Cleveland, Ohio 44104

KK[illegible]756

Name [redacted] Plant: Millington, N.J.

No. 25519 Reading Date ~~1~~ 3/2/64

Interpretation of single roentgenogram of chest

taken on 2/7/64

No change when compared to the film of 1962. See previous reports.

GEORGE W. WRIGHT, M. D.
Saint Luke's Hospital
11311 Shaker Boulevard
Cleveland 4, Ohio

KK 2797

Name | Plant : Millington, N. J.

No. 86-62 Reading Date : 6/5/62

Interpretation of single roentgenogram of chest

taken on 5/23/62 compared with taken on

No significant abnormality seen.

A few calcific flecks are noted in the root of the right lung.

GEORGE W. WRIGHT, M. D.
Saint Luke's Hospital
11311 Shaker Boulevard
Cleveland 4, Ohio

KK-2798

NGC

Name [redacted]

Plant: Millington, New Jersey

No. 41-60

Reading Date: 4/11/60

Interpretation of single roentgenogram of chest

taken on 3/24/60 compared with taken on

Comparison to film of 9/18/57 reveals no change. A pleuro-pericordial adhesion present in 1953 is noted.

GEORGE W. WRIGHT, M. D.
Saint Luke's Hospital
11311 Shaker Boulevard
Cleveland 4, Ohio

KK-2719

Name: ¶ Plant: Millington, N. J. (NGC)

No. 21-57-B Reading Date: 10/4/57

Interpretation of Single roentgenogram of chest

taken on 9/18/57 compared with taken on

No change when compared to 12/1/55.

GEORGE W. WRIGHT, M. D.
Saint Luke's Hospital
11311 Shaker Boulevard
Cleveland 4, Ohio

KK 12790

GEORGE W. WRIGHT, M. D.

DEPARTMENT OF
EXPERIMENTAL MEDICINE

ST. LUKE'S HOSPITAL
11311 SHAKER BLVD.
CLEVELAND 4, OHIO

January 3, 1956

No. 55-21-B
Name

National Gypsum Co.
Millington, N. J.

Interpretation of single roentgenogram
of chest taken on 12-1-55
compared with taken on 9-15-53

No change.

KK 12791

GEORGE W. WRIGHT, M.D.

DEPARTMENT OF
EXPERIMENTAL MEDICINE

SAINT LUKE'S HOSPITAL
11311 SHAKER BLVD.
CLEVELAND 4, OHIO

No. 136
Name [redacted]

Natl. Gypsum Co.
Millington, N.J.

Interpretation of single roentgenogram
of chest taken on 12-10-53
compared with taken on

No significant abnormality seen.

KK 12792

GEORGE W. WRIGHT, M.D.

DEPARTMENT OF
EXPERIMENTAL MEDICINE

SAINT LUKE'S HOSPITAL
11311 SHAKER BLVD.
CLEVELAND 4, OHIO

No. 55
Name

Natl. Gypsum Co.
Millington, N.J.

Interpretation of single roentgenogram
of chest taken on 9-15-53
compared with taken on

There is a peculiar density in the 4th right interspace. It has the appearance of an artefact. No abnormality of an occupational nature is seen.

This film should be repeated.

KK12793

Date 6/

Name [redacted]

Tested by WHITELANCE

Center No. 34

49

Estimates Accuracy: Good ___ Fair ___ Poor

ONE AUDIOGRAM

Audiogram Code

	AIR	BONE
Right	O—O	>
Left	X—X	<

Average Loss A/C

Freq.	R	L
500		
1000		
2000		
Avg.		

Additional Tests

REDUCED DLS

4000 & 6000 CPS

FREQ	250	500	1000	2000	4000	6000
R						
L						

SPEECH HEARING TESTS

	R	L
Test		
Speech Reception Threshold (SRT)	40	40
Discrimination Scores (PB)		

DISTORTED SPEECH TESTS

	Low-Pass	Comb.
R		
L		

PHYSICAL EXAMINATION

CLOCK NUMBER 143 OCTOBER 1947

NAME [redacted]

ADDRESS

CITY

BLOOD TEST: NEGATIVE ✓ POSITIVE

EYES: 20 30

EARS:

NOSE:

THROAT:

HEART:

BLOOD PRESSURE:

URINE ANALYSIS: albumin 1+ micro. few casts

X-RAY: ✓

REMARKS:

[illegible signature]

Physician's Signature

RK 2798

MAY - 5 1950

PHYSICAL EXAMINATION

CLOCK NUMBER 143 DATE Jan. 14, 1949

NAME [redacted]

ADDRESS

CITY

BLOOD TEST

EYES Left 6 Right 6 Both 6

EARS ✓

NOSE ✓

THROAT: ✓

HEART ✓

BLOOD PRESSURE 120/60

URINE ANALYSIS ✓

X-RAY ✓

REMARKS

A. J. Bauman

Physician's Signature

PHYSICAL EXAMINATION

CLINIC NUMBER 43 DATE June 8, 1951

NAME

ADDRESS

CITY

BLOOD TEST C

EYES L. 20/20 R. 20/20

EARS C

NOSE C

THROAT C

HEART C

BLOOD PRESSURE 112/70

URINE ANALYSIS C

X-RAY C

REMARKS

A. H. Baumann
Physician's Signature

KK 12800

CLOCK NUMBER 143 DATE 11-21-57

NAME [redacted]

ADDRESS [redacted] CITY & STATE [redacted]

BLOOD TEST

EYES L 20-20 R 20-20

EARS

NOSE

THROAT

HEART

BACK

BLOOD PRESSURE 128/78

HERNIA

URINE ANALYSIS

X-RAY 36

PREVIOUS INJURIES

REMARKS

[redacted]

EXAMINER'S SIGNATURE

KK 12801

NATIONAL GYPSUM COMPANY

Sales District

Office

Name [redacted] Address [redacted] Plant Mil.

Date April 17, 1959 Dept. Check No.

Age 46 Color W S M W D* Children

PHYSICAL RECORD
(TO BE COMPLETED BY PERSONNEL DEPARTMENT)

Arthritis Epilepsy Hernia

Operations — List on reverse side any hospital admissions in past 5 years.

Venereal Diseases Tuberculosis

Liquor Tobacco Drugs

Other Illnesses

Injuries – description, location, % disability

Compensation Received — Do you have a workmen's compensation case pending for either injury or illness?

Have you a history of silicosis or any other dust disease? — Have you ever been in military service?

Have any of your parents or brothers or sisters had Tuberculosis, Cancer, Diabetes, Epilepsy or Insanity?

Last previous employment

I certify that the above answers are true, correctly recorded, and that I am in good health, and that I have never suffered from Silicosis, except (history)

Signature of Applicant Witness

* If divorced, give date and place

PHYSICAL EXAMINATION
(TO BE COMPLETED BY DOCTOR)

Over Weight
Normal Weight
Under Weight

Height 5'7 Weight 137

Eyes: Right 5/5 Left 5/5 Corrected: Right Left Binocular Vision

Pupils ✓ Cornea ✓

Lungs ✓ Shortness of Breath Chest X-Ray

Heart ✓ Blood Pressure 120/72 Pulse 74

Ears ✓ Nose ✓ 20/20 Teeth ✓ 20/

Throat and Tonsils ✓ Hearing: Right 20/20 Left 20/20

Abdomen ✓ Hernia ✓

Spine ✓ Hemorrhoids ✓

Extremities ✓

Scars ✓ (Note % of defects if any exist) Musculature ✓

Skin ✓ Glands ✓ (Head and neck only – give locations) Genitals ✓

Reflexes ✓ Mentality ✓

Blood Test ✓ Urinalysis Sugar trace

General Condition: Good ✓ Fair Poor Nutrition: Good Fair Poor

Do you recommend applicant for work? Yes Type of Work?

Remarks

APPROVED KK [illegible] 52

FOREMAN Date 4-17-59

SAFETY SUPERVISOR Examined by W H Bauma

PLANT

THIS EMPLOYEE'S CONDITION IS KNOWN BY HIS SUPERVISOR. YES ✓ NO

NATIONAL GYPSUM COMPANY

Sales District
Office
Plant Millington, N.J.

Name [redacted] Address [redacted]

Date 4/3/61 Dept. Check No. 143

48 Color W S M W D* Children

PHYSICAL RECORD
(TO BE COMPLETED BY PERSONNEL DEPARTMENT)

Arthritis Epilepsy Hernia

Operations — List on reverse side any hospital admissions in past 5 years.

Venereal Diseases Tuberculosis

Liquor Tobacco Drugs

Other Illnesses

Injuries — description, location, % disability

Compensation Received — Do you have a workmen's compensation case pending for either injury or illness?

Have you a history of silicosis or any other dust disease? — Have you ever been in military service?

Have any of your parents or brothers or sisters had Tuberculosis, Cancer, Diabetes, Epilepsy or Insanity?

Last previous employment

I certify that the above answers are true, correctly recorded, and that I am in good health, and that I have never suffered from Silicosis, except (history)

Signature of Applicant Witness

* If divorced, give date and place

PHYSICAL EXAMINATION
(TO BE COMPLETED BY DOCTOR)

Over Weight
Normal Weight ✓
Under Weight

Height 5'5 1/4" Weight 143

Eyes: Right 20/20 Left 20/25 Corrected: Right Left Binocular Vision

Pupils ✓ Cornea ✓

Lungs ✓ Shortness of Breath ✓ Chest X-Ray —

Heart ✓ Blood Pressure 122/74 Pulse 78

Ears ✓ Nose ✓ Teeth ✓

Throat and Tonsils ✓ Hearing: Right 20/w Left 20/w

Abdomen ✓ Hernia

Spine ✓ Hemorrhoids ✓

Extremities ✓

Scars ✓ (Note % of defects if any exist) Musculature ✓

Skin ✓ Glands ✓ (Head and neck only — give location) Genitals ✓

Reflexes ✓ Mentality ✓

Blood Test ✓ Urinalysis ✓

General Condition: Good ✓ Fair Poor Nutrition: Good ✓ Fair Poor

Do you recommend applicant for work? A Type of Work?

Remarks KK-2933

APPROVED

FOREMAN Date 4-19-61

SAFETY SUPERVISOR Examined by [signature] M

PLANT MANAGER THIS EMPLOYEE'S CONDITION IS KNOWN BY HIS SUPERVISOR. YES ☐ NO ☐

NATIONAL GYPSUM COMPAN[illegible]

Sales District

Office

Name [redacted] Address [redacted] Plant Millington, N.J.

Date Dept. Check No. 243

50 Color S M W D* Children

PHYSICAL RECORD
(TO BE COMPLETED BY PLANT OR OFFICE)

Arthritis Epilepsy Hernia

Operations — List on reverse side any hospital admissions in past 5 years.

Venereal Diseases Tuberculosis

Liquor Tobacco Drugs

Other Illnesses

Injuries – description, location, % disability

Compensation Received Do you have a workmen's compensation case pending for either injury or illness?

Have you a history of silicosis or any other dust disease? Have you ever been in military service?

Have any of your parents or brothers or sisters had Tuberculosis, Cancer, Diabetes, Epilepsy or Insanity?

Last previous employment

I certify that the above answers are true, correctly recorded, and that I am in good health, and that I have never suffered from Silicosis, except (history)

Signature of Applicant Witness

* If divorced, give date and place

PHYSICAL EXAMINATION
(TO BE COMPLETED BY DOCTOR)

Over Weight
Normal Weight ✓
Under Weight

eight 5'-5¼" Weight 144

Eyes: Right 20/20 Left 20/20 Corrected: Right Left Binocular Vision

Pupils ✓ Cornea ✓

Lungs ✓ Shortness of Breath NONE Chest X-Ray —

Heart ✓ Blood Pressure 110/70 Pulse 76

Ears ✓ Nose ✓ Teeth

Throat and Tonsils ✓ Hearing: Right 20/20 Left 20/20

Abdomen ✓ Hernia ✓

Spine ✓ Hemorrhoids ✓

Extremities ✓

Scars ✓ (Note % of defects if any exist) Musculature ✓

Skin ✓ Glands ✓ (Head and neck only – give location) Genitals ✓

Reflexes ✓ Mentality ✓

Blood Test ✓ Urinalysis ✓

General Condition: Good ✓ Fair Poor Nutrition: Good ✓ Fair Poor

Do you recommend applicant for work? A Type of Work?

emarks KK-2801.

APPROVED

FOREMAN Date 6/12/63

SAFETY SUPERVISOR

PLANT Examined by A. H. Bauman MD

THIS EMPLOYEE'S CONDITION IS KNOWN BY HIS SUPERVISOR. YES ✓ NO —

TIONAL GYPSUM CO...

SICAL EXAMINATION RECORD

DATE 7-27-

☐ PRE-EMPLOYMENT ☐ REINSTATEMENT ☒ PERIODIC HEALTH

ADDRESS

T... OF BIRTH 12/7/12 (AGE 53) ☐ SINGLE ☒ MARRIED OTHER

ST EMPLOYMENT National Gypsum Company

HT	DISFIGUREMENT – FACE, HEAD OR NECK	VISION–DISTANT	VISION–NEAR	WASSERMAN
5'11"	Neg.			To let.
WT		C.R.E. 20/20	20/	URINALYSIS
170		L.E. 20/20	20/	SUGAR Neg ALBUMIN Neg

HEART	CHEST	HERNIA	ABDOMEN	V.S.P.
Good Quality 70 Systolic.	Well developed	Neg	Neg	

CONFIGURATION CHEST EXPANSION	BLOOD PRESSURE	INGUINAL RINGS	
good bilaterally	122/78	R Norm. L weak.	NORMAL ENLARGED RELAXED

LEGS	OPERATIVE SCARS
Clear.	4" rt inguinal scar.

BACK AND EXTREMITIES – EDEMA, AMPUTATIONS, FUNCTIONAL DEFECTS, DEFORMITIES

Grossly normal

...FIC FINDINGS – NEUROLOGICAL

Neg

SKIN ERUPTION

Neg

SUMMARY OF PERMANENT DEFECTS, IMPAIRMENTS; EXAMINEE HAS BEEN ADVISED OF SIGNIFICANT FINDINGS ☐ YE ☐ NO

EMOTIONAL STABILITY				INTELLIGENCE
Good				Good.
APPLICANT'S SIGNATURE	Accept	Condit. Accept	Reject	PHYSICIAN'S SIGNATURE
				C. M. Stokes
JOB ASSIGNMENT				PREVIOUS MEDICAL

COMPANY APPROVALS	DATE	PART EXAMINED	FILM NO.
PERSONNEL MANAGER BUFFALO	X-RAY REPORT – RADIOGRAPHIC FINDINGS		
DISTRICT S... AGER			
PLANT MANAGER			KK 12SC5
SAFETY SUPER.			

NG 909 R+

ATIONAL GYPSUM COMPANY

[ ] SALARIED PLANT, OFFICE, [illegible] DISTRICT [illegible]
[X] HOURLY

IYSICAL EXAMINATION RECORD

DATE 1971

[ ] PRE-EMPLOYMENT [ ] REINSTATEMENT [X] PERIODIC HEALTH

E ______ ADDRESS ______

... OF BIRTH 12/7/12 (AGE 59)   [ ] SINGLE [X] MARRIED OTHER ______

AST EMPLOYMENT ______

PREVIOUS MEDICAL

IGHT -5½	DISFIGUREMENT – FACE, HEAD OR NECK: Neg.	VISION–DISTANT with/without glasses: R.E. 20/ L.E. 20/ COLOR VISION:	VISION–NEAR with/without glasses: R.E. 20/ L.E. 20/	WASSERMAN: To lab. Hbg
IGHT 143				URINALYSIS: Neg. SUGAR ALBUMIN
EST: Neg. CONFIGURATION: Well developed EXPANSION		HERNIA: Neg.		
ART: Neg. BLOOD PRESSURE: 126/70		INGUINAL RINGS: R. N L. N		NORMAL ENLARGED RELAXED
NGS: Clear		OPERATIVE SCARS: Neg.		

EMALE APPLICANTS – DATE OF LAST MENSTRUAL PERIOD MENSES

ACK AND EXTREMITIES – EDEMA, AMPUTATIONS, FUNCTIONAL DEFECTS, DEFORMITIES

Neg.

EARING

Good

IC FINDINGS – ADDITIONAL

EUROLOGICAL

Neg

KIN ERUPTION Neg.

ENERAL CONDITION: [✓] GOOD [ ] FAIR [ ] POOR: EXAMINEE HAS BEEN ADVISED OF SIGNIFICANT FINDINGS [ ] YES [ ] NO
SUMMARY OF PERMANENT DEFECTS, IMPAIRMENTS:

APPLICANT'S SIGNATURE (HERE AND ON REVERSE SIDE) | EMOTIONAL STABILITY: Good | INTELLIGENCE

JOB ASSIGNMENT | Accept ✓ | Conditional Acceptance–Reasons | Reject | PHYSICIAN'S SIGNATURE [signature]

COMPANY APPROVALS | DATE | PART EXAMINED | FILM NO.

PERSONNEL MANAGER BUFFALO

X-RAY REPORT – RADIOGRAPHIC FINDINGS

DISTRICT SALES MANAGER

PLANT MANAGER

SAFETY ...

KK12906

M.D.

Name [redacted] Plant: Millington, N.J.

No. 25519 Reading Date 2/29/72

Interpretation of Single roentgenogram of chest

taken on 2/4/72

See previous reports indicating the development of shadows since 1953 which would be consistent with a diagnosis of asbestosis and thickened pleura. The current film shows less evidence of pleura fluid on the right. This reduces the likelihood of a mesothelioma, a point raised with regard to the '70 film.

GEORGE W. WRIGHT, M. D.
Saint Luke's Hospital
11311 Shaker Boulevard
Cleveland, Ohio 44104

KK 12505

MARKET 3-5080

AUDIOMETRIC EVALUATION

Date _____ Center No. 34

Name _____ Age 49 Sex _____ Test No. _____

Tested by MAINTENANCE Audiometer _____ Estimated Accuracy Good ___ Fair ___ Poor

PURE TONE AUDIOGRAM

Frequency in Cycles per Second

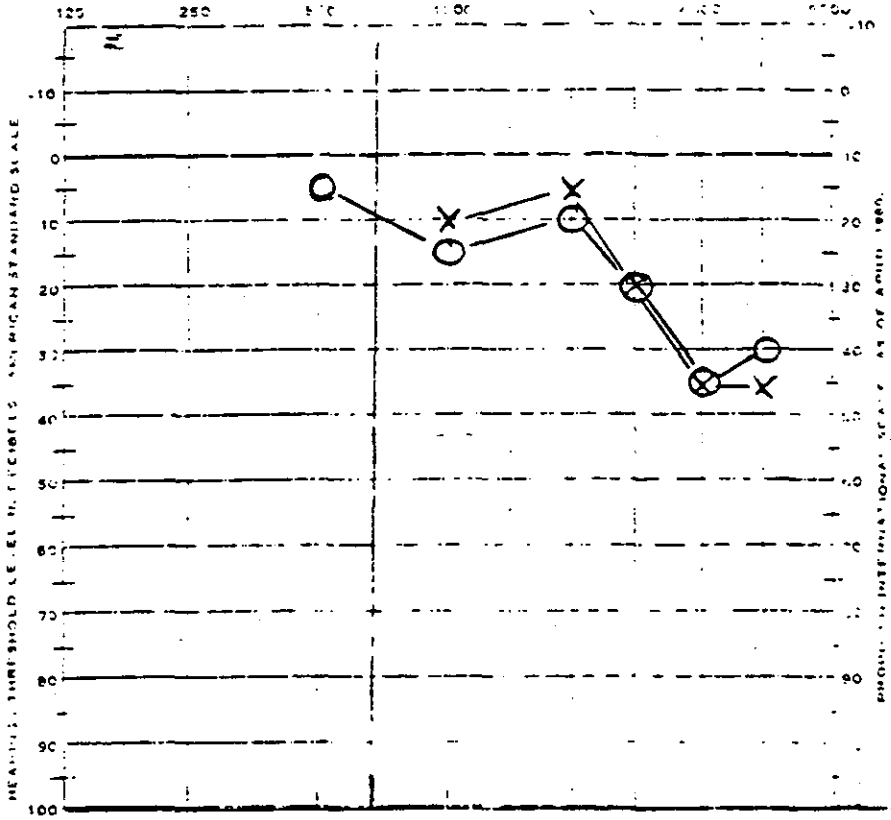

Audiogram Code

	AIR		BONE	
	Unmasked	Masked	Unmasked	Masked
R	O–O	Δ–Δ	[illegible]	> – >
L	X–X	□–□	[illegible]	< – <

Average Loss A-C

Freq.	R	L
500		
1000		
2000		
[illegible]		
Avg.		

Additional Tests

REDUCED DIS
4000 & 6000 cps.

	125	250	500	1000	2000	4000	8000
R							
L							

SPEECH HEARING TESTS

Test	R	L
[illegible]	dB	dB
Discrim. Scores	Quiet	%	%
	Noise	%	%

DISTORTED SPEECH TESTS

	Low-Pass	Plomb.
R		
L		

KK 2510

ATIONAL GYPSUM COMPAN( ) ☐ SALARIED PLANT, OFFICE, ☐ES DISTRICT Wilmington
☒ HOURLY

HYSICAL EXAMINATION RECORD DATE 1971

☐ PRE-EMPLOYMENT ☐ REINSTATEMENT ☒ PERIODIC HEALTH

Name _____ ADDRESS _____

ATE OF BIRTH 12/7/12 (AGE 59) ☐ SINGLE ☒ MARRIED OTHER -

AST EMPLOYMENT _____

HEIGHT 5'5½	DISFIGUREMENT – FACE, HEAD OR NECK: neg.	VISION - DISTANT with or without glasses	VISION - NEAR with or without glasses	PREVIOUS MEDICAL: WASSERMAN: Neg.
WEIGHT 143		R.E. 20/	R.E. 20	
		L.E. 20/	L.E. 20	URINALYSIS: neg.
		COLOR VISION:		SUGAR ALBUMIN
CHEST: neg.	CONFIGURATION: Well developed.	EXPANSION	HERNIA: neg.	
HEART: neg.	BLOOD PRESSURE: 126/70		INGUINAL RINGS: R ½ L ½	NORMAL / ENLARGED / RELAXED
LUNGS: Clear			OPERATIVE SCARS: neg.	

EMALE APPLICANTS – DATE OF LAST MENSTRUAL PERIOD _____ MENSES

ACK AND EXTREMITIES – EDEMA, AMPUTATIONS, FUNCTIONAL DEFECTS, DEFORMITIES

neg

Good

PECIFIC FINDINGS – ADDITIONAL

NEUROLOGICAL

neg

SKIN ERUPTION neg

ENERAL CONDITION: ☑ GOOD ☐ FAIR ☐ POOR; EXAMINEE HAS BEEN ADVISED OF SIGNIFICANT FINDINGS ☐ YES ☐ NO

SUMMARY OF PERMANENT DEFECTS, IMPAIRMENTS:

APPLICANT'S SIGNATURE (HERE AND ON REVERSE SIDE)		EMOTIONAL STABILITY Good	INTELLIGENCE
JOB ASSIGNMENT	Acceptable / Conditional Acceptance – Reasons	Rejected	EXAMINER'S SIGNATURE

COMPANY APPROVALS	DATE	PART EXAMINED	FILM NO.
PERSONNEL MANAGER BUREAU	X-RAY REPORT – RADIOGRAPHIC FINDINGS		
PLANT MANAGER			
SAFETY			

KK 22916

M D

ATIONAL GYPSUM COMPANY

PLANT, OFFICE, SALES DISTRICT

YSICAL EXAMINATION RECORD

DATE 9-29-65

☐ PRE-EMPLOYMENT ☐ REINSTATEMENT ☒ PERIODIC HEALTH

[redacted] ADDRESS

ATE OF BIRTH 12/7/12 (AGE 53) ☐ SINGLE ☒ MARRIED OTHER

AST EMPLOYMENT National Gypsum Company

EIGHT 5'5"	DISFIGUREMENT – FACE, HEAD OR NECK Nig.	VISION–DISTANT C.R.E. 20/20	VISION–NEAR 20/	WASSERMAN Hbr To let.
EIGHT 140		L.E. 20/20	20/	URINALYSIS SUGAR Neg ALBUMIN Neg
ART Good Quality No murmurs.	CHEST Well developed	HERNIA Neg		ABDOMEN Neg L.M.P.
ONFIGURATION CHEST EXPANSION Equal bilaterally	BLOOD PRESSURE 122/78	INGUINAL RINGS R Norm. L. weak.		NORMAL ENLARGED RELAXED
UNGS Clear.		OPERATIVE SCARS 4" rt inguinal scar.		

BACK AND EXTREMITIES – EDEMA, AMPUTATIONS, FUNCTIONAL DEFECTS, DEFORMITIES

Grossly normal

SPECIFIC FINDINGS – NEUROLOGICAL

Neg

SKIN ERUPTION

Neg

SUMMARY OF PERMANENT DEFECTS, IMPAIRMENTS; EXAMINEE HAS BEEN ADVISED OF SIGNIFICANT FINDINGS ☐ YE ☐ NO

EMOTIONAL STABILITY Good			INTELLIGENCE Good.		
APPLICANT'S SIGNATURE	Accept	Condit. Accept	Reject	PHYSICIAN'S SIGNATURE C. M. Hokanson	
JOB ASSIGNMENT			PREVIOUS MEDICAL		

COMPANY APPROVALS	DATE	PART EXAMINED	FILM NO.
PERSONNEL MANAGER BUFFALO	X-RAY REPORT – RADIOGRAPHIC FINDINGS		
TRICT ES NAGER			
PLANT MANAGER			KK-2-17
SAFETY SUPER.			

NG 909 R-

NATIONAL GYPSUM COMPANY

Sales District

Office

Name [redacted] Address [redacted] Plant Millington, N.J.

Dept. Check No. 243

Age 50 Color S M W D* Children

PHYSICAL RECORD
(TO BE COMPLETED BY PLANT OR OFFICE)

Arthritis — Epilepsy Hernia

Operations (List on reverse side any hospital admissions in past 5 years.)

Venereal Diseases Tuberculosis

Liquor Tobacco Drugs

Other Illnesses

Injuries – description, location, % disability

Compensation Received Do you have a workmen's compensation case pending for either injury or illness?

Have you a history of silicosis or any other dust disease? Have you ever been in military service?

Have any of your parents or brothers or sisters had Tuberculosis, Cancer, Diabetes, Epilepsy or Insanity?

Last previous employment

I certify that the above answers are true, correctly recorded, and that I am in good health, and that I have never suffered from Silicosis, except (history)

Signature of Applicant Witness

* If divorced, give date and place

PHYSICAL EXAMINATION
(TO BE COMPLETED BY DOCTOR)

Over Weight
Normal Weight ✓
Under Weight

Height 5'-5¼" Weight 144

Eyes: Right 20/20 Left 20/20 Corrected: Right Left Binocular Vision

Pupils ✓ Cornea ✓

Lungs ✓ Shortness of Breath NONE Chest X-Ray —

Heart ✓ Blood Pressure 110/70 Pulse 76

Ears ✓ Nose ✓ Teeth

Throat and Tonsils ✓ Hearing: Right 20/20 Left 20/20

Abdomen ✓ Hernia ✓

Spine ✓ Hemorrhoids ✓

Extremities ✓

Scars ✓ (Note % of defects if any exist) Musculature ✓

Skin ✓ Glands ✓ (Head and neck only – give location) Genitals ✓

Reflexes ✓ Mentality ✓

Blood Test ✓ Urinalysis ✓

General Condition: Good ✓ Fair Poor Nutrition: Good ✓ Fair Poor

Do you recommend applicant for work? A Type of Work?

Remarks

APPROVED

FOREMAN Date 6/12/63

SAFETY SUPERVISOR

PLANT Examined by A. J. Bauman MD M.D.

THIS EMPLOYEE'S CONDITION IS KNOWN BY HIS SUPERVISOR YES ☐ NO ☐

NATIONAL GYPSUM COMPANY

Sales District

Office

Name [illegible] Address Plant Millington, N.J.

4/[illegible]/61 Dept. Check No. 143

Age 48/49 Color W S M W D* Children

PHYSICAL RECORD
(TO BE COMPLETED BY PERSONNEL DEPARTMENT)

Arthritis Epilepsy Hernia

Operations — List on reverse side any hospital admissions in past 5 years.

Venereal Diseases Tuberculosis

Liquor Tobacco Drugs

Other Illnesses

Injuries – description, location, % disability

Compensation Received — Do you have a workmen's compensation case pending for either injury or illness?

Have you a history of silicosis or any other dust disease? — Have you ever been in military service?

Have any of your parents or brothers or sisters had Tuberculosis, Cancer, Diabetes, Epilepsy or Insanity?

Last previous employment

I certify that the above answers are true, correctly recorded, and that I am in good health, and that I have never suffered from Silicosis, except (history)

Signature of Applicant Witness

* If divorced, give date and place

PHYSICAL EXAMINATION
(TO BE COMPLETED BY DOCTOR)

Over Weight
Normal Weight ✓
Under Weight

Height 5'5 1/4" Weight 143

Eyes: Right 20/20 Left 20/25 Corrected: Right Left Binocular Vision

Pupils ✓ Cornea ✓

Lungs ✓ Shortness of Breath ✓ Chest X-Ray —

Heart ✓ Blood Pressure 122/74 Pulse 78

Ears ✓ Nose ✓ Teeth ✓

Throat and Tonsils ✓ Hearing: Right 20/w Left 20/20

Abdomen ✓ Hernia

Spine ✓ Hemorrhoids ✓

Extremities ✓

Scars ✓ (Note % of defects if any exist) Musculature ✓

Skin ✓ Glands ✓ (Head and neck only – give locations) Genitals ✓

Reflexes ✓ Mentality ✓

Blood Test ✓ Urinalysis ✓

General Condition: Good ✓ Fair Poor Nutrition: Good ✓ Fair Poor

you recommend applicant for work? A Type of Work? KK [illegible]19

Remarks

APPROVED

FOREMAN

SAFETY SUPERVISOR

PLANT

Date 4-19-61

Examined by [signature] M.D.

THIS EMPLOYEE'S CONDITION IS KNOWN BY HIS SUPERVISOR YES ☐ NO ☐

NATIONAL GYPSUM COMPANY

Sales District 11

Office

Name [redacted] Address [redacted] Plant Mill.

April 17, 1959 Dept. Check No.

Age 46 Color W S M W D* Children

PHYSICAL RECORD

(TO BE COMPLETED BY PERSONNEL DEPARTMENT)

Arthritis — Epilepsy Hernia

Operations List on reverse side any hospital admissions in past 5 years.

Venereal Diseases Tuberculosis

Liquor Tobacco Drugs

Other Illnesses

Injuries – description, location, % disability

Compensation Received Do you have a workmen's compensation case pending for either injury or illness?

Have you a history of silicosis or any other dust disease? Have you ever been in military service?

Have any of your parents or brothers or sisters had Tuberculosis, Cancer, Diabetes, Epilepsy or Insanity?

Last previous employment

I certify that the above answers are true, correctly recorded, and that I am in good health, and that I have never suffered from Silicosis, except (history)

Signature of Applicant Witness

* If divorced, give date and place

PHYSICAL EXAMINATION

(TO BE COMPLETED BY DOCTOR)

Over Weight
Normal Weight
Under Weight

Height 5'5" Weight 137

Eyes: Right 5/5 Left 5/5 Corrected: Right Left Binocular Vision

Pupils ✓ Cornea ✓

Lungs ✓ Shortness of Breath Chest X-Ray

Heart ✓ Blood Pressure 110/72 Pulse 74

Ears ✓ Nose ✓ 20/20 Teeth ✓ 20/20

Throat and Tonsils ✓ Hearing: Right 20/20 Left 20/20

Abdomen ✓ Hernia ✓

Spine ✓ Hemorrhoids ✓

Extremities ✓

Scars ✓ (Note % of defects if any exist) Musculature ✓

Skin ✓ Glands ✓ (Head and neck only – give location) Genitals ✓

Reflexes ✓ Mentality ✓

Blood Test ✓ Urinalysis Sugar trace

General Condition: Good ✓ Fair Poor Nutrition: Good Fair Poor

Do you recommend applicant for work? ✓ Type of Work?

Remarks KK 12830

APPROVED

FOREMAN Date 4-17-59

SAFETY SUPERVISOR

PLANT Examined by W. Bauma

THIS EMPLOYEE'S CONDITION IS KNOWN BY HIS SUPERVISOR YES ✓ NO

PHYSICAL EXAMINATION

CLOCK NUMBER 143

DATE 11-21-58

NAME

ADDRESS [redacted] CITY & STATE

BLOOD TEST

EYES L 20-30 R 20-20

EARS

NOSE

THROAT

HEART

BACK

BLOOD PRESSURE 128/78

HERNIA

URINALYSIS

X-RAY 36

PREVIOUS INJURIES

SCARS

OK Bam

SIGNATURE

KK 2521

PHYSICAL EXAMINATION

OL. NUMBER 43 DATE June 8, 1951

NAME [redacted]

ADDRESS

CITY

BLOOD TEST U

EYES L. 20/30 R. 20/30

EARS U

NOSE U

THROAT U

HEART U

BLOOD PRESSURE 118/76

URINE ANALYSIS U

X-RAY U

REMARKS

R K Bauman
Physician's Signature

KK 12522

MAY - 5 1950

PHYSICAL EXAMINATION

CLOCK NUMBER 143 DATE Jan. 14, 1949

NAME

ADDRESS

CITY

BLOOD TEST

EYES Left 6 Right 6 Both 6

EARS —

NOSE ✓

THROAT: ✓

HEART ✓

BLOOD PRESSURE 120/60

URINE ANALYSIS —

X-RAY —

REMARKS

KK 2823

A. J. Bauman

Physician's Signature

PHYSICAL EXAMINATION

CLOCK NUMBER 143 OCTOBER 1947

NAME [redacted]

ADDRESS

CITY

BLOOD TEST: NEGATIVE ✓ POSITIVE

EYES: 20-30

EARS:

NOSE:

THROAT:

HEART:

BLOOD PRESSURE:

URINE ANALYSIS: Albumin 1+ Micro. few casts

X-RAY: ✓

REMARKS:

[illegible signature]

Physician's Signature

KK 12821

Name [redacted]

No. 25519

Interpretation of Single roentgenogram of chest

taken on 2/4/72

Plant: Millington, N.J.

Reading Date 2/29/72

See previous reports indicating the development of shadows since 1953 which would be consistent with a diagnosis of asbestosis and thickened pleura. The current film shows less evidence of pleura fluid on the right. This reduces the likelihood of a mesothelioma, a point raised with regard to the '70 film.

GEORGE W. WRIGHT, M. D.
Saint Luke's Hospital
11311 Shaker Boulevard
Cleveland, Ohio 44104

KK 128528

Name	[redacted]	Plant:	Millington, N.J.
No.	25519	Reading Date	8-20-70

Interpretation of single roentgenogram of chest
taken on 7-31-70

Comparison of a series beginning in 1953 shows that he began with a normal film and by 1968 had developed bilateral pleura involvement with a question of intralung disease as well. In the interval since 1968, he has developed what appears to be a collection of fluid in the right pleura space. Further study of this is required since the possibility of tuberculosis or mesothelioma involving the pleura must be considered.

Kim — Check this with me HPR

GEORGE W. WRIGHT, M. D.
Saint Luke's Hospital
11311 Shaker Boulevard
Cleveland, Ohio 44104

KK 12[illegible]9

Name _____ Plant: Millington, New Jersey

No. 25519 Reading Date 8-12-68

Interpretation of single roentgenogram of chest

taken on 7-19-68

Comparison to previous films shows more evidence of bilateral pleura changes with a strong suggestion of a pleura plaque on the right. Some of these changes have progressed since 1966 and would be consistent with the known effects of asbestos inhalation.

GEORGE W. WRIGHT, M. D.
Saint Luke's Hospital
11311 Shaker Boulevard
Cleveland, Ohio 44104

KK

Name _____ Plant: Millington, N.J.

No. 25519 Reading Date 10-12-66

Interpretation of single roentgenogram of chest

taken on 9-20-66

Compared to 1964, there is no change. Since 1953 the bronchovascular markings have become more prominent and the right costophrenic angle is obliterated. Provided he has had considerable exposure to asbestos fibre, he might be classed as an asbestosis suspect for further observation.

GEORGE W. WRIGHT, M. D.
Saint Luke's Hospital
11311 Shaker Boulevard
Cleveland, Ohio 44104

KK [illegible]21

Name

No. 25519

Interpretation of single roentgenogram of chest

taken on 2/7/64

Plant: Millington, N.J.

Reading Date 3/2/64

No change when compared to the film of 1962. See previous reports.

GEORGE W. WRIGHT, M. D.
Saint Luke's Hospital
11311 Shaker Boulevard
Cleveland 4, Ohio

KK 23932

Name

Plant : Millington, N. J.

No. 86-62

Reading Date : 6/5/62

Interpretation of single roentgenogram of chest

taken on 5/23/62 compared with taken on

No significant abnormality seen.

A few calcific flecks are noted in the root of the right lung.

GEORGE W. WRIGHT, M. D.
Saint Luke's Hospital
11311 Shaker Boulevard
Cleveland 4, Ohio

KK 12833

NGC

Name [redacted] Plant : Millington, New Jersey

No. 41-60 Reading Date : 4/11/60

Interpretation of [redacted] roentgenogram of chest

taken on 3/24/60 compared with taken on

Comparison to film of 9/18/57 reveals no change. A pleuro-pericordial adhesion present in 1953 is noted.

GEORGE W. WRIGHT, M. D.
Saint Luke's Hospital
11311 Shaker Boulevard
Cleveland 4, Ohio

KK-23334

Name :

Plant : Millington, N. J. (NGC)

No. 21-57-B

Reading Date : 10/4/57

Interpretation of Single roentgenogram of chest

taken on 9/18/57 compared with taken on

No change when compared to 12/1/55.

GEORGE W. WRIGHT, M. D.
Saint Luke's Hospital
11311 Shaker Boulevard
Cleveland 4, Ohio

KK 128.35

PHYSICAL EXAMINATION

CLOCK NUMBER 143 OCTOBER 1947

NAME [redacted]

ADDRESS

CITY

BLOOD TEST: NEGATIVE ✓ POSITIVE

EYES: ✓ 20·30

EARS: ✓

NOSE: ✓

THROAT: ✓

HEART: ✓

BLOOD PRESSURE: 120/80

URINE ANALYSIS: Albumen 1+ Micros. few casts

X-RAY: ✓

REMARKS:

A. J. Bauman Jr

Physician's Signature

KK-28536

ATIONAL GYPSUM COMPANY

HYSICAL EXAMINATION RECORD

__ SALARIED PLANT, OFFICE, SALES DISTRICT Millington
X HOURLY

DATE 1971

__ PRE-EMPLOYMENT __ REINSTATEMENT X PERIODIC HEALTH

NAME _____ ADDRESS _____

ATE OF BIRTH 12/7/12 (AGE 59) __ SINGLE X MARRIED OTHER _____

AST EMPLOYMENT _____ PREVIOUS MEDICAL

EIGHT 5'5½	DISFIGUREMENT – FACE, HEAD OR NECK: neg.	VISION-DISTANT with/w out glasses: R.E. 20/ L.E. 20/ COLOR VISION:	VISION-NEAR with/w/out glasses: R.E. 20 L.E. 20	WASSERMAN: Do last Hb:
EIGHT 143				URINALYSIS: SUGAR neg ALBUMIN
CHEST: neg. CONFIGURATION: Well developed EXPANSION		HERNIA: neg.		
HEART: neg BLOOD PRESSURE: 126/70		INGUINAL RINGS: R. N. L. N.		NORMAL ENLARGED RELAXED
LUNGS: Clear		OPERATIVE SCARS: neg.		

FEMALE APPLICANTS – DATE OF LAST MENSTRAL PERIOD _____ MENSES _____

BACK AND EXTREMITIES – EDEMA, AMPUTATIONS, FUNCTIONAL DEFECTS, DEFORMITIES

neg

HEARING: Good

SPECIFIC FINDINGS – ADDITIONAL

NEUROLOGICAL

neg

SKIN ERUPTION: neg

GENERAL CONDITION: X GOOD __ FAIR __ POOR: EXAMINEE HAS BEEN ADVISED OF SIGNIFICANT FINDINGS X YES __ NO

SUMMARY OF PERMANENT DEFECTS, IMPAIRMENTS:

APPLICANT'S SIGNATURE HERE AND ON REVERSE SIDE | EMOTIONAL STABILITY: Good | INTELLIGENCE: Good

JOB ASSIGNMENT | Accept: X | Conditional Acceptance–Reasons | Reject | Physician's Signature

COMPANY APPROVALS

PERSONNEL MANAGER BUFFALO

DISTRICT S/ ..ER

PLANT ANAGER

SAFETY SUPER.

DATE | PART EXAMINED | FILM NO.

X-RAY REPORT – RADIOGRAPHIC FINDINGS

KK 12938

M.D.

NATIONAL GYPSUM COMPANY

PLANT, OFFICE, SALES DISTRICT Millington-Found

PHYSICAL EXAMINATION RECORD

DATE 9-29-65

☐ PRE-EMPLOYMENT ☐ REINSTATEMENT X PERIODIC HEALTH

ADDRESS!

DATE OF BIRTH 12/7/12 (AGE 53) ☐ SINGLE ☒ MARRIED OTHER

LAST EMPLOYMENT National Gypsum Company

HEIGHT	DISFIGUREMENT – FACE, HEAD OR NECK	VISION-DISTANT	VISION-NEAR	WASSERMAN	Hx:
5'5"	Eyg.			To Lab.	
WEIGHT		C.R.E. 20/20	20/	URINALYSIS	
140		L.L.E. 20/20	20/	SUGAR Neg ALBUMIN Neg	

HEART	CHEST	HERNIA	ABDOMEN	L.M.P.
Good Quality No Murmurs.	Well developed	neg	neg	

CONFIGURATION CHEST EXPANSION	BLOOD PRESSURE	INGUINAL RINGS	NORMAL ENLARGED RELAXED
Equal bilaterally	122/78	R Norm. L weak.	

LUNGS	OPERATIVE SCARS
Clear.	4" rt inguinal scar.

BACK AND EXTREMITIES – EDEMA, AMPUTATIONS, FUNCTIONAL DEFECTS, DEFORMITIES

Grossly normal

SPECIFIC FINDINGS – NEUROLOGICAL

neg

SKIN ERUPTION

neg

SUMMARY OF PERMANENT DEFECTS, IMPAIRMENTS: EXAMINEE HAS BEEN ADVISED OF SIGNIFICANT FINDINGS ☐ YES ☐ NO

EMOTIONAL STABILITY				INTELLIGENCE	
Good				good.	
APPLICANT'S SIGNATURE	Accept	Condit. Accept	Reject	PHYSICIAN'S SIGNATURE	
				G. M. Hankins	
JOB ASSIGNMENT				PREVIOUS MEDICAL	

COMPANY APPROVALS	DATE	PART EXAMINED	FILM NO.
PERSONNEL MANAGER BUFFALO			
DISTRICT SALES MANAGER	X-RAY REPORT – RADIOGRAPHIC FINDINGS		
PLANT MANAGER			
SAFETY SUPER.			

KK 25539

M.I

NG 309 Rev

NATIONAL GYPSUM COMPANY

Sales District

Office

Name [redacted] Address [redacted] Plant Millington, N.J.

e Dept. Check No. 243

Age 50 Color S M W D* Children

PHYSICAL RECORD
(TO BE COMPLETED BY PLANT OR OFFICE)

Arthritis — Epilepsy Hernia

Operations — List on reverse side any hospital admissions in past 5 years.

Venereal Diseases Tuberculosis

Liquor Tobacco Drugs

Other Illnesses

Injuries – description, location, % disability

Compensation Received — Do you have a workmen's compensation case pending for either injury or illness?

Have you a history of silicosis or any other dust disease? — Have you ever been in military service?

Have any of your parents or brothers or sisters had Tuberculosis, Cancer, Diabetes, Epilepsy or Insanity?

Last previous employment

I certify that the above answers are true, correctly recorded, and that I am in good health, and that I have never suffered from Silicosis, except (history)

Signature of Applicant Witness

* If divorced, give date and place

PHYSICAL EXAMINATION
(TO BE COMPLETED BY DOCTOR)

Over Weight
Normal Weight ✓
Under Weight

Height 5'-5 1/4" Weight 144

Eyes: Right 20/20 Left 20/20 Corrected: Right Left Binocular Vision

Pupils ✓ Cornea ✓

Lungs ✓ Shortness of Breath NONE Chest X-Ray —

Heart ✓ Blood Pressure 117/70 Pulse 76

Ears ✓ Nose ✓ Teeth

Throat and Tonsils ✓ Hearing: Right 20/20 Left 20/20

Abdomen ✓ Hernia ✓

Spine ✓ Hemorrhoids ✓

Extremities ✓

Scars ✓ (Note % of defects if any exist) Musculature ✓

Skin ✓ Glands ✓ (Head and neck only – give location) Genitals ✓

Reflexes ✓ Mentality ✓

Blood Test ✓ Urinalysis ✓

General Condition: Good ✓ Fair Poor Nutrition: Good ✓ Fair Poor

Do you recommend applicant for work? A Type of Work?

Remarks KK 12.8.10

APPROVED

FOREMAN Date 6/12/63

SAFETY SUPERVISOR

PLANT MANAGER

Examined by A. H. Bauman MD

THIS EMPLOYEE'S CONDITION IS KNOWN BY HIS SUPERVISOR. YES ☒ NO ☐

NATIONAL GYPSUM COMPANY

Sales District

Office

Name _____ Address _____ Plant Millington, N.J.

Date 4/[illegible]/61 Dept. _____ Check No. 143

Age 49 Color W S M W D* Children

PHYSICAL RECORD
(TO BE COMPLETED BY PERSONNEL DEPARTMENT)

Arthritis — Epilepsy _____ Hernia _____

Operations — List on reverse side any hospital admissions in past 5 years.

Venereal Diseases _____ Tuberculosis _____

Liquor _____ Tobacco _____ Drugs _____

Other Illnesses _____

Injuries – description, location, % disability _____

Compensation Received _____ Do you have a workmen's compensation case pending for either injury or illness? _____

Have you a history of silicosis or any other dust disease? _____ Have you ever been in military service? _____

Have any of your parents or brothers or sisters had Tuberculosis, Cancer, Diabetes, Epilepsy or Insanity? _____

Last previous employment _____

I certify that the above answers are true, correctly recorded, and that I am in good health, and that I have never suffered from Silicosis, except (history) _____

Signature of Applicant _____ Witness _____

* If divorced, give date and place _____

PHYSICAL EXAMINATION
(TO BE COMPLETED BY DOCTOR)

Over Weight
Normal Weight ✓
Under Weight

Height 5' 5 1/4" Weight 143

Eyes: Right 20/20 Left 20/25 Corrected: Right _____ Left _____ Binocular Vision _____

Pupils ✓ Cornea ✓

Lungs ✓ Shortness of Breath ✓ Chest X-Ray —

Heart ✓ Blood Pressure 122/74 Pulse 76

Ears ✓ Nose ✓ Teeth ✓

Throat and Tonsils ✓ Hearing: Right 20/w Left 20/w

Abdomen ✓ Hernia ✓

Spine ✓ — Hemorrhoids ✓

Extremities ✓

Scars ✓ (Note % of defects if any exist) Musculature ✓

Skin ✓ Glands ✓ (Head and neck only – give location) Genitals ✓

Reflexes ✓ Mentality ✓

Blood Test ✓ Urinalysis ✓

General Condition: Good ✓ Fair _____ Poor _____ Nutrition: Good ✓ Fair _____ Poor _____

Do you recommend applicant for work? A Type of Work? _____

Remarks KK 12511

APPROVED

FOREMAN Date 4-19-61

SAFETY SUPERVISOR Examined by [signature]

PLANT MANAGER

THIS EMPLOYEE'S CONDITION IS KNOWN BY HIS SUPERVISOR. YES ☐ NO ☐

NATIONAL GYPSUM COMPANY

Sales District 11

Office

Name | — Address | Plant Mill.

April 17, 1959 Dept. Check No.

Age 46 Color W S M W D* Children

PHYSICAL RECORD

(TO BE COMPLETED BY PERSONNEL DEPARTMENT)

Arthritis — Epilepsy Hernia

Operations List on reverse side any hospital admissions in past 5 years.

Venereal Diseases Tuberculosis

Liquor Tobacco Drugs

Other Illnesses

Injuries – description, location, % disability

Compensation Received Do you have a workmen's compensation case pending for either injury or illness?

Have you a history of silicosis or any other dust disease? Have you ever been in military service?

Have any of your parents or brothers or sisters had Tuberculosis, Cancer, Diabetes, Epilepsy or Insanity?

Last previous employment

I certify that the above answers are true, correctly recorded, and that I am in good health, and that I have never suffered from Silicosis, except (history)

Signature of Applicant Witness

* If divorced, give date and place

PHYSICAL EXAMINATION

(TO BE COMPLETED BY DOCTOR)

Over Weight
Normal Weight
Under Weight

Height 5' 5" Weight 137

Eyes: Right 20/ Left 20/ Corrected: Right Left Binocular Vision

Pupils ✓ Cornea ✓

Lungs ✓ Shortness of Breath Chest X-Ray

Heart ✓ Blood Pressure 120/72 Pulse 74

Ears ✓ Nose ✓ Teeth ✓

Throat and Tonsils ✓ Hearing: Right 20/20 Left 20/20

Abdomen ✓ Hernia ✓

Spine ✓ Hemorrhoids ✓

Extremities ✓

Scars ✓ (Note % of defects if any exist) Musculature ✓

Skin ✓ Glands ✓ (Head and neck only – give location) Genitals ✓

Reflexes ✓ Mentality ✓

Blood Test ✓ Urinalysis Sugar trace

General Condition: Good ✓ Fair Poor ✓ Nutrition: Good Fair Poor

Do you recommend applicant for work? ✓ Type of Work?

Remarks KK 4-23-59

APPROVED

FOREMAN Date 4-17-59

SAFETY SUPERVISOR Examined by G H Bauman, M.D.

PLANT MANAGER THIS EMPLOYEE'S CONDITION IS KNOWN BY HIS SUPERVISOR. YES ✓ NO

PHYSICAL EXAMINATION

CLOCK NUMBER 143 DATE 11-21-57

NAME [redacted]

ADDRESS [redacted] CITY & STATE [redacted]

BLOOD TEST

EYES L 20-20 R 20-20

EARS

NOSE

THROAT

HEART

BACK

BLOOD PRESSURE 128/78

HERNIA

CLOCK WORK
SYCHE ANALYSIS

X-RAY 3C

PREVIOUS INJURIES

REMARKS

[redacted]

PHYSICAL EXAMINATION

CLOCK NUMBER 43 DATE June 8,1951

NAME

ADDRESS

CITY

BLOOD TEST L

EYES L. 20/30 R. 20/30

EARS L

NOSE L

THROAT: L

HEART L

BLOOD PRESSURE 118/70

URINE ANALYSIS L

X-RAY L

REMARKS

Physician's Signature

KK 24.1.1

MAI - 5 1950

PHYSICAL EXAMINATION

CLOCK NUMBER 143 DATE Jan. 14, 1949

NAME

ADDRESS

CITY

BLOOD TEST

EYES Left 6 Right 6 Both 6

EARS ✓

NOSE ✓

THROAT: ✓

HEART ✓

BLOOD PRESSURE 120/60

URINE ANALYSIS —

X-RAY —

REMARKS

KE 128-15

A K Bauman

Physician's Signature

S. DONALD MALTON, M. D.
11 PINE ST.
MORRISTOWN, N. J. 07960
JEFFERSON 9-5461

DIPLOMATE, AMERICAN
BOARD OF PLASTIC
SURGERY

June 1, 1967

Mr. Tolin
National Gypsum Company
Millington
New Jersey

Dear Mr. Tolin:

Just a note regarding whom I originally saw on 5-17-67.

Apparently on 5-15-67 he reached for a tool and hyperflexed the terminal phalanx of his left ring finger with consequent rupture of the extensor tendon from its insertion in the terminal phalanx. This resulted in a typical "mallet finger".

He was referred to me by Dr. Albert Shkane, on 5-17-67. On 5-18-67 he was admitted to All Souls Hospital, Morristown, N. J. On 5-19-67 repair of the extensor tendon of the left ring finger was performed under general anesthesia. He was discharged on 5-20-67.

He has been seen in my office on 5-29-67 and the wound was healing well. A steel pin is placed across the distal interphalangeal joint for fixation and stabilization of the joint during healing.

Mr. ____ was permitted to return to work as of Monday, May 22, 1967. When his treatment is completed, I will submit a further progress report.

Very truly yours,

S. D. Malton

S. Donald Malton, M. D.

SDM/RMW

Case No. 713-67-017

KK 129-16

S. DONALD MALTON, M. D.
11 PINE ST.
MORRISTOWN, N. J. 07960
JEFFERSON 9-5461

DIPLOMATE, AMERICAN BOARD OF PLASTIC SURGERY

December 5, 1967

Mr. R. M. Walker
Director of Claims
Laverack & Haines, Inc.
238 Main St.
Buffalo, New York
14202

Re: [redacted]
Vs: National Gypsum Company
Ing: 5-16-67
Carrier: 712 67 017

Dear Mr. Walker:

Receipt of your letter of 10-6-67 regarding [redacted] is acknowledged.

He has complete flexion of the left ring finger. He is short full extension of the distal interphalangeal joint of the left ring finger by about 5° to 10°. Sensation is normal.

From a compensation point of view loss of the entire ring finger is considered a 10 percent loss of the hand. In this situation we have no loss of a finger, sensation is normal, and full range of motion is present except for a minimal loss of extension. On this basis, one would estimate that his percent of disability is about 1 to 2 percent loss of total hand function. Actually, 1 percent loss would be more accurate.

I trust the above answers your question.

Very truly yours,

S. Donald Malton

S. Donald Malton, M. D.

SDM/RMW

KK 23-17

S. DONALD MALTON, M. D.
11 PINE ST.
MORRISTOWN, N. J. 07960
JEFFERSON 9-5461

DIPLOMATE, AMERICAN
BOARD OF PLASTIC
URGERY

September 7, 1967

Mr. R. M. Walker
Director of Claims
Leverack & Haines, Inc.
238 Main St.
Buffalo
New York

Re: National Gypsum Co.

Dear Mr. Walker:

The following is a progress report on , employed by National Gypsum Company, of Millington, N. J. Please refer to my letter of July 24, 1967 for background.

Subsequent to his visit on 6-20-67, I again saw Mr. on 8-15-67. The rupture of the tendon must have rehealed with scar tissue and continuity was re-established. On 8-15-67 he had active extension at the distal interphalangeal joint of the left ring finger. However, he did lack full extension by ten degrees. Flexion was excellent. I did not think this lack of complete extension was significant from a functional point of view, and told him that there would be no need for any further surgery.

I again saw _____ on 9-5-67. He was still ten degrees short of full extension, but flexion was excellent, he being able to touch the palm of his hand with the tip of the ring finger. My opinion, as mentioned above, still holds, and I feel we can close the case.

No further follow-up is necessary.

I trust the above clarifies the situation.

Very truly yours,

S. Donald Malton, M. D.

SDM/RMW

KK 12848

July 24, 1967

Mr. R. M. Walker
Director of Claims
Laverack & Haines, Inc.
238 Main St.
Buffalo
New York

Re: _____
National Gypsum Co.

Dear Mr. Walker:

The following is a summary of my treatment of , employed by the National Gypsum Company, of Division Avenue, Millington, N. J. was referred to me by Dr. Albert Shkane of Millington, N. J.

On 5-15-67 he reached for a tool and apparently hyperflexed the terminal phalanx of his left ring finger with subsequent rupture of the extensor tendon at the insertion into the terminal phalanx. This resulted in a typical mallet finger deformity.

He was admitted to All Souls Hospital, Morristown New Jersey on Friday, 5-18-67 for repair. On 5-19-67 repair of the ruptured extensor tendon of the left ring finger was performed. A steel pin was used to transfix the distal interphalangeal joint in hyperextension to permit healing. The wounds healed uneventfully. The fixation pin was removed on 6-15-67. However, on exercising his finger he apparently ruptured the tendon again and the result was a 45 degree flexion deformity at the distal interphalangeal joint which is present.

In view of the above, he will need a secondary tendon repair. I believe some time in late August or September he anticipates having this done.

Enclosed is my bill for services to date.

Very truly yours,

S. Donald Malton

S. Donald Malton, M. D.

SDM/RMW

P.S.: returned to work several days following the surgery. This in no way altered the postoperative result.

KK 128:19

GEORGE W. WRIGHT, M.D.

DEPARTMENT OF
EXPERIMENTAL MEDICINE

SAINT LUKE'S HOSPITAL
11311 SHAKER BLVD.
CLEVELAND 4, OHIO

No. 55
Name

Natl. Gypsum Co.
Millington, N.J.

Interpretation of single roentgenogram
of chest taken on 9-15-53
compared with taken on

There is a peculiar density in the 4th right interspace. It has the appearance of an artefact. No abnormality of an occupational nature is seen.

KK 12-51

GEORGE W. WRIGHT, M.D.

DEPARTMENT OF
EXPERIMENTAL MEDICINE

SAINT LUKE'S HOSPITAL
11311 SHAKER BLVD.
CLEVELAND 4, OHIO

No. 136
Name

Natl. Gypsum Co.
Millington, N.J.

Interpretation of single roentgenogram
of chest taken on 12-10-53
compared with taken on

No significant abnormality seen.

KK 12852

GEORGE W. WRIGHT, M. D.

DEPARTMENT OF
EXPERIMENTAL MEDICINE

January 3, 1956

ST. LUKE'S HOSPITAL
11311 SHAKER BLVD
CLEVELAND 4, OHIO

No. 55-21-B
Name

National Gypsum Co.
Millington, N. J.

Interpretation of single roentgenogram
of chest taken on 12-1-55
compared with taken on 9-15-53

No charge.

kk 12-53

Plant: Millington, N. J. (MGC)

No. 21-57-B Reading Date: 12/4/57

Interpretation of Single roentgenogram of chest

taken on 9/12/57 compared with taken on

No change when compared to 12/1/55.

GEORGE W. WRIGHT, M. D.
Saint Luke's Hospital
11311 Shaker Boulevard
Cleveland 4, Ohio

KK 12[illegible]54