

FILE NAME: Talc (TALC)

DATE: 1989 Nov 2

DOC#: TALC038

DOCUMENT DESCRIPTION: Autopsy Records



November 2, 1989

Victor J. Ciabotti
Setright and Ciabotti
313 Montgomery Street
Syracuse, NY 13202

RE: Papineau (JA88-205)
Bracy (JA88-221)
Gibson (JA89-012)

Dear Mr. Ciabotti:

I appreciate the opportunity to analyze the lung tissues from these three former talc miners. The results of the analyses are summarized in the enclosed abstract. Case 4 in the table refers to Papineau, Case 5 refers to Bracy and Case 6 refers to Gibson. All three of these patients showed marked asbestosis plus talcosis. All three had calcified parietal pleural plaques. And, in addition, Gibson had silicosis.

If you need more detailed data or explanations, please let me know.

Sincerely,

Jerrold L. Abraham, M.D.
Associate Professor and
Director of Environmental and
Occupational Pathology

PS If you have any of the occupational history regarding Papineau, I would appreciate it since my file is limited except for the pathology.

JLA/ja
1303a



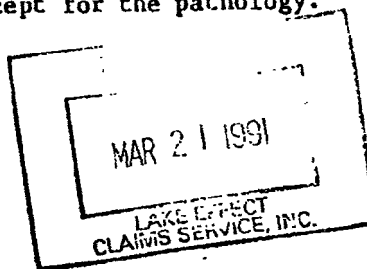

Committed to Excellence in Professional Education, Patient Care and Research.

College of Medicine

College of Graduate Studies

College of Health Related Professions

College of Nursing

University Hospital

750 East Adams Street, Syracuse, N.Y. 13210