

1-10-1978

WORKERS WITH ABNORMAL CHEST X-RAYS

PLAINTIFF'S
EXHIBIT

HAV-78

1. Edwin Brown	Asbestosis
2.	Asbestosis
3. J. Keim	Minimal emphysema ✓
4.	Asbestosis
5. Robert Loran	Asbetosis
6. Eugene O'Neal	Old parenchymal scar ✓
7. J. Thorton	Minimal fibrotic changes left base ✓
8. Madaline Pickards	C.O.P.D. ✓
9.	Old pleural thickening ✓
10. D. Roberts	Old pleural scar right base ✓
11. J. Shigowski	Increased fibrosis in linear markings ✓
12. Clifford Cummins	Asbestosis
13.	Asbestosis pneumoconiosis
14. Frank Trella	Asbestosis
15.	Increased BV markings ✓
16. John Walling	Asbestosis? possible old scar
17. Randolph Pennell	Asbestosis? very minimal changes
18. Harry Brown	Isolated pleural calcifications ✓
19.	Asbestosis



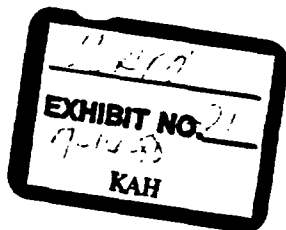

C72-003175