

ROBERT A. AMOUR, M.D.
ROBERT A. CAPUTI, M.D.
HAROLD L. GRAFF, M.D.
JOHN N. STRACHAN, M.D.

BUFFALO INDUSTRIAL MEDICAL CENTER
755 TONAWANDA STREET
BUFFALO, N. Y. 14207
TELEPHONE: 875-1514

PERIODIC HEALTH EXAMINATION REPORT



NAME: _____ DATE: 1/14/77 EMPLOYER: Georgia Pacific

Present duties (What do you do) _____

Every day Hrs./day days/wk. months/yr. for years.

Previous exposure: where — when — and for how long

Silica — sand foundry, mining, quarrying, ceramics

Silicates — talc, asbestos (type): mining, milling, fabrication, application, textiles, other

INQUIRY	YES	NO
1. Cough		☒
2. Chest pain		☒
3. SOB at rest		☒
4. SOB on effort	☒	
5. Expectoration		
6. Sleep flat h.s.	☒	
7. Pillows 0 - 1 - 2 - 3 -	☒	
8. Loss wgt./appetite		☒
9. Increasing fatigue		☒
10. Dysphagia		
11. Change in bowel habit	☒	
12. Blood loss		
Cough		☒
Vomit		☒
Bloody stool		☒
Black stool		☒
Urine		☒
Skin		☒

13. Smoking cigar/pipe/cig's
5 # pks./day for 10 years

PHYSICAL EXAMINATION AGE: HEIGHT: WEIGHT:

MUCOUS MEMBRANES (pigment, pallor, neoplasia)

CHEST: CONTOUR
EXPANSION
MOBILITY
DIAPHRAGMS
AUSCULTATION

HEART: Rhythm, rate, tones, murmurs, B.P.

ABDOMEN: Liver/Spleen

EXTREMITIES: Edema, clubbing, atrophies

NEUROLOGICAL

PCN

DTR

CUTANEOUS Dermatitis
Pigmentation
Neoplasia

ADENOPATHIES

Examinee's Signature

Signature

M.D.

SGP 0008937

VENTILATION

F.V.C. = 4400 F.E.V.₁ = 57% F.E.V.₂ = 77% F.E.V.₃ = 94%
 FEF 25% - 75% 1.25 liters/sec. M. V. V. 102. liters/minute
 IMPRESSION: NORMAL OBSTRUCTIVE RESTRICTIVE ??

ELECTROCARDIOGRAM

NO DIAGNOSTIC ABNORMALITIES

Anoxia: Q ST-T segment changes
 P Pulmonale:
 Right Heart Strain:
 Abnormalities of rhythm:
 Abnormalities of conduction:
 Other:

BLOOD COUNT NORMAL ABNORMALITIES

BLOOD CHEMISTRIES

SMA 12/60: See Attached
 SERUM ENZYMES:
 SERUM ELECTROLYTES: Na⁺ K⁺ Mg⁺⁺
 SERUM ALPHA I, ANTI TRYPSIN
 SERUM ELECTROPHORESIS: See Attached

BLOOD LEAD: MICROGRAMS %

MISCELLANEOUS:

ACHLORHYDRIA (DIAGNEX):
 OCCULT BLOOD:

URINALYSIS:

ALBUMIN SUGAR URINE LEAD MICROGRAMS/LITER URINE SULPHATE RATIO %

CHEST XRAY 5704 NORMAL ABNORMAL UICC/CINCINNATI

Moderate prominence of the right root. Some increased radiability in both uppers and in the left base. At the left base at this time are noted some pleural changes lying immediately above the diaphragm; these are not evident in the preceding film, #8894, taken 10/21/75. Lateral projection also suggests some alteration in the left leaf of the diaphragm, some tendency to blunt the costophrenic sulcus. Changes are not evident in the earlier film. Attention is directed to the history which indicates some pulmonary complaint and some change in the bowel habit. It should also be noted that ventilation studies have been decreased slightly over the previous study.

ENVIRONMENTAL DATA: Sample type duration

Examinee does have an abnormal chest and abnormal ventilation studies; he ASBESTOS: Number Fibers > 5 Mu./Cucm. should be so informed. Please advise. Audiometric study, incidentally, is entirely satisfactory.
 OTHER:
 SILICA Mgs./M³

MISC. & SUMMARY:

SGP 0008938

BUFFALO INDUSTRIAL MEDICAL CENTER
 755 TONAWANDA STREET BUFFALO, N. Y. 14207
 Telephone 875-1514

HEARING EVALUATION SUPPLEMENT

EXAMINEE: _____ S.S. No.: 110-10-8715 AGE 64

EMPLOYER Georgia Pacific

JOB ASSIGNMENT: _____

PREPLACEMENT	☐
PERIODIC	☐
BASELINE	☒ Yes ☐ No
PREVIOUS	☐
DATE:	
FOR WHOM:	

Pertinent Occupational History: _____

Pertinent Medical History: _____

Allergies: _____ Vertigo _____

Head Injury: _____ Running Ears _____

_____ Painful Ears _____

Ring in Ears: _____

Misc: _____

Military Service: _____ Duration: _____

Duties: _____

APPLICANT'S EVALUATION OF HEARING STATUS

Normal	☐	Constant	☐	Onset	☐
Not Normal	☐	Variable	☐	Progression	☐
Has trouble hearing	Yes ☐ No ☐	In Groups	☐		
In Auditoria	☐	In Noisy Places	☐		
At Distance	☐	Close	☐	Telephone	☐
Radio-TV	☐	Women and Children	☐		
		Because of Ringing in Ears	☐		

IS PERSONAL PROTECTIVE EQUIPMENT WORN ☒ Yes ☐ No

EXAMINATION

Ears	R	L
Drums		
Canal		

Nose

Throat

Tuning Fork

AUDIOMETRIC EXAMINATION

Date: 1/14/77 Time: _____ Interval since last noise exposure: _____



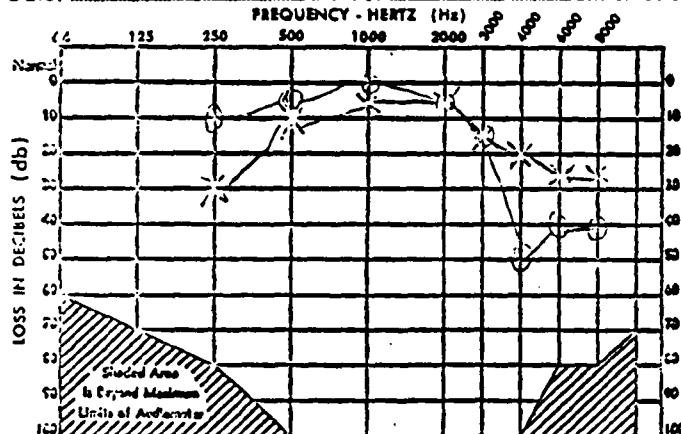

A.A.O.O. SYSTEM		OSHA PROPOSED SYSTEM	
Right Ear	Hz	Left Ear	Hz
10	250	30	250
5	500	10	500
0	1000	5	1000
5	2000	5	2000
15	3000	15	3000
50	4000	20	4000
40	6000	25	6000
40	8000	35	8000
3.3	AVERAGE	16	AVERAGE
	T.S. in db		T.S. in db

AUDIOMETER
 AM. NAT'L STAND
 SPEC. (ANSI-1969)

AIR BONE			
LEFT EAR	BLUE	X	⊗
RIGHT EAR	RED	○	○

REMARKS:

Just before factory change

Examinee's Signature: _____

Examiner: _____

SGP 0008939



ROBERT A. CAPUTI, M.D.
HAROLD L. GRAFF, M.D.
JOHN N. STRACHAN, M.D.

755 TONAWANDA STREET
BUFFALO, N. Y. 14207
TELEPHONE: 875-1514

PERIODIC HEALTH EXAMINATION REPORT

NAME: _____ DATE: 1/26/77 EMPLOYER: Georgia Pacific
Present duties (What do you do): Mechanical maintenance
sometimes electrician
Every day _____ Hrs./day _____ days/wk. _____ months/yr. for: 36 yrs. & counting
Previous exposure: where — when — and for how long
Silica — sand foundry, mining, quarrying, ceramics
Silicates — talc, asbestos (type): mining, milling, fabrication, application, textiles, other) no prev. dusty trades

INQUIRY	YES	NO
1. Cough		☒
2. Chest pain		☒
3. SOB at rest		☒
4. SOB on effort		☒
5. Expectoration		☒
6. Sleep flat h.s.	☒	
7. Pillows 0 - 1 - 2 - 3 -	<u>1</u>	
8. Loss wgt./appetite		☒
9. Increasing fatigue		☒
10. Dysphagia		☒
11. Change in bowel habit		☒
12. Blood loss		☒
Cough		☒
Vomit		☒
Bloody stool		☒
Black stool		☒
Urine		☒
Skin		☒

uncomplicated distal ant
R. 20/40-1
L. 20/30
near corrected
20/50
20/50

13. Smoking cigar/pipe/cig's
1 # pks./day for 35 years

PHYSICAL EXAMINATION 35 AGE: 54 HEIGHT: 5'8" WEIGHT: 160 ^{lb}
MUCOUS MEMBRANES (pigment, pallor, neoplasia)

CHEST: CONTOUR
EXPANSION
MOBILITY
DIAPHRAGMS
AUSCULTATION

HEART: Rhythm, rate, tones, murmurs, B.P.

ABDOMEN: Liver/Spleen

EXTREMITIES: Edema, clubbing, atrophies

NEUROLOGICAL

PCN

DTR

CUTANEOUS Dermatitis
 Pigmentation
 Neoplasia

ADENOPATHIES

Examinee's Signature

Signature

M.D.

SGP 0008941

S.V.C. = 4350 F.E.V.₁ = 82% F.E.V.₂ = 92% F.E.V.₃ = 98%
FEF 25% - 75% 3.5 liters/sec. M. V. V. 98 L/min liters/minute

IMPRESSION: NORMAL OBSTRUCTIVE RESTRICTIVE.

ELECTROCARDIOGRAM

NO DIAGNOSTIC ABNORMALITIES

Anoxia: Q ST-T segment changes
P Pulmonale:
Right Heart Strain:
Abnormalities of rhythm:
Abnormalities of conduction:
Other:

BLOOD COUNT NORMAL ABNORMALITIES

BLOOD CHEMISTRIES

SMA 12/60: See Attached
SERUM ENZYMES:
SERUM ELECTROLYTES: Na⁺ K⁺ Mg⁺⁺
SERUM ALPHA I, ANTI TRYPSIN
SERUM ELECTROPHORESIS: See Attached

BLOOD LEAD: MICROGRAMS %

MISCELLANEOUS:

ACHLORHYDRIA (DIAGNEX):
OCCULT BLOOD:

URINALYSIS:

ALBUMIN SUGAR URINE LEAD MICROGRAMS/LITER URINE SULPHATE RATIO %

CHEST XRAY 5249 NORMAL ABNORMAL UICC/CINCINNATI

Mild prominence of the root areas, few small calcific densities in each. Peripheral lung fields exhibit only minimal increase in broncho-vascular markings. Heart shadow and bony cage are normal. Chest x-ray is considered to be satisfactory. Attached ventilation study satisfactory. Examinee's overall health status insofar as these studies are concerned, would seem to be quite satisfactory, and present no significant change, from the studies of 1975. Please advise examinee; status would seem satisfactory.

OTHER

ENVIRONMENTAL DATA: Sample type duration

ASBESTOS: Number Fibers > 5 Mu./Cucm.
OTHER:
SILICA Mgs./M³

NAME: P. CHAIKIN, D.O.

M.D.

SGP 0008942

BUFFALO INDUSTRIAL MEDICAL CENTER
 755 TONAWANDA STREET BUFFALO, N. Y. 14207
 Telephone 875-1514

HEARING EVALUATION SUPPLEMENT

EXAMINEE: _____ S.S. No. 062-18-7798 AGE 54
 EMPLOYER Georgia Pacific JOB ASSIGNMENT: _____

PREPLACEMENT	☐
PERIODIC	☒
BASELINE	☒ Yes ☐ No
PREVIOUS	☐
DATE:	
FOR WHOM:	

Pertinent Occupational History: _____

 Pertinent Medical History: _____

 Allergies: _____ Vertigo _____
 Head Injury _____ Running Ears _____
 _____ Painful Ears _____
 Ringing in Ears _____
 Misc. _____
 Military Service _____ Duration _____
 Duties _____

APPLICANT'S EVALUATION OF HEARING STATUS

Normal ☐ Constant ☐ Onset ☐
 Not Normal ☐ Variable ☐ Progression ☐
 Has trouble hearing Yes ☐ No ☐ In Groups ☐
 In Auditoria ☐ In Noisy Places ☐
 At Distance ☐ Close ☐ Telephone ☐
 Radio-TV ☐ Women and Children ☐
 Because of Ringing in Ears ☐

IS PERSONAL PROTECTIVE EQUIPMENT WORN ☒ Yes ☐ No

EXAMINATION

Ears	R	L
Drums		
Canal		

Nose _____

Throat _____

Tuning Fork _____

AUDIOMETRIC EXAMINATION

Date: 1/26/77 Time: _____ Interval since last noise exposure: _____



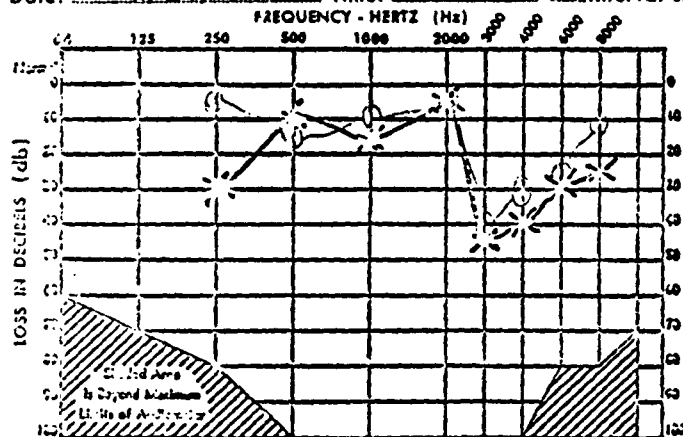

A.A.O.O. SYSTEM		
OSHA PROPOSED SYSTEM		
Right Ear	Hz	Left Ear
5	250	30
15	500	15
10	1000	15
5	2000	5
40	3000	45
30	4000	40
25	6000	30
10	8000	25
10	AVERAGE T.S. in db	10

AUDIOMETER
 AM. NAT'L STAND
 SPEC. (ANSI-1969)

AIR BONE			
LEFT EAR	BLUE	X	⊗
RIGHT EAR	RED	○	○

REMARKS: OK

Examinee's Signature: _____

Examiner: H. L. Ryan

SGP 0008943

ROBERT L. CAPUTI, M.D.
HAROLD L. GRAPP, M.D.
JOHN N. STRACHAN, M.D.

PERIODIC HEALTH EXAMINATION REPORT

755 TONAWANDA STREET
BUFFALO, N. Y. 14207
TELEPHONE: 875-1514



NAME: _____ DATE: 2/23/77 EMPLOYER: Georgia Pacific

Present duties (What do you do): _____

Every day Hrs./day days/wk. months/yr. for: years.

Previous exposure: where — when — and for how long

Silica — sand foundry, mining, quarrying, ceramics

Silicates — talc, asbestos (type): mining, milling, fabrication, application, textiles, other

INQUIRY	YES	NO
1. Cough	☒	☐
2. Chest pain	☐	☒
3. SOB at rest	☐	☒
4. SOB on effort	☐	☒
5. Expectoration	☐	☒
6. Sleep Rest h.s.	☐	☒
7. Pillows 0 - 1 - 2 - 3 - 4	☐	☒
8. Loss wgt./appetite	☐	☒
9. Increasing fatigue	☐	☒
10. Dysphagia	☐	☒
11. Change in bowel habit	☐	☒
12. Blood loss	☐	☒
Cough	☐	☐
Vomit	☐	☐
Bloody stool	☐	☐
Black stool	☐	☐
Urine	☐	☐
Skin	☐	☐

13. Smoking cigar/pipe/cig's
 # pks./day for years

PHYSICAL EXAMINATION AGE: 61 HEIGHT: 5'10" WEIGHT: 215

MUCOUS MEMBRANES (pigment, pallor, neoplasia): _____

CHEST: CONTOUR
 EXPANSION
 MOBILITY
 DIAPHRAGMS
 AUSCULTATION

HEART: Rhythm, rate, tones, murmurs, B.P.

ABDOMEN: Liver/Spleen

EXTREMITIES: Edema, clubbing, atrophies

NEUROLOGICAL

PCN

DTR

CUTANEOUS Dermatitis
 Pigmentation
 Neoplasia

ADENOPATHIES

Examinee's Signature

Signature

M.D.

SGP 0008945

F.V.C. = 4750 F.E.V.₁ = 776 F.E.V.₂ = 90% F.E.V.₃ = 95%
FEF 25% - 75% 3.5 liters/sec. M. V. V. liters/minute 120

IMPRESSION:

NORMAL

OBSTRUCTIVE

RESTRICTIVE

ELECTROCARDIOGRAM

NO DIAGNOSTIC ABNORMALITIES

Anoxia: Q
P Pulmonale:
Right Heart Strain:
Abnormalities of rhythm:
Abnormalities of conduction:
Other:

ST-T segment changes

BLOOD COUNT

NORMAL

ABNORMALITIES

BLOOD CHEMISTRIES

SMA 12/60: See Attached

SERUM ENZYMES:

SERUM ELECTROLYTES: Na⁺ K⁺ Mg⁺⁺

SERUM ALPHA I, ANTI TRYPSIN

SERUM ELECTROPHORESIS: See Attached

BLOOD LEAD: _____ MICROGRAMS %

MISCELLANEOUS:

ACHLORHYDRIA (DIAGNEX):

OCCULT BLOOD:

URINALYSIS:

ALBUMIN _____ SUGAR _____ URINE LEAD _____ MICROGRAMS/LITER URINE SULPHATE RATIO _____ %

CHEST XRAY

535 NORMAL

ABNORMAL

UICC/CINCINNATI

Mild prominence of both root areas. Some increased bronchovascular markings in both lower lobes. No evidence of specific parenchymal disease. No evidence of pleural dysplasia. Lateral projection does demonstrate some increased radiability behind the sternum. This is essentially unchanged over the previous film.

OTHER

ENVIRONMENTAL DATA: Sample type duration

ASBESTOS: Number Fibers > 5 Mu./Cucm.

OTHER:

SILICA Mgs./M³

AND A SUMMARY. Examinee has a normal ventilation study. Chest x-ray is unchanged. Audiometric examination indicates a bilateral moderate hearing loss. Please advise examinee.

FM 001111 M.D.

SGP 0008946

HEARING EVALUATION SUPPLEMENT

EXAMINEE: _____ S.S. No. 111-05-3015 AGE 61
 EMPLOYER Georgia Pacific JOB ASSIGNMENT: _____

PREPLACEMENT	☐
PERIODIC	☐
BASELINE	☒ Yes ☐ No
PREVIOUS	☐
DATE:	
FOR WHOM:	

Pertinent Occupational History: _____

 Pertinent Medical History: _____

 Allergies: _____ Vertigo: _____
 Head Injury: _____ Running Ears: _____
 _____ Painful Ears: _____
 Ringing in Ears: _____
 Misc.: _____
 Military Service: _____ Duration: _____
 Duties: _____

APPLICANT'S EVALUATION OF HEARING STATUS

Normal ☐	Constant ☐	Onset ☐
Not Normal ☐	Variable ☐	Progression ☐
Has trouble hearing ☐	Yes ☐	In Groups ☐
	No ☐	
In Auditoria ☐	In Noisy Places ☐	
At Distance ☐	Close ☐	Telephone ☐
Radio-TV ☐	Women and Children ☐	
	Because of Ringing in Ears ☐	

IS PERSONAL PROTECTIVE EQUIPMENT WORN ☒ Yes ☐ No

EXAMINATION

Ears	R	L
Drums		
Canal		

Nose

Throat

Tuning Fork

AUDIOMETRIC EXAMINATION

Date: 2/23/77 Time: _____ Interval since last noise exposure: _____



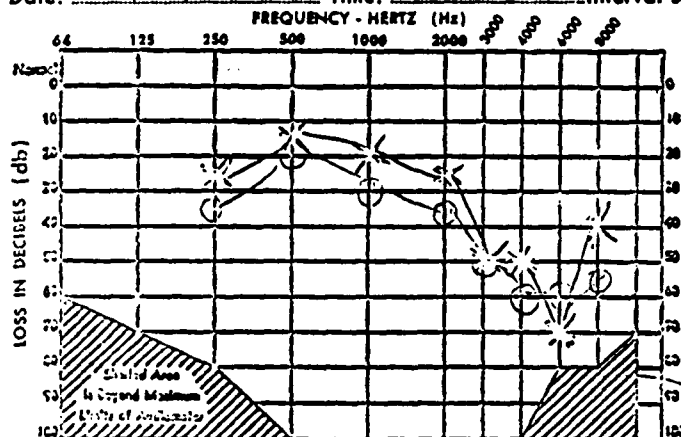

A.A.O.O. SYSTEM		
OSHA PROPOSED SYSTEM		
Right Ear	Hz	Left Ear
35	250	25
20	500	15
30	1000	20
35	2000	25
50	3000	50
60	4000	50
55	6000	70
55	8000	40
28.3	AVERAGE T.S. in db	20

AUDIOMETER
 AM. NAT'L STAND
 SPEC. (ANSI-1969)

	AIR	BONE
LEFT EAR	BLUE X	RED X
RIGHT EAR	RED O	RED O

Examinee's Signature: _____

Examiner: _____

REMARKS: bilateral hearing loss

ROBERT A. CAPUTI, M.D.
HAROLD L. GRAFF, M.D.
JOHN N. STRACHAN, M.D.

BUFFALO INDUSTRIAL MEDICAL CENTER
755 TONAWANDA STREET
BUFFALO, N. Y. 14207
TELEPHONE: 875-1514

PERIODIC HEALTH EXAMINATION REPORT

NAME: _____ DATE: 1/26/77 EMPLOYER: Georgia Pacific
Present duties (What do you do): straining job, making plastic parts
only making "joint systems" for gas turbines
Every day _____ Mts./day _____ days/wk. _____ months/yr. for 35 years.

Previous exposure: where — when — and for how long
Silica — sand foundry, mining, quarrying, ceramics
Silicates — talc, asbestos (type): mining, milling, fabrication, application, textiles, other

INQUIRY	YES	NO
1. Cough		X
2. Chest pain	X	
3. SOB at rest	X	
4. SOB on effort		X
5. Expectoration		X
6. Sleep flat h.s.		X
7. Pillows 0 - 1 - 2 - 3 -		X
8. Loss wgt./appetite		X
9. Increasing fatigue		X
10. Dysphagia		X
11. Change in bowel habit		X
12. Blood loss		X
Cough		X
Vomit		X
Bloody stool		X
Black stool		X
Urine		X
Skin		X

13. Smoking cigar/pipe/cig's no
pks./day for _____ years

PHYSICAL EXAMINATION AGE: 61 HEIGHT: _____ WEIGHT: _____

MUCOUS MEMBRANES (pigment, pallor, neoplasia)

CHEST: CONTOUR
EXPANSION
MOBILITY
DIAPHRAGMS
AUSCULTATION

HEART: Rhythm, rate, tones, murmurs, B.P.

ABDOMEN: Liver/Spleen

EXTREMITIES: Edema, clubbing, atrophies

NEUROLOGICAL

PCN

DTR

CUTANEOUS

Dermatitis
Pigmentation
Neoplasia

ADENOPATHIES

Examinee's Signature

Signature

M.D.

SGP 0008949

F.V.C. = 2202 F.E.V.₁ = 88% F.E.V.₂ = 99% F.E.V.₃ = 100%
FEF 25% - 75% 2.3 liters/sec. M. V. V. 96 liters/minute

IMPRESSION: NORMAL OBSTRUCTIVE RESTRICTIVE

ELECTROCARDIOGRAM

NO DIAGNOSTIC ABNORMALITIES

Anoxia: Q ST-T segment changes
P Pulmonale:
Right Heart Strain:
Abnormalities of rhythm:
Abnormalities of conduction:
Others:

BLOOD COUNT NORMAL ABNORMALITIES

BLOOD CHEMISTRIES

SMA 12/60: See Attached
SERUM ENZYMES:
SERUM ELECTROLYTES: Na⁺ K⁺ Mg⁺⁺
SERUM ALPHA 1, ANTI TRYPSIN
SERUM ELECTROPHORESIS: See Attached

BLOOD LEAD: MICROGRAMS %

MISCELLANEOUS:

ACHLORHYDRIA (DIAGNEX):
OCCULT BLOOD:

URINALYSIS:

ALBUMIN SUGAR URINE LEAD MICROGRAMS/LITER URINE SULPHATE RATIO %

CHEST XRAY 5257 NORMAL ABNORMAL UICC/CINCINNATI

Mild prominence of the root areas, some general increase in broncho-vascular markings throughout all lobes. No evidence of specific parenchymal disease. Lateral projection indicates that the diaphragms are smooth and sharp and the sulci are clear. No evidence of significant radiolucency. Heart shadow and bony cage are normal.

OTHER

ENVIRONMENTAL DATA: Sample type duration

ASBESTOS: Number Fibers > 5 Mu./Cucm.
OTHER:
SILICA Mgs./M³

Examinee has no subjective complaints. Ventilation studies suggest mild, moderate restrictive defect, mildly increased over the studies of 1975, but flow rates otherwise satisfactory. Chest x-ray is satisfactory. Advise examinee of minimal change with regard to ventilation study. Otherwise satisfactory. Attached audiogram indicates significant bilateral hearing loss. M.D.

SGP 0008950

BUFFALO INDUSTRIAL MEDICAL CENTER
755 TONAWANDA STREET BUFFALO, N. Y. 14207
Telephone 875-1514

HEARING EVALUATION SUPPLEMENT

PREPLACEMENT	☒
PERIODIC	☒
BASELINE	☒ Yes ☐ No
PREVIOUS	☐
DATE:	
FOR WHOM:	

EXAMINEE: _____ S.S. No.: _____ AGE 61

EMPLOYER Georgia Pacific

JOB ASSIGNMENT: _____
IS PERSONAL PROTECTIVE EQUIPMENT WORN ☒ Yes ☐ No

Pertinent Occupational History: Had skin cancer removed
leg - surg. removed
Pertinent Medical History: _____
Allergies: None
Head Injury: None Running Ears: _____
Painful Ears: _____
Ringing in Ears: _____
Misc.: _____
Military Service: _____ Duration: _____
Duties: _____

APPLICANT'S EVALUATION OF HEARING STATUS

Normal ☐ Constant ☐ Onset ☐
Not Normal ☐ Variable ☐ Progression ☐
Has trouble hearing Yes ☐ No ☐ In Groups ☐
In Auditoria ☐ In Noisy Places ☐
At Distance ☐ Close ☐ Telephone ☐
Radio-TV ☐ Women and Children ☐
Because of Ringing in Ears ☐

EXAMINATION

Ears	R	L
Drums	<u>Intact</u>	
Canal		

Nose

Throat

Tuning Fork

AUDIOMETRIC EXAMINATION

Date: 1/26/77 Time: _____ Interval since last noise exposure: _____



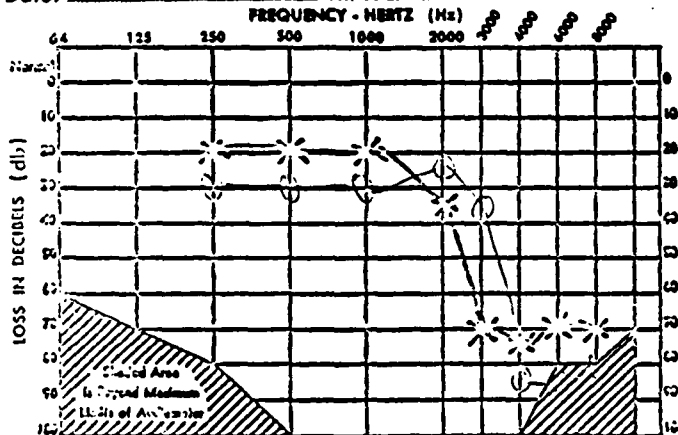

A.A.O.O. SYSTEM		
OSHA PROPOSED SYSTEM		
Right Ear	Hz	Left Ear
30	250	20
30	500	20
30	1000	20
25	2000	20
35	3000	20
85	4000	25
85	6000	40
40	8000	20
25.3	AVERAGE T.S. in db	25

AUDIOMETER
AM. NAT'L STAND
SPEC. (ANSI-1969)

AIR BONE			
LEFT EAR	BLUE	X	(X)
RIGHT EAR	RED	O	O

REMARKS

bilateral hearing loss

Examinee's Signature: _____

Examiner: D. J. Ryan

SGP 0008951



28⁴ WINDSOR DRIVE, GARDEN GROVE, ILL. 60131

COVENANT 1920-1994

POSITION THIS EDGE NEAREST CABINET

ROBERT A. CAPUTI, M.D.
HAZOLD L. GRAFF, M.D.
JOHN N. STRACHAN, M.D.

755 TONAWANDA STREET
BUFFALO, N. Y. 14207
TELEPHONE: 875-1514

PERIODIC HEALTH EXAMINATION REPORT

NAME: _____ DATE: 2/23/77 EMPLOYER: Georgia Pacific
Present duties (What do you do): _____

Every day Hrs./day days/wk. months/yr. for years.

Previous exposure: where — when — and for how long

Silica — sand foundry, mining, quarrying, ceramics

Silicates — talc, asbestos (type): mining, milling, fabrication, application, textiles, other

INQUIRY	YES	NO
1. Cough		✓
2. Chest pain		✓
3. SOB at rest		✓
4. SOB on effort		✓
5. Expectoration		✓
6. Sleep flat h.s.		
7. Pillows 0 - 1 (2) 3 -		
8. Loss wgt./appetite		✓
9. Increasing fatigue		✓
10. Dysphagia		✓
11. Change in bowel habit		✓
12. Blood loss		✓
Cough		✓
Vomit		✓
Bloody stool		✓
Black stool		✓
Urine		✓
Skin		✓

13. Smoking cigar/pipe/cig's
✓ # pks./day for 20 years

PHYSICAL EXAMINATION AGE: 46 HEIGHT: 6' WEIGHT: 225

MUCOUS MEMBRANES (pigment, pallor, neoplasia)

CHEST: CONTOUR
EXPANSION
MOBILITY
DIAPHRAGMS
AUSCULTATION

HEART: Rhythm, rate, tones, murmurs, B.P.

ABDOMEN: Liver/Spleen

EXTREMITIES: Edema, clubbing, atrophies

NEUROLOGICAL

PCN

DTR

CUTANEOUS Dermatitis
Pigmentation
Neoplasia

ADENOPATHIES

Examinee's Signature

Signature

M.D.

SGP 0008953

T.V.C. = 4450 F.E.V.₁ = 78% F.E.V.₂ = 94% F.E.V.₃ = 99%
FEF 25% - 75% 3.6 liters/sec. M.V.V. 162 liters/minute

IMPRESSION: NORMAL OBSTRUCTIVE RESTRICTIVE

ELECTROCARDIOGRAM

NO DIAGNOSTIC ABNORMALITIES

Anoxia: Q ST-T segment changes
P Pulmonale:
Right Heart Strain:
Abnormalities of rhythm:
Abnormalities of conduction:
Other:

BLOOD COUNT NORMAL ABNORMALITIES

BLOOD CHEMISTRIES

SMA 12/60: See Attached
SERUM ENZYMES:
SERUM ELECTROLYTES: Na⁺ K⁺ Mg⁺⁺
SERUM ALPHA I, ANTI TRYPSIN
SERUM ELECTROPHORESIS: See Attached

BLOOD LEAD: _____ MICROGRAMS %

MISCELLANEOUS:

ACHLORHYDRIA (DIAGNEX):
OCCULT BLOOD:

URINALYSIS:

ALBUMIN _____ SUGAR _____ URINE LEAD _____ MICROGRAMS/LITER URINE SULPHATE RATIO _____ %

CHEST XRAY 533 NORMAL ABNORMAL UICC/CINCINNATI

Moderate fibrosis of both roots. Moderate fibrosis of all lobes. Some few areas, fibrosis is already assuming fibronodular properties. Lateral projection indicates some increased PA diameter of the chest. No evidence of pleural dysplasia. Compared with #9124, taken 6/75 indicates in essence no change.

OTHER

ENVIRONMENTAL DATA: Sample type duration

ASBESTOS: Number Fibers > 5 Mu./Cucm.
OTHER:
SILICA Mgs./M³

SGP 0008954

US: SUMMARY: Ventilatory studies are entirely normal. Chest x-ray is unchanged. Audiometric examination indicates mild bilateral hearing loss probably of acoustic origin. Please advise examinee.

M.D.

BUFFALO INDUSTRIAL MEDICAL CENTER
755 TONAWANDA STREET BUFFALO, N. Y. 14207

Telephone 875-1514

HEARING EVALUATION SUPPLEMENT

EXAMINEE: _____ S.S. No.: 084-24-4603 AGE 46

EMPLOYER Georgia Pacific

JOB ASSIGNMENT: _____

PREPLACEMENT	☐
PERIODIC	☐
BASELINE	☒ Yes ☐ No
PREVIOUS	☐
DATE:	
FOR WHOM:	

Pertinent Occupational History: _____

Pertinent Medical History: _____

Allergies: _____ Vertigo: _____

Head Injury: _____ Running Ears: _____

_____ Painful Ears _____

Ringing in Ears: _____

Misc.: _____

Military Service: _____ Duration: _____

Duties: _____

APPLICANT'S EVALUATION OF HEARING STATUS

Normal	☐	Constant	☐	Onset	☐
Not Normal	☐	Variable	☐	Progression	☐
Has trouble hearing	Yes ☐ No ☐	In Groups	☐		
In Auditoria	☐	In Noisy Places	☐		
At Distance	☐	Close	☐	Telephone	☐
Radio-TV	☐	Women and Children	☐		
		Because of Ringing in Ears	☐		

IS PERSONAL PROTECTIVE EQUIPMENT WORN ☒ Yes ☐ No

EXAMINATION

Ears	R	L
Drums		
Canal		

Nose

Throat

Tuning Fork

AUDIOMETRIC EXAMINATION

Date: 2/23/77 Time: _____ Interval since last noise exposure: _____



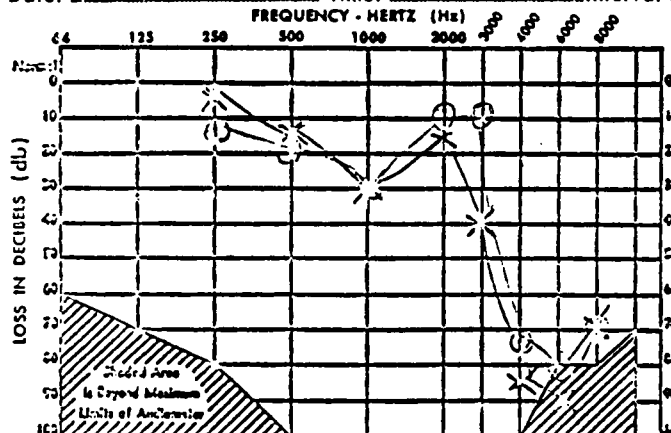

A.A.O.O. SYSTEM		
OSHA PROPOSED SYSTEM		
Right Ear	Hz	Left Ear
15	250	5
20	500	15
30	1000	30
10	2000	15
10	3000	40
25	4000	85
80	6000	90
70	8000	70
20	AVERAGE T.S. in db	20

AUDIOMETER
AM. NAT'L STAND
SPEC. (ANSI-1969)

	AIR		BONE	
LEFT EAR	BLUE	X	X	X
RIGHT EAR	RED	O	O	O

Examinee's Signature: _____

Examiner: _____

SGP 0008955

ROBERT A. CAPUTI, M.D.
HAROLD L. GRAFF, M.D.
JOHN N. STRACHAN, M.D.

755 TONAWANDA STREET
BUFFALO, N. Y. 14207
TELEPHONE: 875-1514

PERIODIC HEALTH EXAMINATION REPORT

NAME: JOHN J. J. J. DATE: 1/14/77 EMPLOYER: Georgia Pacific

Present duties (What do you do) _____

Every day Hrs./day days/wk. months/yr. for: years.

Previous exposure: where — when — and for how long

Silica — sand foundry, mining, quarrying, ceramics

Silicates — talc, asbestos (type): mining, & lining, fabrication, application, textiles, other

INQUIRY	YES	NO
1. Cough	☒	☐
2. Chest pain	☐	☒
3. SOB at rest	☐	☒
4. SOB on effort	☒	☐
5. Expectoration	☒	☐
6. Sleep flat h.s.	☐	☒
7. Pillows 0 - 1 - 2 - 3 -	☐	☒
8. Loss wgt./appetite	☐	☒
9. Increasing fatigue	☐	☒
10. Dysphagia	☐	☒
11. Change in bowel habit	☐	☒
12. Blood loss	☐	☒
Cough	☐	☒
Vomit	☐	☒
Bloody stool	☐	☒
Black stool	☐	☒
Urine	☐	☒
Skin	☐	☒

13. Smoking cigar/pipe/cig'ts
 < # pks./day for 3 Years

Seaper

PHYSICAL EXAMINATION AGE: HEIGHT: WEIGHT:

MUCOUS MEMBRANES (pigment, pallor, neoplasia)

CHEST: CONTOUR
EXPANSION
MOBILITY
DIAPHRAGMS
AUSCULTATION

HEART: Rhythm, rate, tones, murmurs, B.P.

ABDOMEN: Liver/Spleen

EXTREMITIES: Edema, clubbing, atrophies

NEUROLOGICAL PCN DTR

CUTANEOUS Dermatitis
Pigmentation ADENOPATHIES
Neoplasia

Examinee's Signature

Signature

SGP 0008957

M.D.

F.V.C. = 4200 F.E.V.₁ = 78% F.E.V.₂ = 90% F.E.V.₃ = 96%
FEF 25% - 75% 2.5 liters/sec. M. V. V. 135 liters/minute

IMPRESSION: NORMAL OBSTRUCTIVE RESTRICTIVE

ELECTROCARDIOGRAM

NO DIAGNOSTIC ABNORMALITIES

Anoxia: Q ST-T segment changes
P Pulmonale:
Right Heart Strain:
Abnormalities of rhythm:
Abnormalities of conduction:
Other:

BLOOD COUNT NORMAL ABNORMALITIES

BLOOD CHEMISTRIES

SMA 12/60: See Attached
SERUM ENZYMES:
SERUM ELECTROLYTES: Na⁺ K⁺ Mg⁺⁺
SERUM ALPHA I, ANTI TRYPSIN
SERUM ELECTROPHORESIS: See Attached

BLOOD LEAD: MICROGRAMS %

MISCELLANEOUS:

ACHLORHYDRIA (DIAGNEX):
OCULT BLOOD:

URINALYSIS:

ALBUMIN SUGAR URINE LEAD MICROGRAMS/LITER URINE SULPHATE RATIO %

CHEST XRAY ST08 NORMAL ABNORMAL UICC/CINCINNATI

Mild prominence of the root areas, some calcific densities noted on the left. Peripheral lung fields generally not remarkable. The lateral projection would suggest some increase in radiolucency behind the sternum, but this is not grossly abnormal. Heart shadow normal in size. Bony cage is normal. In essence, no change from previous film #8891, taken 10/21/75.

OTHER Chest x-ray considered satisfactory for examinee's age. Incidentally, no evidence of pleural dysplasia.

ENVIRONMENTAL DATA: Sample type duration

ASBESTOS: Number Fibers > 5 Mu./Cucm.
OTHER:
SILICA Mgs./M³

MISC. & SUMMARY: History of some shortness of breath noted. Studies include only ventilation and chest x-ray, are both noted to be satisfactory and compared favorably with the previous studies. Audiometric examination likewise satisfactory. Please advise examinee.

M.D.

SGP 0008958

BUFFALO INDUSTRIAL MEDICAL CENTER
 755 TONAWANDA STREET
 BUFFALO, N. Y. 14207
 Telephone 875-1514

HEARING EVALUATION SUPPLEMENT

PREPLACEMENT	☐
PERIODIC	☐
BASELINE	☒ Yes ☐ No
PREVIOUS	☐
DATE: _____	
FOR WHOM: _____	

EXAMINEE: _____ S.S. No.: 112-12-6442 AGE 59

EMPLOYER Georgia Pacific

JOB ASSIGNMENT: _____

IS PERSONAL PROTECTIVE EQUIPMENT WORN ☒ Yes ☐ No

Pertinent Occupational History: _____

Pertinent Medical History: _____

Allergies: _____ Vertigo: _____

Head Injury: _____ Running Ears: _____

_____ Painful Ears _____

Ringing in Ears _____

Misc. _____

Military Service _____ Duration _____

Duties _____

APPLICANT'S EVALUATION OF HEARING STATUS

Normal ☐ Constant ☐ Onset ☐

Not Normal ☐ Variable ☐ Progression ☐

Has trouble hearing Yes ☐ No ☐ In Groups ☐

In Auditoria ☐ In Noisy Places ☐

At Distance ☐ Close ☐ Telephone ☐

Radio-TV ☐ Women and Children ☐

Because of Ringing in Ears ☐

EXAMINATION

Ears	R	L
Drums		
Canal		

Nose _____

Throat _____

Tuning Fork _____

AUDIOMETRIC EXAMINATION

Date: 1/14/77 Time: _____ Interval since last noise exposure: _____



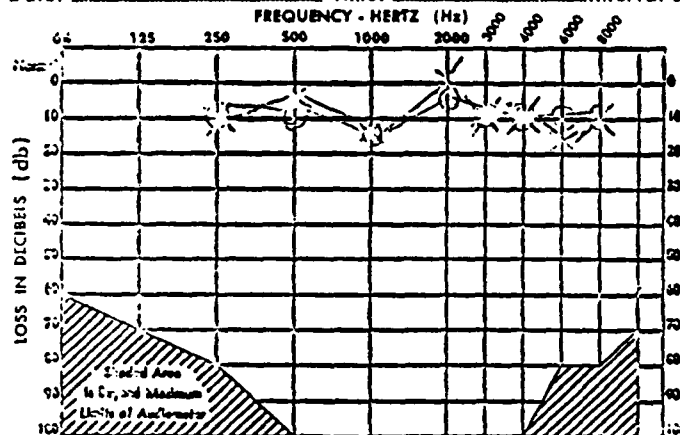

A.A.O.O. SYSTEM		
OSHA PROPOSED SYSTEM		
Right Ear	Hz	Left Ear
10	250	10
10	500	5
15	1000	15
5	2000	0
10	3000	10
10	4000	10
10	6000	15
10	8000	10
10	AVERAGE T.S. in db	6.6

AUDIOMETER
 AM. NAT'L STAND
 SPEC. (ANSI-1969)

AIR BONE			
LEFT EAR	BLUE	X	⊗
RIGHT EAR	RED	○	○

REMARKS _____

Examinee's Signature: [Signature]

Examiner: _____

SGP 0008959



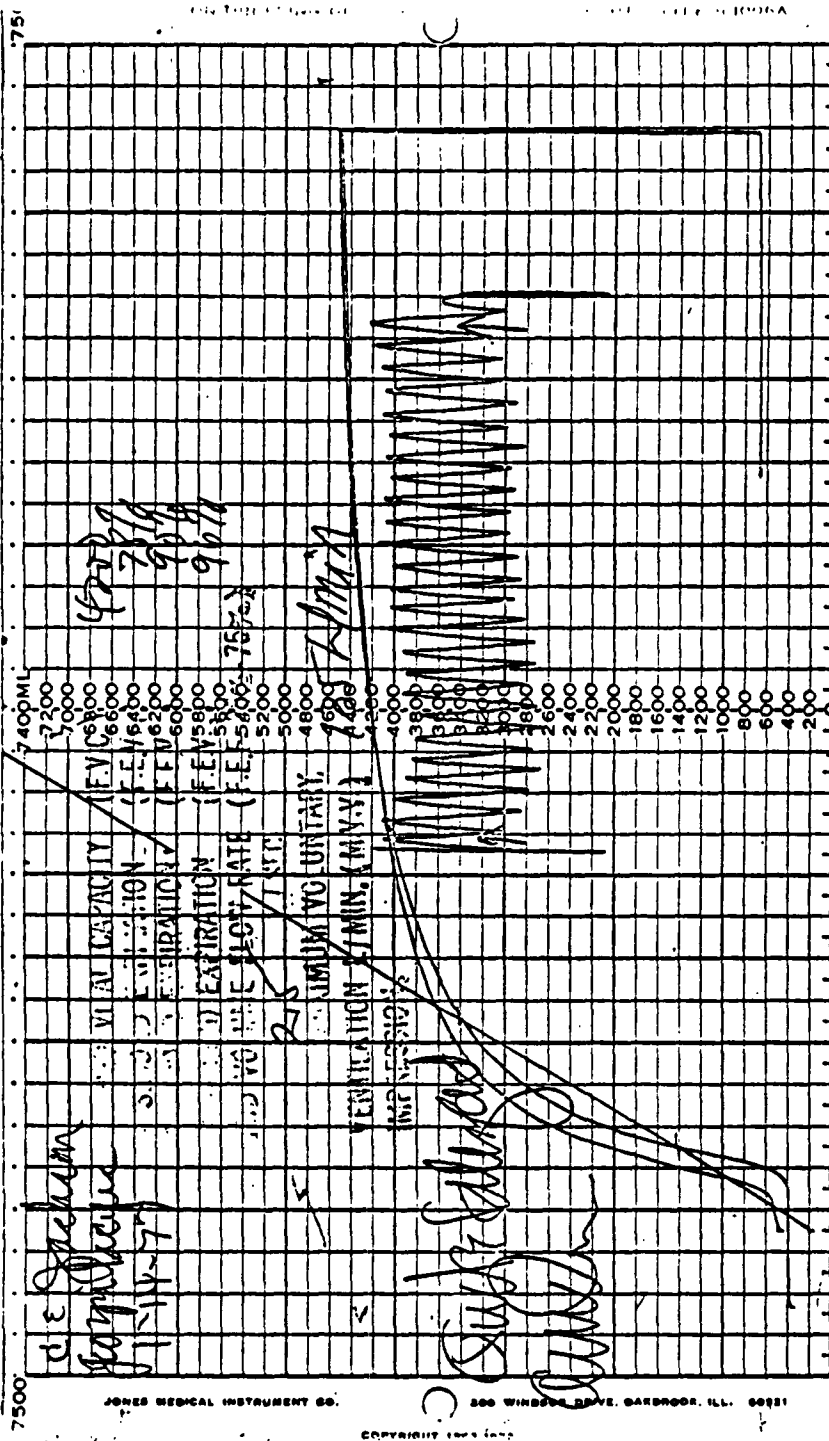

JONES MEDICAL INSTRUMENT CO. 800 WINDSOR DRIVE, GARDEN GROVE, ILL. 60131
 COPYRIGHT 1974

POSITION THIS EDGE NEAREST CABINET

MARK L. AMOUR, M.D.
ROBERT A. CAPUTI, M.D.
HAROLD L. GRAFF, M.D.
JOHN N. STRACHAN, M.D.

BUFFALO INDUSTRIAL MEDICAL CENTER
755 TONAWANDA STREET
BUFFALO, N. Y. 14207
TELEPHONE: 875-1514



PERIODIC HEALTH EXAMINATION REPORT

NAME: _____ DATE: 2.10/77 EMPLOYER: Georgia Pacific

Present duties (What do you do): _____

Every day Hrs./day days/wk. months/yr. for: years.

Previous exposure: where — when — end for how long

Silice — sand foundry, mining, quarrying, ceramics

Silicates — talc, asbestos (type): mining, milling, fabrication, application, textiles, other

INQUIRY	YES	NO
1. Cough		
2. Chest pain		<u>NO</u>
3. SOB at rest		<u>NO</u>
4. SOB on effort		<u>NO</u>
5. Expectoration		<u>/</u>
6. Sleep flat h.s.		
7. Pillows 0 - 1 - 2 - 3 -		
8. Loss wgt./appetite		<u>/</u>
9. Increasing fatigue		<u>/</u>
10. Dysphagia		<u>/</u>
11. Change in bowel habit		<u>/</u>
12. Blood loss		
Cough		<u>/</u>
Vomit		<u>/</u>
Bloody stool		<u>/</u>
Black stool		<u>/</u>
Urine		<u>/</u>
Skin		<u>/</u>

13. Smoking cigar/pipe/cig'ts
 # pks./day for years

PHYSICAL EXAMINATION AGE: 60 HEIGHT: 5'7" WEIGHT: 150

MUCOUS MEMBRANES (pigment, pallor, neoplasia)

CHEST: CONTOUR
EXPANSION
MOBILITY
DIAPHRAGMS
AUSCULTATION

HEART: Rhythm, rate, tones, murmurs, B.P.

ABDOMEN: Liver/Spleen

EXTREMITIES: Edema, clubbing, atrophies

NEUROLOGICAL

PCN

DTR

CUTANEOUS Dermatitis
Pigmentation
Neoplasia

ADENOPATHIES

Examinee's Signature

Signature

M.D.

SGP 0008961

F.V.C. = 2400

F.E.V.₁ =

77%

F.E.V.₂ =

90%

F.E.V.₃ =

85%

FEF 25% - 75%

1.2

liters/sec. M. V. V.

61.

liters/minute

IMPRESSION:

NORMAL

OBSTRUCTIVE

RESTRICTIVE

ELECTROCARDIOGRAM

NO DIAGNOSTIC ABNORMALITIES

Anoxia: Q
 P Pulmonale:
 Right Heart Strain:
 Abnormalities of rhythm:
 Abnormalities of conduction:
 Other:

ST-T segment changes

BLOOD COUNT

NORMAL

ABNORMALITIES

BLOOD CHEMISTRIES

SMA 12/60: See Attached

SERUM ENZYMES:

SERUM ELECTROLYTES: Na⁺ K⁺ Mg⁺⁺

SERUM ALPHA I, ANTI TRYPSIN

SERUM ELECTROPHORESIS: See Attached

BLOOD LEAD: MICROGRAMS %

MISCELLANEOUS:

ACHLORHYDRIA (DIAGNEX):

OCCULT BLOOD:

URINALYSIS:

A:BUMIN SUGAR URINE LEAD MICROGRAMS/LITER URINE SULPHATE RATIO %

CHEST XRAY 5346 NORMAL ABNORMAL UICC/CINCINNATI

Mild prominence of both root areas. Some increased radiability in both uppers, and in the left base. Lateral projection indicates increased radiability behind the heart and behind the sternum. Diaphragms are flat and in the lateral projection. Chest x-ray suggests pulmonary emphysema of a modest degree and in essence no change from previous film #9019 taken 10/30/75.

OTHER

ENVIRONMENTAL DATA: Sample type duration

ASBESTOS: Number Fibers > 5 Mu./Cucm.

OTHER:

SILICA Mgs./M³

Examinee has evidence of mild pulmonary emphysema, essentially unchanged by x-ray. Ventilation studies would suggest the presence of both obstructive and restrictive defect. Again essentially unchanged from the previous studies. Please advise examinee he does have pulmonary emphysema although not disabling. Incidentally, studies of the chest does not demonstrate the presence of any pleural dysplasia. Attached audiogram demonstrates moderate loss of a sensori-neural variety.

SGP 0008962

HEARING EVALUATION SUPPLEMENT

EXAMINEE: _____ S.S. No.: _____ AGE 60
 EMPLOYER Georgia Pacific JO3 ASSIGNMENT: _____

PREPLACEMENT	☐
PERIODIC	☐
BASELINE	☒ Yes ☐ No
PREVIOUS	☐
DATE: _____	
FOR WHOM: _____	

Pertinent Occupational History: _____

 Pertinent Medical History: _____

 Allergies: _____ Vertigo: _____
 Head Injury: _____ Running Ears: _____
 _____ Painful Ears: _____
 Ringing in Ears: _____
 Misc.: _____
 Military Service: _____ Duration: _____
 Duties: _____

APPLICANT'S EVALUATION OF HEARING STATUS

Normal ☐ Constant ☐ Onset ☐
 Not Normal ☐ Variable ☐ Progression ☐
 Has trouble hearing Yes ☐ No ☐ In Groups ☐
 In Auditoria ☐ In Noisy Places ☐
 At Distance ☐ Close ☐ Telephone ☐
 Radio-TV ☐ Women and Children ☐
 Because of Ringing in Ears ☐

IS PERSONAL PROTECTIVE EQUIPMENT WORN ☒ Yes ☐ No

EXAMINATION

Ears	R	L
Drums		
Canal		

Nose

Throat

Tuning Fork

AUDIOMETRIC EXAMINATION

Date: 2/10/77 Time: _____ Interval since last noise exposure: _____



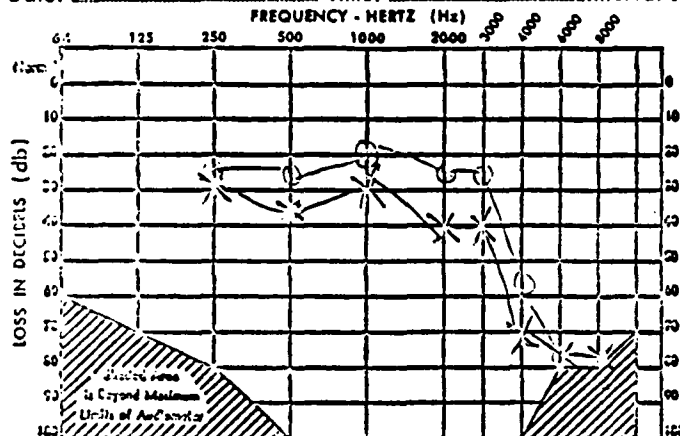

A.A.O.O. SYSTEM		
OSHA PROPOSED SYSTEM		
Right Ear	Hz	Left Ear
25	250	30
25	500	35
20	1000	30
25	2000	40
25	4000	40
55	6000	70
75	8000	75
233	AVERAGE T.S. in db	35

AUDIOMETER
 AM. NAT'L STAND
 SPEC. (ANSI-1969)

AIR BONE			
LEFT EAR	BLUE	X	⊗
RIGHT EAR	RED	○	○

Examinee's Signature: _____

Examiner: John P. Lohr

REMARKS: Isolated hearing loss
all ears

750C

ON ORDERING GRAPHS

SPECIFY 7.5 LITER TYPE JPI006A



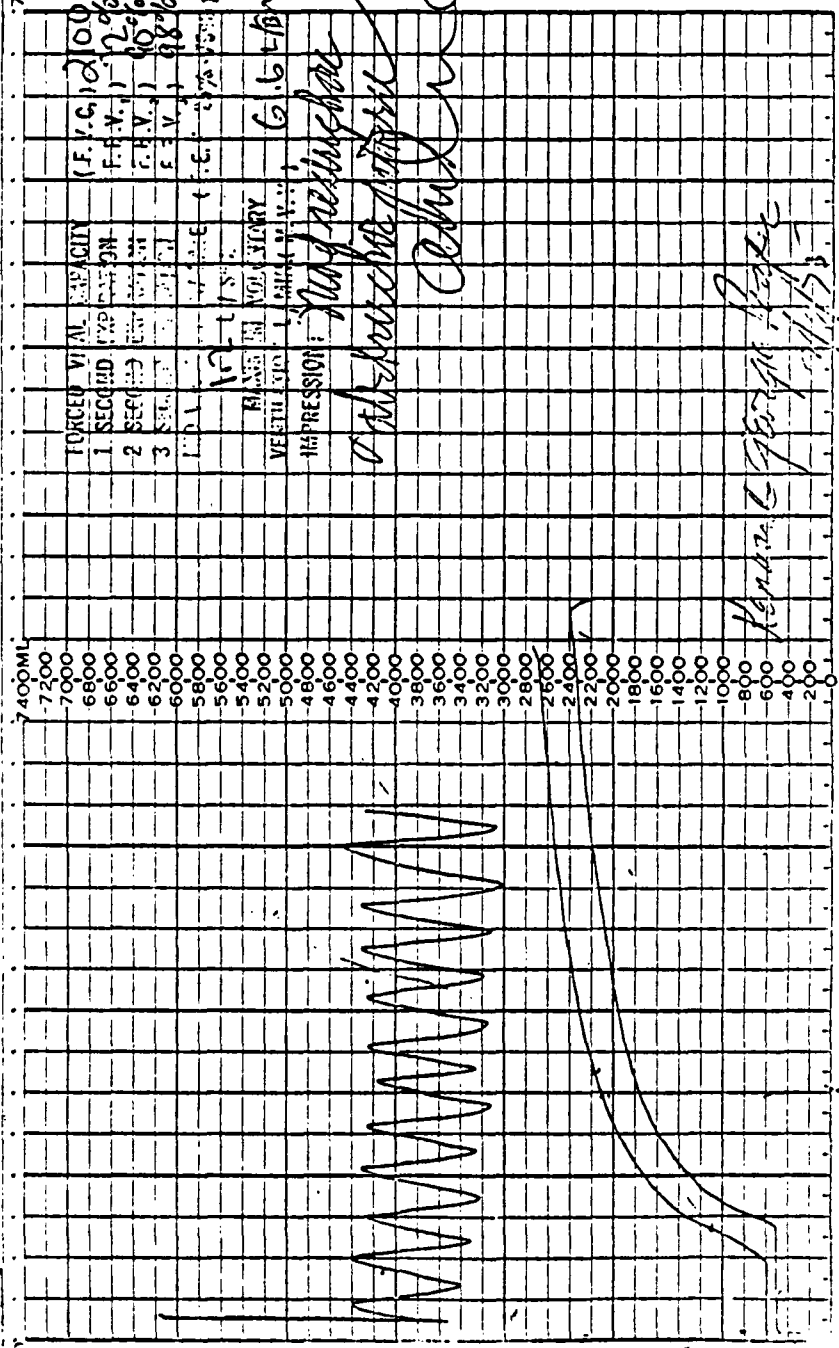

ROBERT A. CAPUTI, M.D.
HAROLD L. GRAFF, M.D.
JOHN N. STRACHAN, M.D.

BUFFALO INDUSTRIAL MEDICAL CENTER
755 TONAWANDA STREET
BUFFALO, N. Y. 14207
TELEPHONE: 875-1514

PERIODIC HEALTH EXAMINATION REPORT

NAME: _____ DATE: 2/23/77 EMPLOYER: Georgia Pacific
Present duties (What do you do): _____

Every day Hrs./day days/wk. months/yr. for: years.

Previous exposure: where — when — and for how long

Silica — sand foundry, mining, quarrying, ceramics

Silicates — talc, asbestos (type): mining, milling, fabrication, application, textiles, other

INQUIRY	YES	NO
1. Cough		☒
2. Chest pain		☒
3. SOB at rest		☒
4. SOB on effort	☒	☒
5. Expectoration		
6. Sleep flat h.s.		
7. Pillows 0 - 1 - 2 - 3 -	<u>1</u>	
8. Loss wgt./appetite		☒
9. Increasing fatigue		☒
10. Dysphagia		☒
11. Change in bowel habit		☒
12. Blood loss		☒
Cough		☒
Vomit		☒
Bloody stool		☒
Black stool		☒
Urine	☒	☒
Skin		☒

13. Smoking cigar/pipe/cig's
 1 # pks./day for 30 years

PHYSICAL EXAMINATION AGE: 49 HEIGHT: 5'10" WEIGHT: 150

MUCOUS MEMBRANES (pigment, pallor, neoplasia): _____

CHEST: CONTOUR _____

EXPANSION _____

MOBILITY _____

DIAPHRAGMS _____

AUSCULTATION _____

HEART: Rhythm, rate, tones, murmurs, B.P. _____

ABDOMEN: Liver/Spleen _____

EXTREMITIES: Edema, clubbing, atrophies _____

NEUROLOGICAL _____

PCN _____

DTR _____

CUTANEOUS

Dermatitis
Pigmentation
Neoplasia

ADENOPATHIES _____

Examinee's Signature _____

Signature _____

M.D.

SGP 0008965

F.V.C. = 3400 F.E.V.₁ = 88% F.E.V.₂ = 99% F.E.V.₃ = 100%
FEF 25% - 75% 3.5 liters/sec. M.V.V. 88 liters/minute

IMPRESSION:

NORMAL ??

OBSTRUCTIVE

RESTRICTIVE

ELECTROCARDIOGRAM

NO DIAGNOSTIC ABNORMALITIES

Anoxia: Q
P Pulmonale:
Right Heart Strain:
Abnormalities of rhythm:
Abnormalities of conduction:
Other:

ST-T segment changes

BLOOD COUNT

NORMAL

ABNORMALITIES

BLOOD CHEMISTRIES

SMA 12/60: See Attached

SERUM ENZYMES:

SERUM ELECTROLYTES: Na⁺ K⁺ Mg⁺⁺

SERUM ALPHA I, ANTI TRYPSIN

SERUM ELECTROPHORESIS: See Attached

BLOOD LEAD: MICROGRAMS %

MISCELLANEOUS:

ACHLORHYDRIA (DIAGNEX):

OCCULT BLOOD:

URINALYSIS:

ALBUMIN SUGAR URINE LEAD MICROGRAMS/LITER URINE SULPHATE RATIO %

CHEST XRAY 534 NORMAL ABNORMAL UICC/CINCINNATI

S^Lt. fibrösits of both roots. There is evidence of pleural thickening at the summit of each lung, probably as indicative of old inflammatory disease. No evidence of specific active disease however. Heart shadow, bony cage are nrml. This film compared with #9018 taken 10/75 indicates in essence no change.

OTHER

ENVIRONMENTAL DATA: Sample type duration

ASBESTOS: Number Fibers > 5 Mu./Cucm.

OTHER:

SILICA Mgs./M³

Ventilation study at this time although satisfactory, does indicate some mild reduction in the forced vital capacity and the maximum breathing capacity, as compared to the earlier study. Chest x-ray is unchanged. Audiometric examination indicates the presence of mild bilateral hearing loss. Examinee's status in general appears to be unchanged. Please advise.

M.D.

SGP 0008966

HEARING EVALUATION SUPPLEMENT

EXAMINEE: _____ S.S. No.: 103-24-3225 AGE 49

EMPLOYER Georgia Pacific

JOB ASSIGNMENT: _____

PREPLACEMENT	☐
PERIODIC	☐
BASELINE	☒ Yes ☐ No
PREVIOUS	☐
DATE: _____	
FOR WHOM: _____	

IS PERSONAL PROTECTIVE EQUIPMENT WORN ☒ Yes ☐ No

Pertinent Occupational History: _____

Pertinent Medical History: _____

Allergies: _____ Vertigo: _____

Head Injury: _____ Running Ears: _____

_____ Painful Ears: _____

Ringing in Ears: _____

Misc.: _____

Military Service: _____ Duration: _____

Duties: _____

APPLICANT'S EVALUATION OF HEARING STATUS

Normal	☐	Constant	☐	Onset	☐
Not Normal	☐	Variable	☐	Progression	☐
Has trouble hearing	Yes ☐ No ☐			In Groups	☐
In Auditoria	☐	In Noisy Places	☐		
At Distance	☐	Close	☐	Telephone	☐
Radio-TV	☐	Women and Children	☐		
Because of Ringing in Ears ☐					

EXAMINATION

Ears	R	L
Drums		
Canal		

Nose

Throat

Tuning Fork

AUDIOMETRIC EXAMINATION

Date: 2/23/77 Time: _____ Interval since last noise exposure: _____



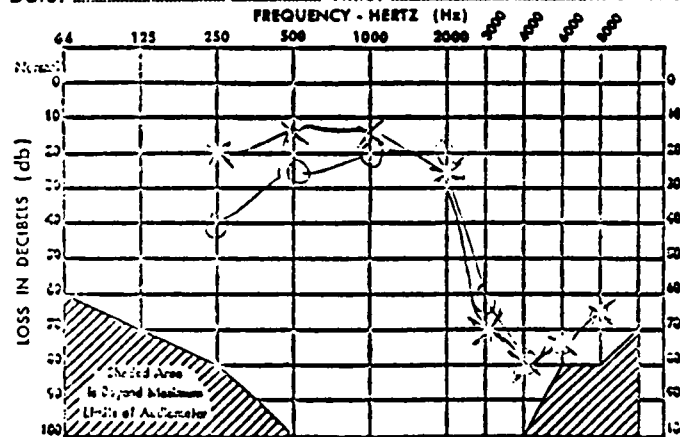

A.A.O.O. SYSTEM		
OSHA PROPOSED SYSTEM		
Right Ear	Hz	Left Ear
40	250	80
25	500	75
26	1000	45
20	2000	25
60	3000	70
80	4000	80
75	6000	75
65	8000	75
21.6	AVERAGE T.S. in db	40.3

AUDIOMETER
 AM. NAT'L STAND
 SPEC. (ANSI-1969)

		AIR	BONE
LEFT EAR	BLUE	X	⊗
RIGHT EAR	RED	○	○

Examinee's Signature: _____

Examiner: _____

REMARKS: *Heard in left ear only during loss*
Amber

7500

ON ORDERING GRAPHS

SPECIFY 7.5 LITER TYPE JH000A



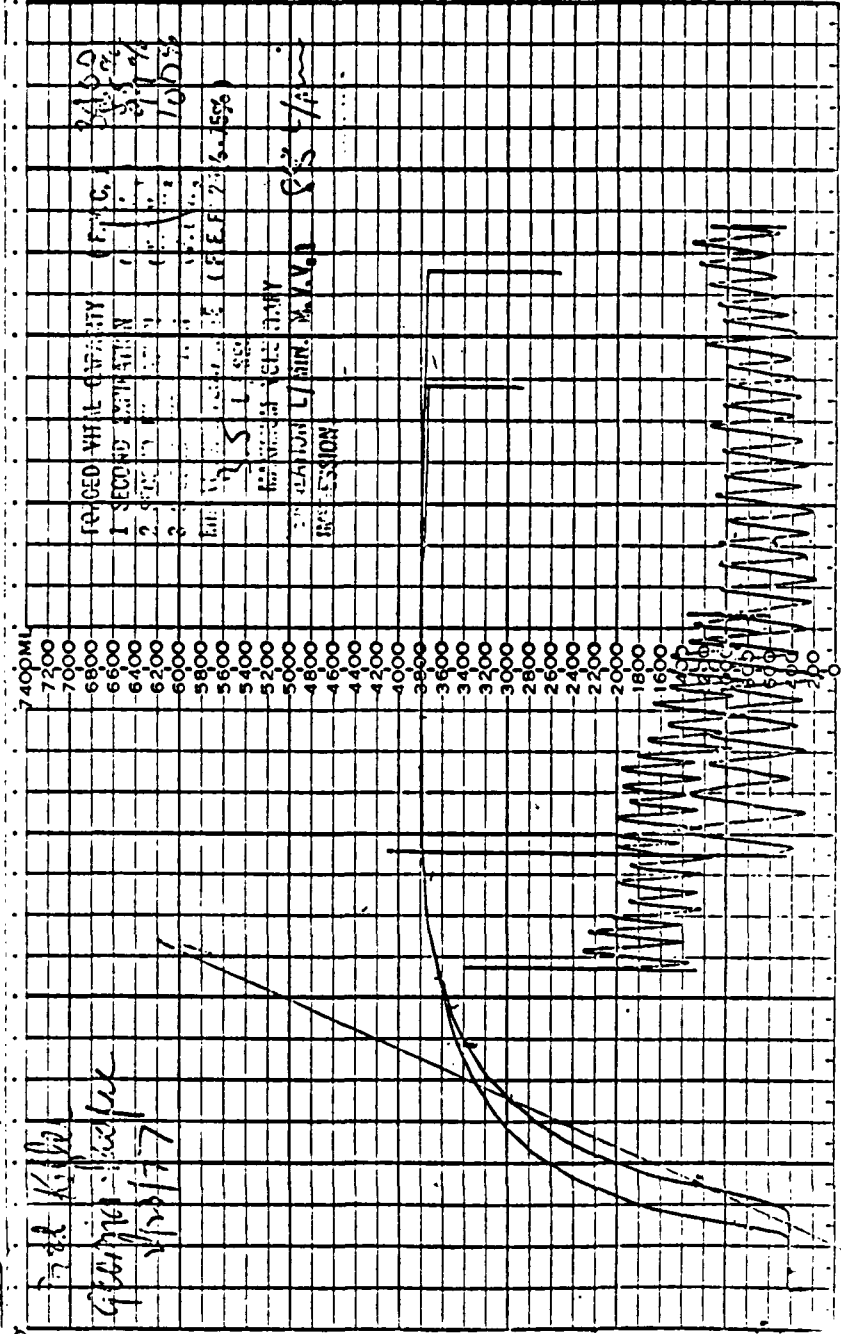

ON THE FIRST NEAREST CURVE

ROBERT A. CAPUTI, M.D.
HAROLD L. GRAFF, M.D.
JOHN N. STRACHAN, M.D.

JOHN F. KENNEDY MEDICAL CENTER
755 TONAWANDA STREET
BUFFALO, N. Y. 14207
TELEPHONE: 875-1514
PERIODIC HEALTH EXAMINATION REPORT

NAME: _____ DATE: 1/14/77 EMPLOYER: Georgia Pacific

Present duties (What do you do): _____

Every day Hrs./day days/wk. months/yr. for years.

Previous exposure: where — when — and for how long

Silica — sand foundry, mining, quarrying, ceramics

Silicates — talc, asbestos (type): mining, milling, fabrication, application, textiles, other

INQUIRY	YES	NO
1. Cough		☒
2. Chest pain		☒
3. SOB at rest		☒
4. SOB on effort		☒
5. Expectoration		
6. Sleep flat h.s.		
7. Pillows 0 (1) 2 - 3 -		☒
8. Loss wgt./appetite		☒
9. Increasing fatigue		☒
10. Dysphagia		☒
11. Change in bowel habit		☒
12. Blood loss		☒
Cough		
Vomit		
Bloody stool		
Black stool		
Urine		
Skin		

See above

13. Smoking cigar/pipe/cig'ts
pks./day for years

PHYSICAL EXAMINATION AGE: HEIGHT: WEIGHT:

MUCOUS MEMBRANES (pigment, pallor, neoplasia)

CHEST: CONTOUR
EXPANSION
MOBILITY
DIAPHRAGMS
AUSCULTATION

HEART: Rhythm, rate, tones, murmurs, B.P.

ABDOMEN: Liver/Spleen

EXTREMITIES: Edema, clubbing, atrophies

NEUROLOGICAL PCN DTR

CUTANEOUS Dermatitis
Pigmentation
Neoplasia
ADENOPATHIES

Examinee's Signature

Signature

Robert F. Kooch

M.D.

SGP 0008969

F.V.C. = 4600 F.E.V.₁ = 80% F.E.V.₂ = 95% F.E.V.₃ = 98%
FEF 25% - 75% 4.0 liters/sec. M. V. V. 126 liters/minute 1

IMPRESSION:

NORMAL

OBSTRUCTIVE

RESTRICTIVE

ELECTROCARDIOGRAM

NO DIAGNOSTIC ABNORMALITIES

Anoxia: Q ST-T segment changes
P Pulmonale:
Right Heart Strain:
Abnormalities of rhythm:
Abnormalities of conduction:
Other:

BLOOD COUNT

NORMAL

ABNORMALITIES

BLOOD CHEMISTRIES

SMA 12/60: See Attached

SERUM ENZYMES:

SERUM ELECTROLYTES: Na⁺ K⁺ Mg⁺⁺

SERUM ALPHA I, ANTI TRYPSIN

SERUM ELECTROPHORESIS: See Attached

BLOOD LEAD: MICROGRAMS %

MISCELLANEOUS:

ACHLORHYDRIA (DIAGNEX):

OCCULT BLOOD:

URINALYSIS:

ALBUMIN SUGAR URINE LEAD MICROGRAMS/LITER URINE SULPHATE RATIO %

CHEST XRAY 5102 NORMAL ABNORMAL UICC/CINCINNATI

Mild prominence of the root areas, minimal increase in bronchovascular markings over the lower halves of both lung fields. Trachea in midline. Lateral projection does not demonstrate flattening of the diaphragms. Heart shadow has some broadening in the region of the thoracic aorta. The bony cage is not remarkable. No evidence of pleural dysplasia noted.

OTHER Chest x-ray is considered to be satisfactory for examinee's age and compared with #8890, taken 10/21/75, in essence, no change.

ENVIRONMENTAL DATA: Sample type duration

ASBESTOS: Number Fibers > 5 Mu./Cucm.

OTHER:

SILICA Mgs./M³

MISC. & SUMMARY: Ventilation studies, chest x-ray are both satisfactory and essentially unaltered. Audiometric examination is satisfactory. Please note, no other studies done.

  M.D.

SGP 0008970

BUFFALO INDUSTRIAL MEDICAL CENTER
 755 TONAWANDA STREET
 BUFFALO, N. Y. 14207
 Telephone 875-1514

HEARING EVALUATION SUPPLEMENT

EXAMINEE: _____ S.S. No.: _____ AGE 60

EMPLOYER Georgia Pacific JOB ASSIGNMENT: _____

PREPLACEMENT	☐
PERIODIC	☐
BASELINE	☒ Yes ☐ No
PREVIOUS	☐
DATE: _____	
FOR WHOM: _____	

Pertinent Occupational History: _____

Pertinent Medical History: _____

Allergies: _____ Vertigo: _____

Head Injury: _____ Running Ears: _____

Painful Ears: _____

Ringing in Ears: _____

Misc.: _____

Military Service: _____ Duration: _____

Duties: _____

APPLICANT'S EVALUATION OF HEARING STATUS

Normal ☐	Constant ☐	Onset ☐
Not Normal ☐	Variable ☐	Progression ☐
Has trouble hearing ☐	Yes ☐ No ☐	In Groups ☐
In Auditoria ☐	In Noisy Places ☐	
At Distance ☐	Close ☐	Telephone ☐
Radio-TV ☐	Women and Children ☐	
Because of Ringing in Ears ☐		

IS PERSONAL PROTECTIVE EQUIPMENT WORN ☐ Yes ☐ No

EXAMINATION

Ears	R	L
Drums		
Canal		

Nose

Throat

Tuning Fork

AUDIOMETRIC EXAMINATION

Date: 1/14/77 Time: _____ Interval since last noise exposure: _____



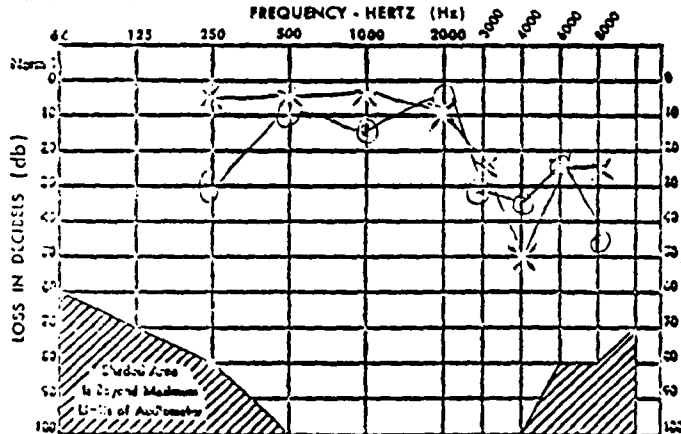

A.A.O.O. SYSTEM		
OSHA PROPOSED SYSTEM		
Right Ear	Hz	Left Ear
30	250	30
15	500	15
15	1000	15
30	2000	30
35	3000	35
25	4000	25
45	6000	45
45	8000	45
15	AVERAGE T.S. in db	15

AUDIOMETER
 AM. NAT'L STAND
 SPEC. (ANSI-1969)

AIR BONE			
LEFT EAR	BLUE	X	⊗
RIGHT EAR	RED	○	⊙

Examinee's Signature: [Signature]

Examiner: [Signature]

REMARKS: _____

SGP 0008971

SPECIFY 7.5 LITER, TYPE JPI006A



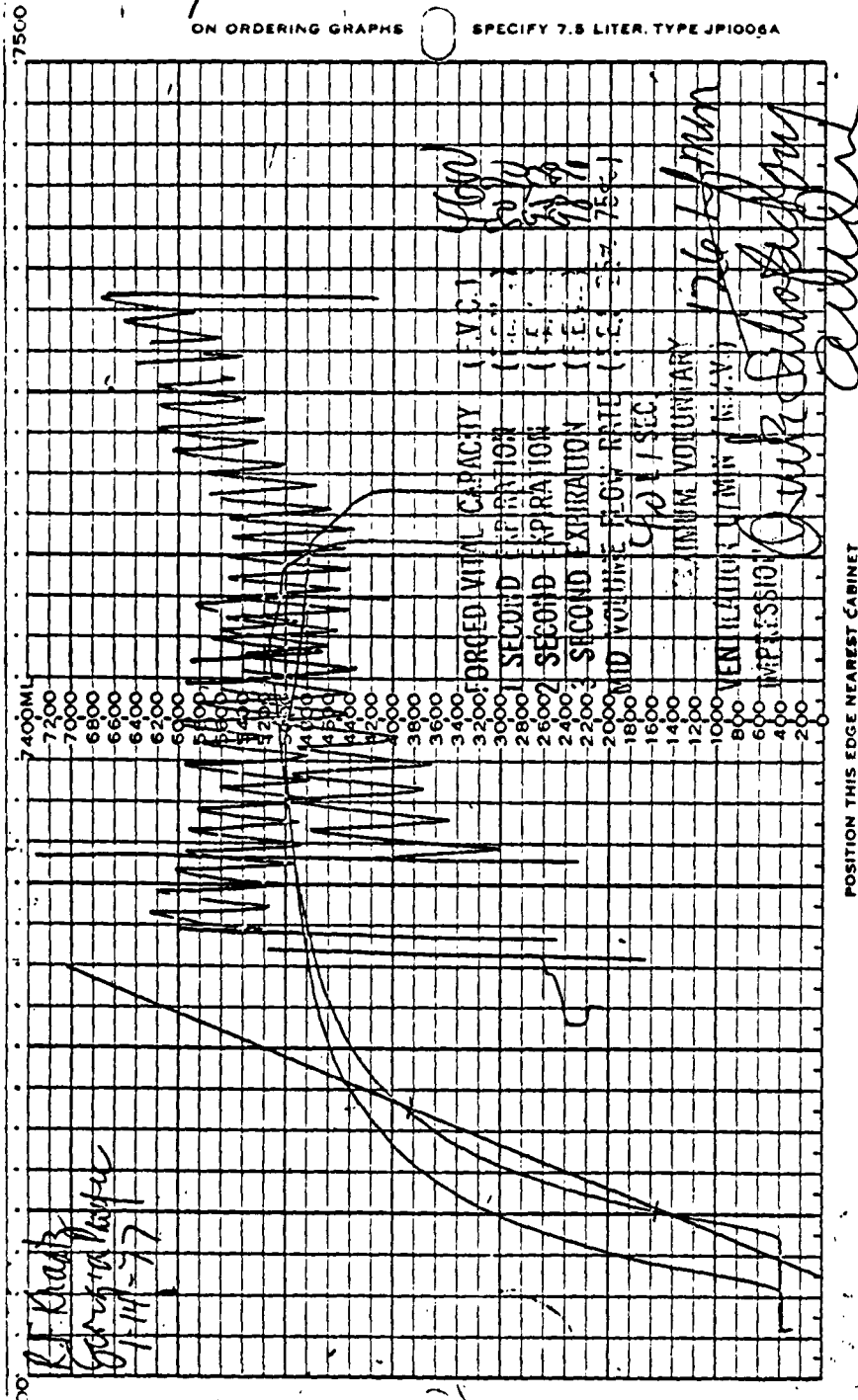

ROBERT A. AMOUR, M.D.
ROBERT A. CAPUTI, M.D.
HOWARD L. GRAFF, M.D.
JOHN N. STRACHAN, M.D.

BUFFALO INDUSTRIAL HYGIENE CENTER
755 TONAWANDA STREET
BUFFALO, N. Y. 14207
TELEPHONE: 875-1514

PERIODIC HEALTH EXAMINATION REPORT

NAME: _____ DATE: 2/10/77 EMPLOYER: Georgia Pacific

Present duties (What do you do): _____

Every day Hrs./day days/wk. months/yr. for: years.

Previous exposure: where — when — and for how long

Silica — sand foundry, mining, quarrying, ceramics

Silicates — talc, asbestos (type): mining, milling, fabrication, application, textiles, other

INQUIRY	YES	NO
1. Cough		✓
2. Chest pain		✓
3. SOB at rest		✓
4. SOB on effort		✓
5. Expectoration		
6. Sleep flat h.s.	✓	
7. Pillows 0 - 1 - 2 - 3 -	1	
8. Loss wgt./appetite		✓
9. Increasing fatigue		✓
10. Dysphagia		✓
11. Change in bowel habit		
12. Blood loss		✓
Cough		✓
Vomit		✓
Bleedy stool		✓
Black stool		✓
Urine		✓
Skin		✓

13. Smoking cigar/pipe/cig's
1/2 # pks./day for 30 years

PHYSICAL EXAMINATION AGE: 49 HEIGHT: 5'8" WEIGHT: 175

MUCOUS MEMBRANES (pigment, pallor, neoplasia)

CHEST: CONTOUR
EXPANSION
MOBILITY
DIAPHRAGMS
AUSCULTATION

HEART: Rhythm, rate, tones, murmurs, B.P.

ABDOMEN: Liver/Spleen

EXTREMITIES: Edema, clubbing, atrophies

NEUROLOGICAL

PCN

DTR

CUTANEOUS

Dermatitis
Pigmentation
Neoplasia

ADENOPATHIES

Examinee's Signature

Signature



M.D.

SGP 0008973

F.V.C. = 4550

F. E. V.₁ = 99%

F. E. V.₂ = 100%

F. E. V.₃ = 100%

FEF 25% - 75%

6.0

liters/sec. M. V. V.

144

liters/minute

IMPRESSION:

NORMAL

OBSTRUCTIVE

RESTRICTIVE

ELECTROCARDIOGRAM

NO DIAGNOSTIC ABNORMALITIES

Anoxia: Q
P Pulmonale:
Right Heart Strain:
Abnormalities of rhythm:
Abnormalities of conduction:
Other:

ST-T segment changes

BLOOD COUNT

NORMAL

ABNORMALITIES

BLOOD CHEMISTRIES

SMA 12/60: See Attached

SERUM ENZYMES:

SERUM ELECTROLYTES: Na⁺ K⁺ Mg⁺⁺

SERUM ALPHA I, ANTI TRYPSIN

SERUM ELECTROPHORESIS: See Attached

BLOOD LEAD: MICROGRAMS %

MISCELLANEOUS:

ACHLORHYDRIA (DIAGNEX):

OCCULT BLOOD:

URINALYSIS:

ALBUMIN SUGAR URINE LEAD MICROGRAMS/LITER URINE SULPHATE RATIO %

CHEST XRAY. 5347 NORMAL ABNORMAL UICC/CINCINNATI

Mild prominence of the root areas. Peripheral lung fields generally not remarkable. Trachea is in midline. Diaphragms are smooth and all sulci are clear. There is some very equivocal evidence of pleural dysplasia along the left parietal border. It is not marked. Heart shadow, bony cage are normal. Chest x-ray should be considered satisfactory.

OTHER

ENVIRONMENTAL DATA: Sample type duration

ASBESTOS: Number Fibers > 5 Mu./Cucm.

OTHER:

SILICA Mgs./M³

Notes: In view of the chest x-ray and ventilation studies appear to be satisfactory. Please advise. Antrometric study done at this time is quite satisfactory.

M.D.

SGP 0008974

BUFFALO INDUSTRIAL MEDICAL CENTER
 755 TONAWANDA STREET
 BUFFALO, N. Y. 14207
 Telephone 875-1514

HEARING EVALUATION SUPPLEMENT

EXAMINEE: _____ S.S. No. 129-20-4666 AGE 49

EMPLOYER Georgia Pacific

JOB ASSIGNMENT: _____

PREPLACEMENT	☐
PERIODIC	☐
BASELINE	☒ Yes ☐ No
PREVIOUS	☐
DATE:	
FOR WHOM:	

IS PERSONAL PROTECTIVE EQUIPMENT WORN ☒ Yes ☐ No

Pertinent Occupational History: _____

Pertinent Medical History: _____

Allergies: _____ Vertigo: _____

Head Injury: _____ Running Ears: _____

Painful Ears: _____

Ringing in Ears: _____

Misc.: _____

Military Service: _____ Duration: _____

Duties: _____

APPLICANT'S EVALUATION OF HEARING STATUS

Normal	☐	Constant	☐	Onset	☐
Not Normal	☐	Variable	☐	Progression	☐
Has trouble hearing	Yes ☐ No ☐	In Groups	☐		
In Auditoria	☐	In Noisy Places	☐		
At Distance	☐	Close	☐	Telephone	☐
Radio-TV	☐	Women and Children	☐		
		Because of Ringing in Ears	☐		

EXAMINATION

Ears	R	L
Drums		
Canal		

Nose

Throat

Tuning Fork

AUDIOMETRIC EXAMINATION

Date: 2.10.77 Time: _____ Interval since last noise exposure: _____



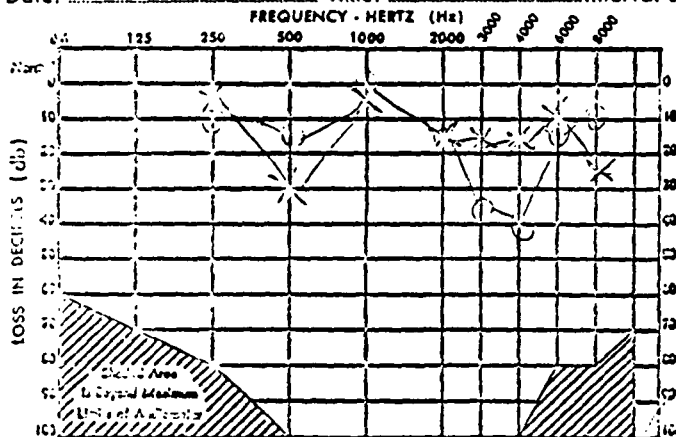

A.A.O.O. SYSTEM		
OSHA PROPOSED SYSTEM		
Right Ear	Hz	Left Ear
10	250	5
15	500	30
0	1000	5
15	2000	15
35	3000	15
40	4000	15
15	6000	10
10	8000	25
10	AVERAGE T.S. in db	16.6

AUDIOMETER
 AM. NAT'L STAND
 SPEC. (ANSI-1969)

AIR CONE			
LEFT EAR	BLUE	X	⊗
RIGHT EAR	RED	○	○

REMARKS

Examinee's Signature: _____

Examiner: _____

John G. Glick

SGP 0008975



200 WINDSOR DRIVE, OAKBROOK, ILL. 60521

COPYRIGHT 1963 1973

Gervin, Matthew
7/9/57
MR A. SETHARD

ROBERT A. CAPUTI, M.D.
HAROLD L. GRAFF, M.D.
JOHN N. STRACHAN, M.D.

755 TONAWANDA STREET
BUFFALO, N. Y. 14207
TELEPHONE: 875-1514

PERIODIC HEALTH EXAMINATION REPORT

NAME: _____ DATE: 2/23/77 EMPLOYER: Georgia Pacific
Present duties (What do you do): _____

Every day Hrs./day days/wk. months/yr. for: years.

Previous exposure: where — when — and for how long

Silica — sand foundry, mining, quarrying, ceramics

Silicates — talc, asbestos (type): mining, milling, fabrication, application, textiles, other

INQUIRY	YES	NO
1. Cough		NO
2. Chest pain		NO
3. SOB at rest		NO
4. SOB on effort		NO
5. Expectoration		NO
6. Sleep flat h.s.		NO
7. Pillows 0 - 1 - 2 - 3 -		NO
8. Loss wgt./appetite		NO
9. Increasing fatigue		NO
10. Dysphagia		NO
11. Change in bowel habit		NO
12. Blood loss		NO
Cough		
Vomit		
Bloody stool		
Black stool		
Urine		
Skin		

13. Smoking cigar/pipe/cig's
 # pks./day for years

PHYSICAL EXAMINATION AGE: 50 HEIGHT: 5'11" WEIGHT: 235

MUCOUS MEMBRANES (pigment, pallor, neoplasia)

CHEST: CONTOUR
EXPANSION
MOBILITY
DIAPHRAGMS
AUSCULTATION

HEART: Rhythm, rate, tones, murmurs, B.P.

ABDOMEN: Liver/Spleen

EXTREMITIES: Edema, clubbing, atrophies

NEUROLOGICAL

PCN

DTR

CUTANEOUS

Dermatitis
Pigmentation
Neoplasia

ADENOPATHIES

Examinee's Signature

Signature

M.D.

SGP 0008977

F.V.C. = 3400 F.E.V.₁ = 87% F.E.V.₂ = 94% F.E.V.₃ = 98%
FEF 25% - 75% 2.5 liters/sec. M. V. V. 115 liters/minute

IMPRESSION:

NORMAL

OBSTRUCTIVE

RESTRICTIVE

ELECTROCARDIOGRAM

NO DIAGNOSTIC ABNORMALITIES

Anoxia: Q
P Pulmonale:
Right Heart Strain:
Abnormalities of rhythm:
Abnormalities of conduction:
Other:

ST-T segment changes

BLOOD COUNT

NORMAL

ABNORMALITIES

BLOOD CHEMISTRIES

SMA 12/60: See Attached

SERUM ENZYMES:

SERUM ELECTROLYTES: Na⁺ K⁺ Mg⁺⁺

SERUM ALPHA I, ANTI TRYPSIN

SERUM ELECTROPHORESIS: See Attached

BLOOD LEAD: _____ MICROGRAMS %

MISCELLANEOUS:

ACHLORHYDRIA (DIAGNEX):

OCCULT BLOOD:

URINALYSIS:

ALBUMIN _____ SUGAR _____

URINE LEAD _____ MICROGRAMS/LITER

URINE SULPHATE RATIO _____ %

CHEST XRAY 5376 NORMAL

ABNORMAL

UICC/CINCINNATI

Moderate fibrosis of both roots and all lobes. Some few areas, fibrosis is beginning to exhibit fibronodular characteristics which is generally reflecting examinee's body build. Heart shadow, bony cage are nrml. Very minimal increase in peripheral fibrosis as compared to previous film #9125, taken 11/6/75.

OTHER

ENVIRONMENTAL DATA: Sample type duration

ASBESTOS: Number Fibers > 5 Mu./Cucm.

OTHER:

SILICA Mgs./M³

FINAL SUMMARY:

Ventilation study quite satisfactory, in fact somewhat improved over the study of 12/75. Chest x-ray generally not remarkable. No evidence of pleural dysplasia, which would suggest any asbestos exposure. Please advise examinee.

M.D.

SGP 0008978

HEARING EVALUATION SUPPLEMENT

EXAMINEE: _____ S.S. No. 106-20-2676 AGE 50

EMPLOYER Georgia Pacific

JOB ASSIGNMENT: _____

PREPLACEMENT	☐
PERIODIC	☐
BASELINE	☒ Yes ☐ No
PREVIOUS	☐
DATE:	
FOR WHOM:	

Pertinent Occupational History: _____

Pertinent Medical History: _____

Allergies: _____ Vertigo: _____

Head Injury: _____ Running Ears: _____

Painful Ears: _____

Ringing in Ears: _____

Misc.: _____

Military Service: _____ Duration: _____

Duties: _____

APPLICANT'S EVALUATION OF HEARING STATUS

Normal	☐	Constant	☐	Onset	☐
Not Normal	☐	Variable	☐	Progression	☐
Has trouble hearing	☐ Yes ☐ No	In Groups	☐		
In Auditoria	☐	In Noisy Places	☐		
At Distance	☐	Close	☐	Telephone	☐
Radio-TV	☐	Women and Children	☐		
		Because of Ringing in Ears	☐		

IS PERSONAL PROTECTIVE EQUIPMENT WORN ☒ Yes ☐ No

EXAMINATION

Ears	R	L
Drums		
Canal		

Nose

Throat

Tuning Fork

Audiometric Examination

Date: 2/23/77 Time: _____ Interval since last noise exposure: _____



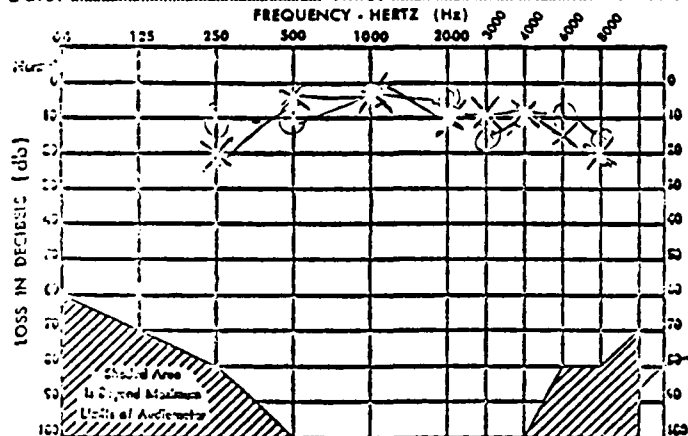

A.A.O.O. SYSTEM		
OSHA PROPOSED SYSTEM		
Right Ear	Hz	Left Ear
10	250	20
10	500	5
5	1000	5
5	2000	10
15	3000	10
10	4000	10
10	6000	15
15	8000	20
6.6	AVERAGE	6.6
	T.S. in db	

AUDIOMETER
 AM, NAT'L STAND
 SPEC. (ANSI-1969)

	AIR	BONE
LEFT EAR	BLUE	X
RIGHT EAR	RED	O

REMARKS: _____

Examinee's Signature: _____

Examiner: _____

ROBERT A. CAPUTI, M.D.
HAROLD L. GRAFF, M.D.
JOHN N. STRACHAN, M.D.

COYNE MEDICAL CENTER
755 TONAWANDA STREET
BUFFALO, N. Y. 14207
TELEPHONE: 875-1514

PERIODIC HEALTH EXAMINATION REPORT

NAME: _____ DATE: 2/10/77 EMPLOYER: Georgia Pacific
Present duties (What do you do): _____

Every day Hrs./day days/wk. months/yr. for years.

Previous exposure: where — when — and for how long

Silica — sand foundry, mining, quarrying, ceramics

Silicates — talc, asbestos (type): mining, milling, fabrication, application, textiles, other

INQUIRY	YES	NO
1. Cough	☒	☐
2. Chest pain	☐	☒
3. SOB at rest	☐	☒
4. SOB on effort	☐	☒
5. Expectoration	☐	☒
6. Sleep Rest h.s.	☐	☒
7. Pillows 0 - 1 - 2 - 3 -	☒	☐
8. Loss wgt./appetite	☐	☒
9. Increasing fatigue	☐	☒
10. Dysphagia	☐	☒
11. Change in bowel habit	☐	☒
12. Blood loss	☐	☒
Cough	☐	☒
Vomit	☐	☒
Bloody stool	☐	☒
Black stool	☐	☒
Urine	☐	☒
Skin	☐	☒

13. Smoking cigar/pipe/cig's
128 # pkts/day for 45 years

PHYSICAL EXAMINATION AGE: 62 HEIGHT: 5'7" WEIGHT: 170
MUCOUS MEMBRANES (pigment, pallor, neoplasia)

CHEST: CONTOUR
EXPANSION
MOBILITY
DIAPHRAGMS
AUSCULTATION

HEART: Rhythm, rate, tones, murmurs, B.P.

ABDOMEN: Liver/Spleen

EXTREMITIES: Edema, clubbing, atrophies

NEUROLOGICAL

PCN

DTR

CUTANEOUS Dermatitis
Pigmentation
Neoplasia

ADENOPATHIES

Examinee's Signature

Signature

M.D.

SGP 0008981

F.V.C. = 2800

F. E. V.₁ = 80F. E. V.₂ = 93F. E. V.₃ = 99

FEF 25% - 75%

2.2

liters/sec. M. V. V.

122

liters/minute

IMPRESSION:

NORMAL

OBSTRUCTIVE

RESTRICTIVE

(mild)

ELECTROCARDIOGRAM

NO DIAGNOSTIC ABNORMALITIES

Anoxia: Q

ST-T segment changes

P Pulmonale:

Right Heart Strain:

Abnormalities of rhythm:

Abnormalities of conduction:

Other:

BLOOD COUNT

NORMAL

ABNORMALITIES

BLOOD CHEMISTRIES

SMA 12/60: See Attached

SERUM ENZYMES:

SERUM ELECTROLYTES: Na⁺ K⁺ Mg⁺⁺

SERUM ALPHA I, ANTI TRYPSIN

SERUM ELECTROPHORESIS: See Attached

BLOOD LEAD: MICROGRAMS %

MISCELLANEOUS:

ACHLORHYDRIA (DIAGNEX):

OCCULT BLOOD:

URINALYSIS:

ALBUMIN SUGAR

URINE LEAD MICROGRAMS/LITER

URINE SULPHATE RATIO %

CHEST XRAY 5344 NORMAL

ABNORMAL

UICC/CINCINNATI

Mild fibrosis of both roots. Moderate fibrosis of all lobes. Multiple small calcific densities in each. Some evidence of pleural thickening at the summit of each lung. Heart shadow although rather full, is not abnormally so. Later projection demonstrates a distinct increase in the PA diameter of the chest w/ some flattening of the diaphragm. Impression that early pulmonary disability probably due to emphysema. This correlates with minimal restrictive disease as demonstrated in the ventilation study.

ENVIRONMENTAL DATA: Sample type duration

ASBESTOS: Number Fibers > 5 Mu./Cucm.

OTHER:

SILICA Mgs./M³

Examinee probably has very mild pulmonary difficulty, probably as indicated by the early onset of pulmonary emphysema. This film compared with #0010, taken 10/30/75 indicates some mild increase in peripheral fibrosis and more importantly some changes in the heart shadow size and in its configuration. Examinee should be advised of these changes and directed to consult with his personal physician. Overall pulmonary function appears to be unchanged. M.D.

SGP 0008982

BUFFALO INDUSTRIAL MEDICAL CENTER
 755 TONAWANDA STREET
 BUFFALO, N. Y. 14207
 Telephone 875-1514

HEARING EVALUATION SUPPLEMENT

EXAMINEE: _____ S.S. No. 095-03-1151 AGE _____

EMPLOYER Georgia Pacific

JOB ASSIGNMENT: _____

PREPLACEMENT	☐
PERIODIC	☐
BASELINE	☒ Yes ☐ No
PREVIOUS	☐
DATE: _____	
FOR WHOM: _____	

IS PERSONAL PROTECTIVE EQUIPMENT WORN ☒ Yes ☐ No

EXAMINATION

Ears	R	L
Drums		
Condi		

Nose

Throat

Tuning Fork

Pertinent Occupational History: _____

Pertinent Medical History: _____

Allergies: _____ Vertigo: _____

Head Injury: _____ Running Ears: _____

Painful Ears: _____

Ringing in Ears: _____

Misc.: _____

Military Service: _____ Duration: _____

Duties: _____

APPLICANT'S EVALUATION OF HEARING STATUS

Normal ☐ Constant ☐ Onset ☐

Not Normal ☐ Variable ☐ Progression ☐

Has trouble hearing Yes ☐ No ☐ In Groups ☐

In Auditoria ☐ In Noisy Places ☐

At Distance ☐ Close ☐ Telephone ☐

Radio-TV ☐ Women and Children ☐

Because of Ringing in Ears ☐

AUDIOMETRIC EXAMINATION

Date: 2/10/77 Time: _____ Interval since last noise exposure: _____



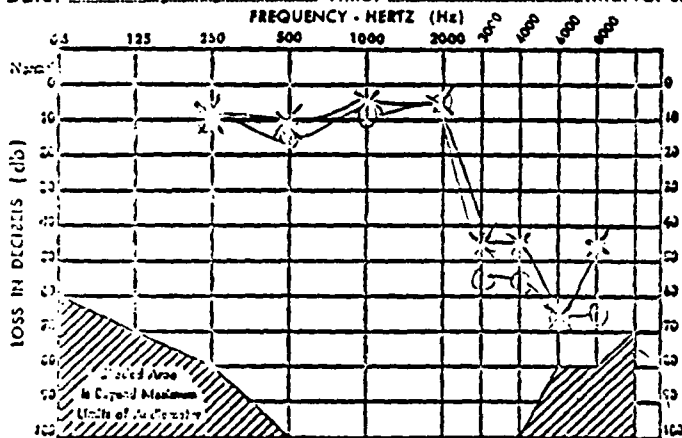

A.A.O.O. SYSTEM		
OSHA PROPOSED SYSTEM		
Right Ear	Fz	Left Ear
10	250	10
15	500	10
10	1000	5
5	2000	5
5.5	3000	4.5
5.5	4000	4.5
6.5	6000	6.5
6.5	8000	4.5
10	AVERAGE T.S. in db	6.6

AUDIOMETER
 AM. NAT'L STAND
 SPEC. (ANSI-1969)

	AIR	BONE
LEFT EAR	BLUE X	⊗
RIGHT EAR	RED O	○

REMARKS: _____

6/10/77

Examinee's Signature: _____

Examiner: _____

SGP 0008983



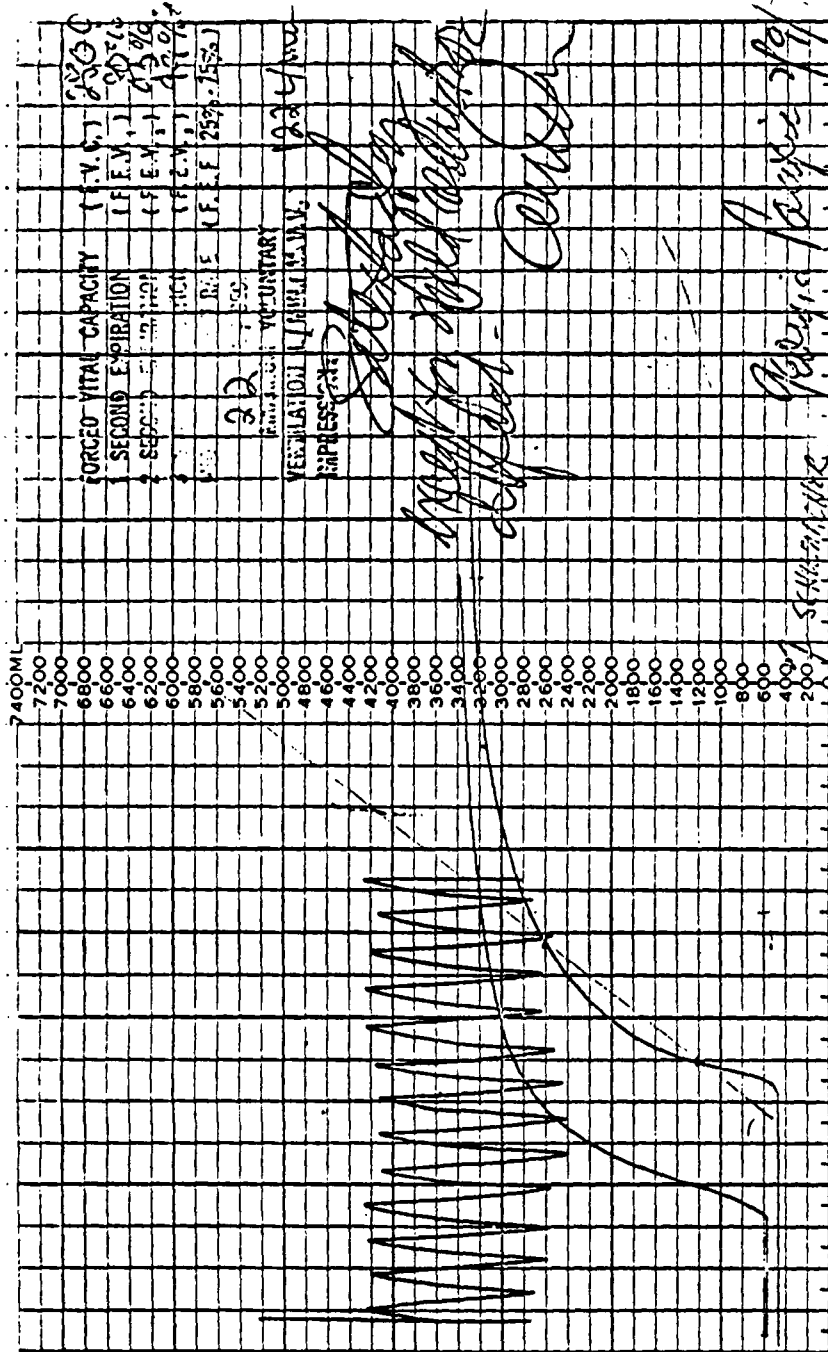

JONES MEDICAL INSTRUMENT CO.

200 WINDSOR DRIVE, GARDEN GROVE, ILL. 60131

COPYRIGHT 1963, 1972

ROBERT A. CAPUTI, M.D.
HAROLD L. GRAFF, M.D.
JOHN N. STRACHAN, M.D.

755 TONAWANDA STREET
BUFFALO, N. Y. 14207
TELEPHONE: 878-1514



PERIODIC HEALTH EXAMINATION REPORT

NAME: _____ DATE: 1/26/77 EMPLOYER: Georgia Pacific
Present duties (What do you do): now in it. systems dept - previously all jobs in plant some details
Every day _____ Hrs./day _____ days/wk. _____ months/yr. for 40 years.
Previous exposure: where — when — and for how long
Silica — sand foundry, mining, quarrying, ceramics
Silicates — talc, asbestos (type): mining, milling, fabrication, application, textiles, other

INQUIRY	YES	NO
1. Cough		☒
2. Chest pain		☒
3. SOB at rest		☒
4. SOB on effort		☒
5. Expectoration		☒
6. Sleep flat h.s.		☒
7. Pillows 0 - 1 - 2 - 3 -		☒
8. Loss wgt./appetite		☒
9. Increasing fatigue		☒
10. Dysphagia		☒
11. Change in bowel habit		☒
12. Blood loss		☒
Cough		☒
Vomit		☒
Bloody stool		☒
Black stool		☒
Urine		☒
Skin		☒

13. Smoking cigar/pipe/cig's no
pks./day for _____ years

PHYSICAL EXAMINATION AGE: 60 HEIGHT: _____ WEIGHT: _____
MUCOUS MEMBRANES (pigment, pallor, neoplasia)

CHEST: CONTOUR
EXPANSION
MOBILITY
DIAPHRAGMS
AUSCULTATION

HEART: Rhythm, rate, tones, murmurs, B.P.

ABDOMEN: Liver/Spleen

EXTREMITIES: Edema, clubbing, atrophies

NEUROLOGICAL PCN DTR

CUTANEOUS Dermatitis Pigmentation Neoplasia ADENOPATHIES

Examinee's Signature

Signature

M.D.

SGP 0008985

F.V.C. = 3500 F.E.V.₁ = 68% F.E.V.₂ = 84% F.E.V.₃ = 92%
FEF 25% - 75% 1.65 liters/sec. M. V. V. 98 liters/minute

IMPRESSION: NORMAL OBSTRUCTIVE RESTRICTIVE

ELECTROCARDIOGRAM

NO DIAGNOSTIC ABNORMALITIES

Anoxia: Q ST-T segment changes
P Pulmonale:
Right Heart Strain:
Abnormalities of rhythm:
Abnormalities of conduction:
Other:

BLOOD COUNT NORMAL ABNORMALITIES

BLOOD CHEMISTRIES

SMA 12/60: See Attached
SERUM ENZYMES:
SERUM ELECTROLYTES: Na⁺ K⁺ Mg⁺⁺
SERUM ALPHA I, ANTI TRYPSIN
SERUM ELECTROPHORESIS: See Attached

BLOOD LEAD: MICROGRAMS %

MISCELLANEOUS:

ACHLORHYDRIA (DIAGNEX):
OCCULT BLOOD:

URINALYSIS:

ALBUMIN SUGAR URINE LEAD MICROGRAMS/LITER URINE SULPHATE RATIO %

CHEST XRAY 525 NORMAL ?? ABNORMAL UICC/CINCINNATI

Moderate prominence of the root areas. Peripheral lung fields are generally not remarkable. Heart shadow normal in size, position and configuration. The bony cage is normal. The lateral projection does seem to indicate some increase in retrocardiac area radiolucency.

OTHER

ENVIRONMENTAL DATA: Sample type duration

ASBESTOS: Number Fibers > 5 Mu./Cucm.
OTHER:
SILICA Mgs./M³

Summary. Examinee does present in the lung function studies evidence of airway obstruction; compared to the studies of 1975, is unchanged. Chest x-ray is unchanged. Examinee denies, incidentally, any subjective complaint. He should be advised as to the presence of some airway obstruction, unchanged over the studies of 1975. His M.D.

SGP 0008986

BUFFALO INDUSTRIAL MEDICAL CENTER
 755 TONAWANDA STREET BUFFALO, N. Y. 14207
 Telephone 875-1514

HEARING EVALUATION SUPPLEMENT

EXAMINEE: _____ S.S. No. 113-12-3632 AGE 60

EMPLOYER Georgia Pacific

JOB ASSIGNMENT: _____

PREPLACEMENT	☐
PERIODIC	☒
BASELINE	☒ Yes ☐ No
PREVIOUS	☐
DATE:	
FOR WHOM:	

Pertinent Occupational History: _____

Pertinent Medical History: _____

Allergies: _____ Vertigo: _____

Head Injury: _____ Running Ears: _____

_____ Painful Ears _____

_____ Ringing in Ears _____

_____ Misc. _____

Military Service: _____ Duration: _____

Duties: _____

APPLICANT'S EVALUATION OF HEARING STATUS

Normal ☐	Constant ☐	Onset ☐
Not Normal ☐	Variable ☐	Progression ☐
Has trouble hearing ☐	Yes ☐ No ☐	In Groups ☐
In Auditoria ☐	In Noisy Places ☐	
At Distance ☐	Close ☐	Telephone ☐
Radio-TV ☐	Women and Children ☐	
Because of Ringing in Ears ☐		

IS PERSONAL PROTECTIVE EQUIPMENT WORN ☒ Yes ☐ No

EXAMINATION

Ears	R	L
Drums		
Canal		

Nose

Throat

Tuning Fork

AUDIOMETRIC EXAMINATION

Date: 1/26/77 Time: _____ Interval since last noise exposure: _____



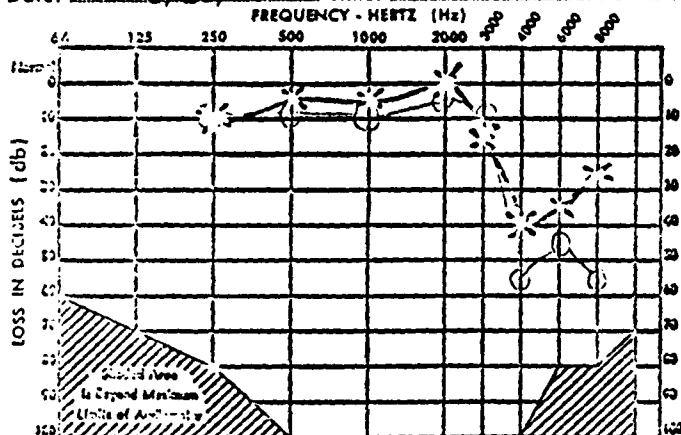

A.A.O.O. SYSTEM		
OSHA PROPOSED SYSTEM		
Right Ear	Hz	Left Ear
10	250	10
10	500	5
10	1000	5
5	2000	0
10	3000	15
55	4000	40
45	6000	35
55	8000	35
8.3	AVERAGE T.S. in db	3.3

AUDIOMETER
 AM. NAT'L STAND
 SPEC. (ANSI-1969)

AIR BONE			
LEFT EAR	BLUE	X	⊗
RIGHT EAR	RED	○	○

REMARKS: OKAY

Examinee's Signature: _____

Examiner: Dr. C. J. Ryan

SGP 0008987

7500

ON ORDERING GRAPHS

SPECIFY 7.5 LITER, TYPE JPI008A



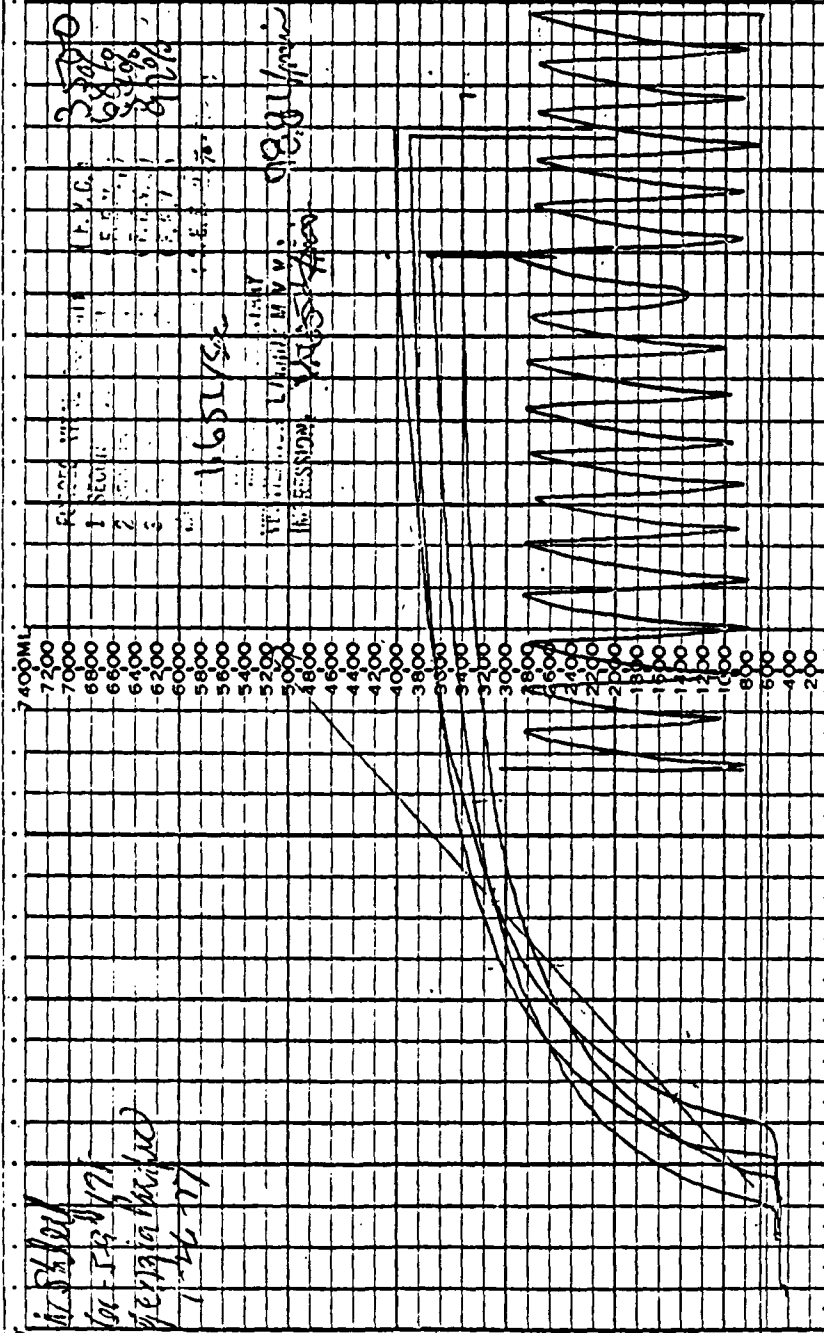

JONES MEDICAL INSTRUMENT CO.

300 WINDSOR DRIVE OAKBROOK, ILL. 60521

SGP 0008988

MARYN L. ANDUR, M.D.
ROBERT A. CAPUTI, M.D.
HAROLD L. GRAFF, M.D.
JOHN N. STRACHAN, M.D.

BUFFALO INDUSTRIAL MEDICAL CENTER
755 TONAWANDA STREET
BUFFALO, N. Y. 14207
TELEPHONE: 875-1514

PERIODIC HEALTH EXAMINATION REPORT

NAME: _____ DATE: 2/10/77 EMPLOYER: ~~GEORGIA PACIFIC~~ Georgia Pacific
Present duties (What do you do): _____

Every day Hrs./day days/wk. months/yr. for years.

Previous exposure: where — when — and for how long

Silica — sand foundry, mining, quarrying, ceramics

Silicates — talc, asbestos (type): mining, milling, fabrication, application, textiles, other

INQUIRY	YES	NO
1. Cough		☒
2. Chest pain		☒
3. SOB at rest		☒
4. SOB on effort		☒
5. Expectoration		☒
6. Sleep flat h.s.		
7. Pillows 0 - 1 - 2 - 3 -	☒	
8. Loss wgt./appetite		☒
9. Increasing fatigue		☒
10. Dysphagia		☒
11. Change in bowel habit		☒
12. Blood loss		☒
Cough		
Vomit		
Bloody stool		
Black stool		
Urine		
Skin		

13. Smoking cigar/pipe/cig's
 # pks./day for years

PHYSICAL EXAMINATION AGE: 60 HEIGHT: 6'1" WEIGHT: 245

MUCOUS MEMBRANES (pigment, pallor, neoplasia)

CHEST: CONTOUR
EXPANSION
MOBILITY
DIAPHRAGMS
AUSCULTATION

HEART: Rhythm, rate, tones, murmurs, B.P.

ABDOMEN: Liver/Spleen

EXTREMITIES: Edema, clubbing, atrophies

NEUROLOGICAL

PCN

DTR

CUTANEOUS

Dermatitis
Pigmentation
Neoplasia

ADENOPATHIES

Examinee's Signature

Signature

M.D.

SGP 0008989

F.V.C. = 4725 F.E.V.₁ = 86% F.E.V.₂ = 97% F.E.V.₃ = 99%
FEF 25% - 75% 4.75 liters/sec. M.V.V. 160. liters/minute

IMPRESSION: NORMAL OBSTRUCTIVE RESTRICTIVE

ELECTROCARDIOGRAM

Anoxia: Q
P Pulmonale:
Right Heart Strain:
Abnormalities of rhythm:
Abnormalities of conduction:
Other:

ST-T segment changes

NO DIAGNOSTIC ABNORMALITIES

BLOOD COUNT NORMAL ABNORMALITIES

BLOOD CHEMISTRIES

SMA 12/60; See Attached
SERUM ENZYMES:
SERUM ELECTROLYTES: Na⁺ K⁺ Mg⁺⁺
SERUM ALPHA I, ANTI TRYPSIN
SERUM ELECTROPHORESIS: See Attached

BLOOD LEAD: MICROGRAMS %

MISCELLANEOUS:

ACHLORHYDRIA (DIAGNEX):
OCCULT BLOOD:

URINALYSIS:

ALBUMIN SUGAR URINE LEAD MICROGRAMS/LITER URINE SULPHATE RATIO %

CHEST XRAY 5345 NORMAL ABNORMAL UICC/CINCINNATI

Moderate fibrosis of both roots. slt. fibrosis of all lobes. Some increased radiability in both uppers, particularly the left. Nairy fibrosis is not specific. There is no evidence of pleural dysplasia. The heart shadow appears broadened in it's transversed diameter. This film compared with previous study #9015 taken 10/30/75 indicates in essence no change.

OTHER

ENVIRONMENTAL DATA: Sample type duration

ASBESTOS: Number Fibers > 5 Mu./Cuem.
OTHER:
SILICA Mgs./M³

Examinee does have evidence of moderate pulmonary fibrosis of a non-specific variety. Not associated with any evidence of pulmonary function defect. Chest X-ray and ventilation studies are unchanged over studies of 1975. Please advise. Attached audiogram is satisfactory.

M.D.

SGP 0008990

BUFFALO INDUSTRIAL MEDICAL CENTER
 755 TONAWANDA STREET BUFFALO, N. Y. 14207
 Telephone 875-1514

HEARING EVALUATION SUPPLEMENT

EXAMINEE: _____ S.S. No.: 095-01-9800 AGE 61
 EMPLOYER Georgia Pacific JOB ASSIGNMENT: _____

PREPLACEMENT	☐
PERIODIC	☐
BASELINE	☒ Yes ☐ No
PREVIOUS	☐
DATE: _____	
FOR WHOM: _____	

IS PERSONAL PROTECTIVE EQUIPMENT WORN ☒ Yes ☐ No
EXAMINATION

Pertinent Occupational History: _____

 Pertinent Medical History: _____

 Allergies: _____ Vertigo: _____
 Head Injury: _____ Running Ears: _____
 _____ Painful Ears: _____
 Ringing in Ears: _____
 Misc.: _____
 Military Service: _____ Duration: _____
 Duties: _____

Ears	R	L
Drums		
Canal		

Nose

Throat

Tuning Fork

APPLICANT'S EVALUATION OF HEARING STATUS

Normal	☐	Constant	☐	Onset	☐
Not Normal	☐	Variable	☐	Progression	☐
Has trouble hearing	Yes ☐ No ☐	In Groups	☐		
In Auditoria	☐	In Noisy Places	☐		
At Distance	☐	Close	☐	Telephone	☐
Radio-TV	☐	Women and Children	☐		
Because of Ringing in Ears ☐					

AUDIOMETRIC EXAMINATION

Date: 2/10/77 Time: _____ Interval since last noise exposure: _____



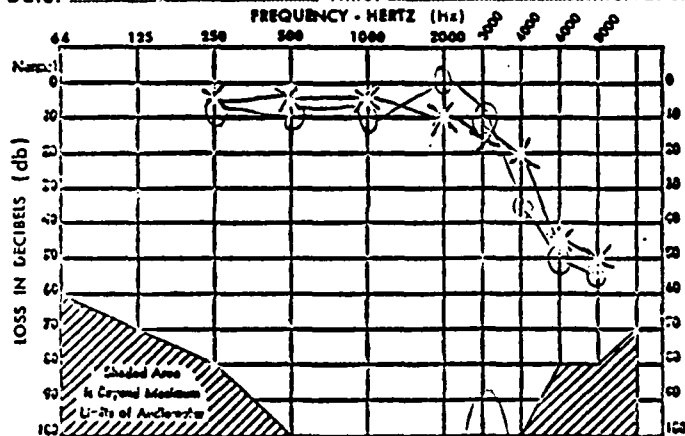

A.A.O.O. SYSTEM		
OSHA PROPOSED SYSTEM		
Right Ear	Hz	Left Ear
10	250	5
10	500	5
10	1000	5
0	2000	10
10	3000	15
35	4000	20
50	6000	45
55	8000	50
1.6	AVERAGE T.S. in db	6.6

AUDIOMETER
 AM. NAT'L STAND
 SPEC. (ANSI-1969)

	AIR	BONE
LEFT EAR	BLUE ☒	X ☒
RIGHT EAR	RED ☐	O ☐

REMARKS: _____

Examinee's Signature: _____

Examiner: _____

SGP 0008991

ROBERT A. CAPUTI, M.D.
HAROLD L. GRAFF, M.D.
JOHN N. STRACHAN, M.D.

755 TONAWANDA STREET
BUFFALO, N. Y. 14207
TELEPHONE: 875-1514
PERIODIC HEALTH EXAMINATION REPORT



NAME: _____ DATE: 1/14/77 EMPLOYER: Georgia Pacific
Present duties (What do you do): _____

Every day Hrs./day days/wk. months/yr. for: years.

Previous exposure: where — when — and for how long
Silica — sand foundry, mining, quarrying, ceramics
Silicates — talc, asbestos (type): mining, milling, fabrication, application, textiles, other

INQUIRY	YES	NO
1. Cough		<u>no</u>
2. Chest pain		<u>no</u>
3. SOB at rest		<u>no</u>
4. SOB on effort		<u>no</u>
5. Expectoration		
6. Sleep flat h.s.		
7. Pillows 0 - 1 - 2 - 3 -		<u>1</u>
8. Loss wgt./appetite		
9. Increasing fatigue		<u>no</u>
10. Dysphagia		
11. Change in bowel habit		<u>no</u>
12. Blood loss		
Cough		<u>no</u>
Vomit		<u>no</u>
Bloody stool		<u>no</u>
Black stool		<u>no</u>
Urine		<u>no</u>
Skin		<u>no</u>

13. Smoking cigar/pipe/cig's
no # pks./day for _____ years

PHYSICAL EXAMINATION AGE: HEIGHT: WEIGHT:

MUCOUS MEMBRANES (pigment, pallor, neoplasia)

CHEST: CONTOUR
EXPANSION
MOBILITY
DIAPHRAGMS
AUSCULTATION

HEART: Rhythm, rate, tones, murmurs, B.P.

ABDOMEN: Liver/Spleen

EXTREMITIES: Edema, clubbing, atrophies

NEUROLOGICAL PCN DTR

CUTANEOUS Dermatitis
Pigmentation
Neoplasia ADENOPATHIES

Examinee's Signature Signature

M.D.

SGP 0008993

F.V.C. = 3100 F.E.V.₁ = 84% F.E.V.₂ = 94% F.E.V.₃ = 100%
FEF 25% - 75% 3.0 liters/sec. M.V.V. 140 liters/minute

IMPRESSION:

NORMAL

OBSTRUCTIVE

RESTRICTIVE

ELECTROCARDIOGRAM

NO DIAGNOSTIC ABNORMALITIES

Anoxia: Q ST-T segment changes
P Pulmonale:
Right Heart Strain:
Abnormalities of rhythm:
Abnormalities of conduction:
Other:

BLOOD COUNT

NORMAL

ABNORMALITIES

BLOOD CHEMISTRIES

SMA 12/60: See Attached
SERUM ENZYMES:
SERUM ELECTROLYTES: Na⁺ K⁺ Mg⁺⁺
SERUM ALPHA I, ANTI TRYPSIN
SERUM ELECTROPHORESIS: See Attached

BLOOD LEAD: MICROGRAMS %

MISCELLANEOUS:

ACHLORHYDRIA (DIAGNEX):
OCCULT BLOOD:

URINALYSIS:

ALBUMIN SUGAR URINE LEAD MICROGRAMS/LITER URINE SULPHATE RATIO %

CHEST XRAY 510 NORMAL ABNORMAL UICC/CINCINNATI

Mild prominence of the right root, a few calcific densities noted in it. Parenchymal lung fields are not remarkable. There is no evidence of pleural dysplasia. Heart shadow normal in size, position and configuration. The bony cage is normal. In essence, no change from previous film #8893, taken 10/21/75.

OTHER

ENVIRONMENTAL DATA: Sample type duration

ASBESTOS: Number Fibers > 5 Mu./Cucm.
OTHER:
SILICA Mgs./M³

MISC. & SUMMARY:

Note absence of subjective complaint. Ventilation studies and chest x-ray studies are satisfactory. Examinee presents a mild hearing loss for his right ear, which is probably mixed, in that it is not all due to noise. Please advise examinee.

M.D.

SGP 0008994

HEARING EVALUATION SUPPLEMENT

PREPLACEMENT	☐
PERIODIC	☐
BASELINE	☒ Yes ☐ No
PREVIOUS	☐
DATE: _____	
FOR WHOM: _____	

EXAMINEE: _____ S.S. No.: _____ AGE: _____

EMPLOYER Georgia Pacific

JOB ASSIGNMENT: _____

IS PERSONAL PROTECTIVE EQUIPMENT WORN ☒ Yes ☐ No

Pertinent Occupational History: _____

Pertinent Medical History: _____

Allergies: _____ Vertigo: _____

Head Injury: _____ Running Ears: _____

Painful Ears: _____

Ringing in Ears: _____

Misc.: _____

Military Service: _____ Duration: _____

Duties: _____

EXAMINATION

Ears	R	L
Drums		
Cancel		

Nose

Throat

Tuning Fork

APPLICANT'S EVALUATION OF HEARING STATUS

Normal ☐ Constant ☐ Onset ☐

Not Normal ☐ Variable ☐ Progression ☐

Has trouble hearing ☐ Yes ☐ No ☐ In Groups ☐

In Auditoria ☐ In Noisy Places ☐

At Distance ☐ Close ☐ Telephone ☐

Radio-TV ☐ Women and Children ☐

Because of Ringing in Ears ☐

AUDIOMETRIC EXAMINATION

Date: 1/14/77 Time: _____ Interval since last noise exposure: _____



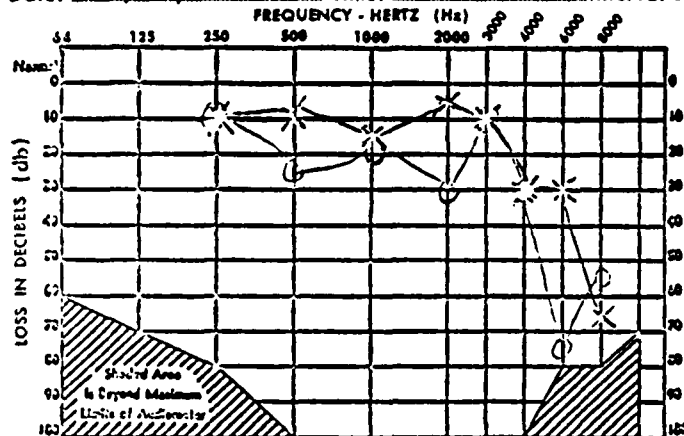

A.A.O.O. SYSTEM		
OSHA PROPOSED SYSTEM		
Right Ear	Hz	Left Ear
10	250	10
25	500	15
20	1000	15
30	2000	15
40	3000	15
30	4000	30
45	6000	30
55	8000	15
25	AVERAGE T.S. in db	10

AUDIOMETER
 AM. NAT'L STAND
 SPEC. (ANSI-1969)

AIR BONE			
LEFT EAR	BLUE	X	⊗
RIGHT EAR	RED	○	⊙

Examinee's Signature: _____

Examiner: _____

REMARKS: _____



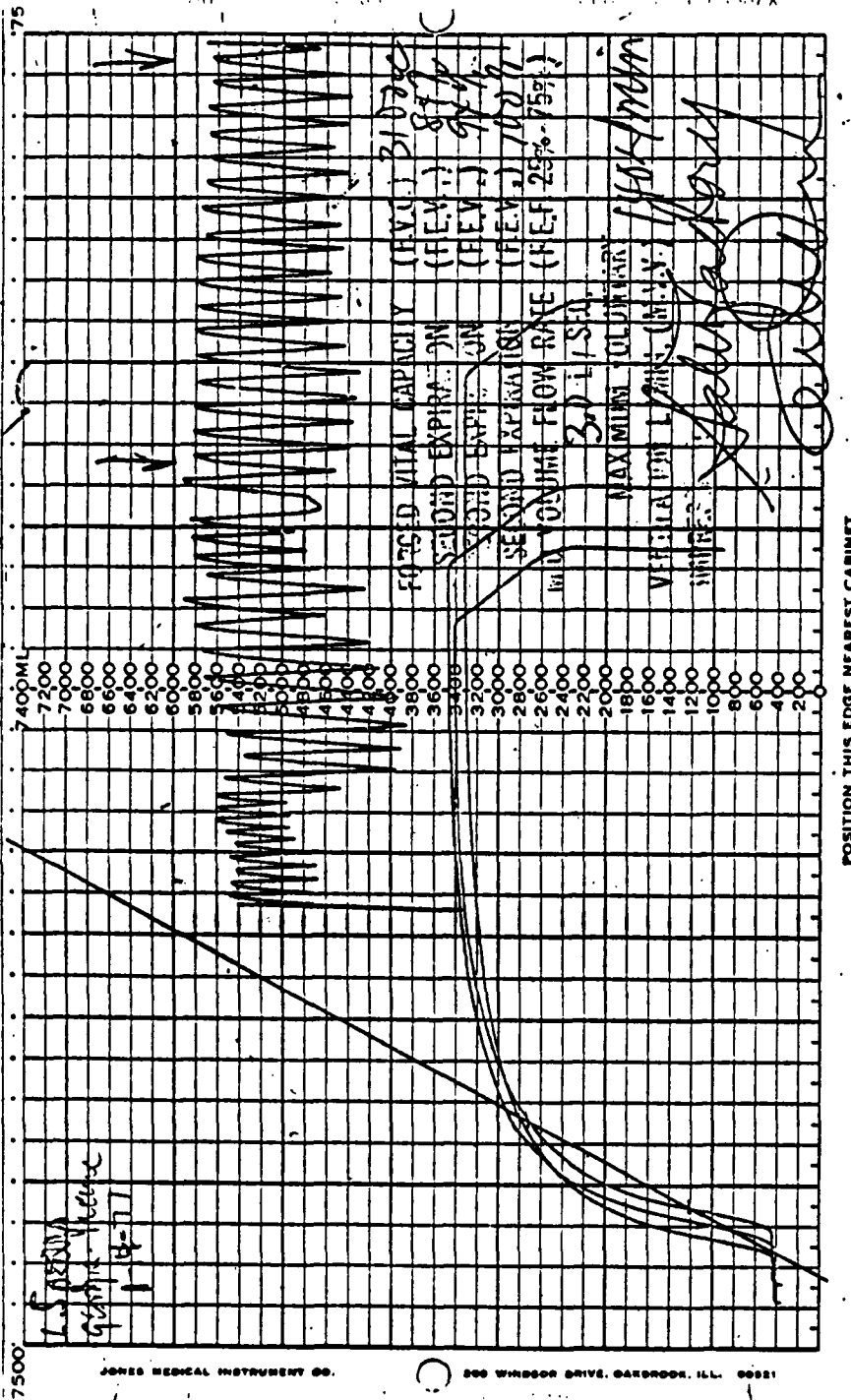

ROBERT A. CAPUTI, M.D.
HAROLD GRAFF, M.D.
JOHN N. STRACHAN, M.D.

BUFFALO INDUSTRIAL MEDICAL CENTER
755 TONAWANDA STREET
BUFFALO, N. Y. 14207
TELEPHONE: 875-1514

PERIODIC HEALTH EXAMINATION REPORT

NAME: _____ DATE: 1/26/77 EMPLOYER: Georgia Pacific

Present duties (What do you do) _____

Every day Hrs./day days/wk. months/yr. for: years.

Previous exposure: where — when — and for how long

Silica — sand foundry, mining, quarrying, ceramics

Silicates — talc, asbestos (type): mining, milling, fabrication, application, textiles, other

INQUIRY	YES	NO
1. Cough	☒	☐
2. Chest pain	☐	☒
3. SOB at rest	☐	☒
4. SOB on effort	☐	☒
5. Expectoration	☐	☒
6. Sleep flat h.s.	☐	☒
7. Pillows 0 - 1 - 2 - 3 -	☒	☐
8. Loss wgt./appetite	☐	☒
9. Increasing fatigue	☐	☒
10. Dysphagia	☐	☒
11. Change in bowel habit	☐	☒
12. Blood loss	☐	☒
Cough	☐	☒
Vomit	☐	☒
Bloody stool	☐	☒
Black stool	☐	☒
Urine	☐	☒
Skin	☐	☒

D N
R 20/20 20/20
L 20/20 20/20

13. Smoking cigar/pipe/cigs
 2 # pks./day for 22 years

PHYSICAL EXAMINATION AGE: 38 HEIGHT: _____ WEIGHT: _____

MUCOUS MEMBRANES (pigment, pallor, neoplasia) _____

CHEST: CONTOUR
EXPANSION
MOBILITY
DIAPHRAGMS
AUSCULTATION

HEART: Rhythm, rate, tones, murmurs, B.P.

ABDOMEN: Liver/Spleen

EXTREMITIES: Edema, clubbing, atrophies

NEUROLOGICAL PCN DTR

CUTANEOUS Dermatitis Pigmentation Neoplasia ADENOPATHIES

Examinee's Signature

Signature

M.D.

SGP 0008997

F.V.C. = 4500 F.E.V.₁ = 7270 F.E.V.₂ = 92% F.E.V.₃ = 98%
FEF 25% - 75% 2.9 liters/sec. M.V.V. 1.07 liters/minute

IMPRESSION: NORMAL mild OBSTRUCTIVE RESTRICTIVE

ELECTROCARDIOGRAM

NO DIAGNOSTIC ABNORMALITIES

Anoxia: Q ST-T segment changes
P Pulmonale:
Right Heart Strain:
Abnormalities of rhythm:
Abnormalities of conduction:
Other:

BLOOD COUNT NORMAL ABNORMALITIES

BLOOD CHEMISTRIES

SMA 12/60: See Attached
SERUM ENZYMES:
SERUM ELECTROLYTES: Na⁺ K⁺ Mg⁺⁺
SERUM ALPHA I, ANTI TRYPSIN
SERUM ELECTROPHORESIS: See Attached

BLOOD LEAD: MICROGRAMS %

MISCELLANEOUS:

ACHLORHYDRIA (DIAGNEX):
OCCULT BLOOD:

URINALYSIS:

ALBUMIN SUGAR URINE LEAD MICROGRAMS/LITER URINE SULPHATE RATIO %

CHEST XRAY 7-5-72 NORMAL ABNORMAL UICC/CINCINNATI

Moderate prominence of both root areas, some general increase in broncho-vascular markings over all lobes. Heart shadow and bony cage are normal, essentially unchanged from previous studies.

OTHER

ENVIRONMENTAL DATA: Sample type duration

ASBESTOS: Number Fibers > 5 Mu./Cucm.
OTHER:
SILICA Mgs./M³

Examinee has no subjective complaints. Ventilation study demonstrates mild obstructive change. Chest x-ray is not remarkable. Advise examinee that status remains unchanged. Such evidence of mild airway obstruction which he has, apparently does not produce complaint. Audiogram indicates mild hearing loss in the right ear.

M.D.

SGP 0008998

HEARING EVALUATION SUPPLEMENT

38

EXAMINEE: _____ S.S. No.: 099-28-9757 AGE 38

EMPLOYER Georgia Pacific

JOB ASSIGNMENT: _____

PREPLACEMENT	☐
PERIODIC	☒
BASELINE	☒ Yes ☐ No
PREVIOUS	☐
DATE: _____	
FOR WHOM: _____	

IS PERSONAL PROTECTIVE EQUIPMENT WORN ☒ Yes ☐ No

Pertinent Occupational History: _____

Pertinent Medical History: _____

Allergies: _____ Vertigo: _____

Head Injury: _____ Running Ears: _____

Painful Ears: _____

Ringing in Ears: _____

Misc.: _____

Military Service: _____ Duration: _____

Duties: _____

APPLICANT'S EVALUATION OF HEARING STATUS

Normal	☐	Constant	☐	Onset	☐
Not Normal	☐	Variable	☐	Progression	☐
Has trouble hearing	Yes ☐ No ☐	In Groups	☐		
In Auditoria	☐	In Noisy Places	☐		
At Distance	☐	Close	☐	Telephone	☐
Radio-TV	☐	Women and Children	☐		
		Because of Ringing in Ears	☐		

EXAMINATION

Ears	R	L
Drums		
Canal		

Noise

Throat

Tuning Fork

AUDIOMETRIC EXAMINATION

Date: 1/26/77 Time: _____ Interval since last noise exposure: _____



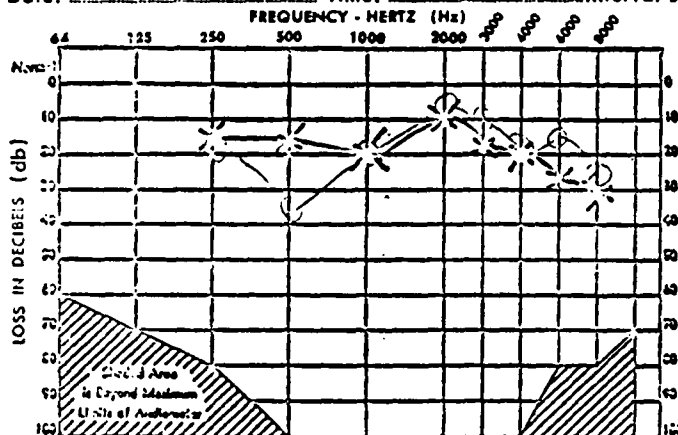

A.A.O.O. SYSTEM		
OSHA PROPOSED SYSTEM		
Right Ear	Hz	Left Ear
20	250	15
35	500	15
20	1000	20
5	2000	10
10	3000	15
20	4000	20
15	6000	25
25	8000	30
20	AVERAGE T.S. in db	15

AUDIOMETER
 AM. NAT'L STAND
 SPEC. (ANSI-1969)

	AIR	BONE
LEFT EAR	BLUE ☒	☒
RIGHT EAR	RED ☐	☐

REMARKS: _____

Carrying loss in R ear

Examinee's Signature: _____

Examiner: _____

SPECIFY 7.5 LITER, TYPE JP1006A



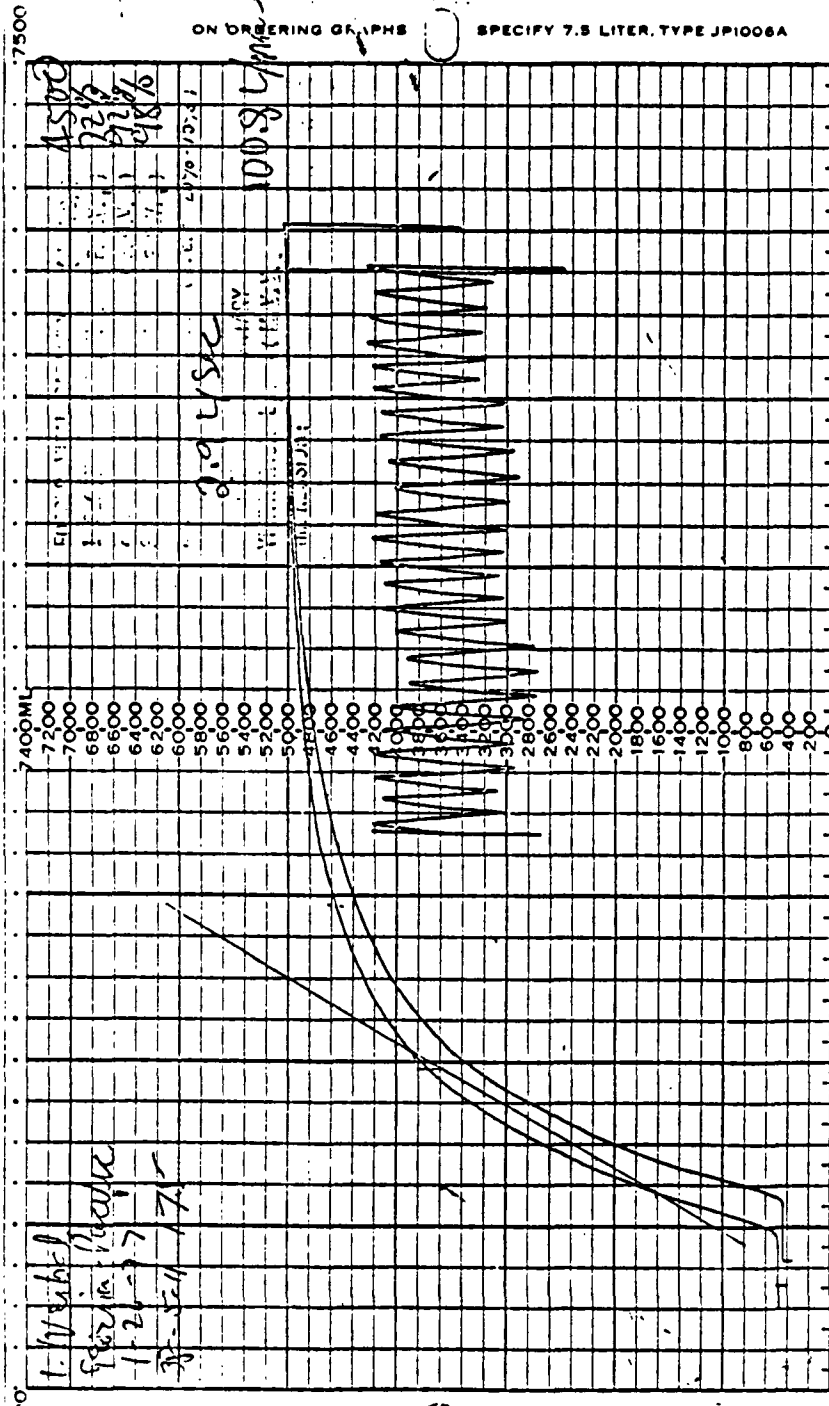

POSITION THIS EDGE NEAREST CABINET,

SGP 0009000

January to May, 1977
Memos & Correspondence

SGP 0008935

1977

AKRON, NY

ASBESTOS TESTS