

Electrocardiogram—Cardiac rate 72. P-R interval 0.16 second. Voltage 4 mm.

Diagnosis—Asbestosis, slight.

Case Number 447—White male; aged 47 years.

Chief Complaints—(1) Cough; (2) Shortness of breath.

Past Medical History—Usual childhood diseases. Gonorrhea, 1922.

Occupational History—Farmer until 29 years of age. Laborer steel works, 2 years. Laborer grain mill, 1 year. Preparation room asbestos mill, 15 years.

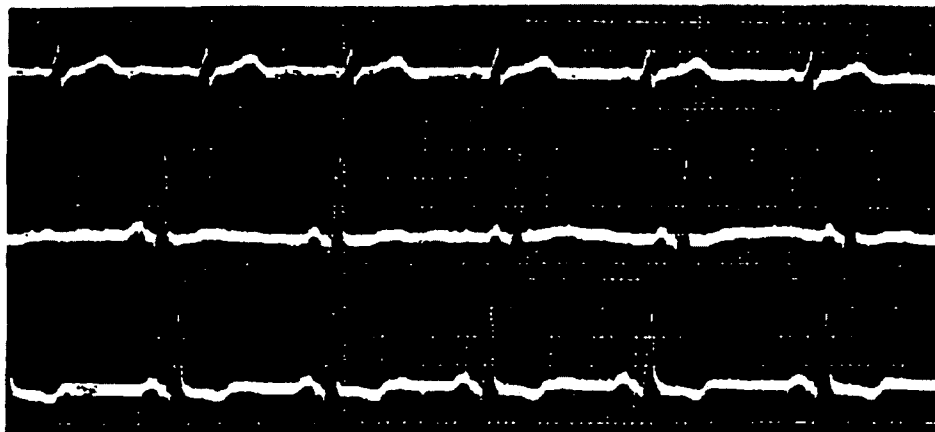

FIGURE 6. ELECTROCARDIOGRAPHIC TRACING OF CASE NUMBER A8730



FIGURE 7. ELECTROCARDIOGRAPHIC TRACING OF CASE NUMBER 447

Physical Examination—General appearance fair. Skin clear. Height 59 inches. Weight 120 pounds (greatest weight 125 pounds). No clubbing of fingers. No asbestos warts. Nail beds not cyanotic. Chest, normal shape; percussion normal; respiratory murmur within normal limits; vocal resonance unaltered; sibilant and sonorous rales. Heart, no apparent enlargement; no murmurs. Pulse rate before, immediately after, and two minutes after